# **Original Article**

# **Butterfly Tumor of the Corpus Callosum: Clinical Characteristics, Diagnosis, and Survival Analysis**

Thara Tunthanathip, Sanguansin Ratanalert, Sakchai Sae-heng, Thakul Oearsakul

Department of Surgery, Division of Neurosurgery, Faculty of Medicine, Prince of Songkla University, Hat Yai, Songkhla 90110, Thailand

Background: The pathologies implicate the bilateral corpus callosum that builds the butterfly pattern on axial view. These tumors have seldom been investigated for both clinical manifestations and outcome. Objective: The objective of this study was to describe the clinical characteristics and outcomes of the butterfly tumor and to identify the predictive factors associated with survival outcome. Methods: A retrospective study of 50 butterfly tumor was conducted between 2003 and 2016. The clinical characteristics, imaging, and outcome were assessed for the purpose of descriptive analysis. Using the Kaplan-Meier method, the median overall survival of the butterfly tumor was determined. Furthermore, the Cox proportional hazard regression was the estimated hazard ratio for death. **Results:** Diffuse large B-cell lymphoma was common of butterfly lesions. The mortality rate was 78% and overall median survival time was 16.03 months (95% confidence interval: 14.0–19.8). Using Cox proportional hazards regression, the independent prognostic factors were Karnofsky Performance Status score  $\leq 70$ , splenium involvement, and butterfly glioblastoma. Conclusions: The butterfly tumor is a poor prognostic disease compared with each histology subgroup. Further molecular investigation is preferable to explore genetic variations associated with these tumors.

**Keywords:** Butterfly glioma, corpus callosum glioblastoma, glioblastoma, primary central nervous system lymphoma

## INTRODUCTION

he corpus callosum is the interhemispheric commissure. The fibers from the inferior frontal and anterior inferior parietal lobe cross in the genu. The fibers from the parietal lobe cross at the splenium. Therefore, the remaining fibers cross at the body of the corpus callosum.<sup>[1]</sup> The pathologies of the corpus callosum are various, including congenital malformation, demyelination, infectious diseases, traumatic lesions, and neoplasms. The pathological lesions primarily involve the corpus callosum; thus, these create bilateral hemispheric patterns results in a butterfly pattern.<sup>[2]</sup> Glioblastoma and primary central nervous system lymphoma (PCNL) have been mentioned as common histopathologies of the butterfly tumor.<sup>[3,4]</sup> Furthermore, extramedullary myeloid sarcoma (granulocytic sacroma),<sup>[5]</sup> toxoplasmosis,<sup>[6]</sup> and neuronal ceroidlipofuscinosis (Kufs disease) have been recently reported.<sup>[7]</sup>

Access this article online				
Quick Response Code:	Website: www.ruralneuropractice.com			
	<b>DOI:</b> 10.4103/jnrp.jnrp_176_17			

From the literature, few studies mention this specific lesion. In Dziurzynski *et al.*'s study of butterfly glioblastomas, the prevalence was 2.9% of all cases and the median overall survival was 6 months.<sup>[3]</sup> In Dalia *et al.*'s study of PCNL, the median overall survival was 35 months while higher Eastern Cooperative Oncology Group performance status (score 2–4) was correlated with a worse prognosis.<sup>[8]</sup> In tumor conditions, the treatment of butterfly neoplasms is really challenging because surgical management is limited to extensive resection. At present, no defined optimal treatment or

Address for correspondence: Dr. Thara Tunthanathip, Department of Surgery, Division of Neurosurgery, Faculty of Medicine, Prince of Songkla University, Hat Yai, Songkhla 90110, Thailand. E-mail: tsus4@hotmail.com

This is an open access article distributed under the terms of the Creative Commons Attribution-NonCommercial-ShareAlike 3.0 License, which allows others to remix, tweak, and build upon the work non-commercially, as long as the author is credited and the new creations are licensed under the identical terms.

For reprints contact: reprints@medknow.com

**How to cite this article:** Tunthanathip T, Ratanalert S, Sae-heng S, Oearsakul T. Butterfly tumor of the corpus callosum: Clinical characteristics, diagnosis, and survival analysis. J Neurosci Rural Pract 2017;8:S57-65.

practical management includes biopsy followed by radiation and chemotherapy. Due to data limitations, we described the clinical characteristics, histological diagnosis, outcome, and survival of the bihemispheric lesion as our primary goal. Our secondary goal was the exploration of factors associated with survival time.

## **Methods**

**S58** 

The study was performed with the permission of the Ethics Committee of the Faculty of Medicine, Songklanagarind Hospital, Prince of Songkla University.

We searched patients treated in Songklanakarind Hospital based on the hospital information system (HIS). The inclusion criteria were comprised patients who underwent surgery between 2003 and 2016, neuroimaging that showed butterfly tumor at the corpus callosum, and histological diagnosis being available. The subdivision of the corpus callosum was assessed on the sagittal plane adapted from Highley *et al.*<sup>[9]</sup> [Figure 1a]. The butterfly lesion was defined as an intracranial lesion involving bilateral corpus callosum [Figure 1b-e]. Fifty-one patients matched our criteria; however, 1 patient was excluded because their medical records were inaccessible. Finally, the total population in the present study was 50 patients.

The Karnofsky Performance Status (KPS) score is an assessment tool for functional impairment. Scores run from 100 to 0. In most serious illnesses, the lower the KPS score, the worse the likelihood of survival. KPS scores were dichotomized into two groups, according to ability to carry on normal activities (KPS score >70).<sup>[10]</sup> Therapeutic factors, including surgical resection, type

of surgery, and adjuvant therapy, were determined. In the present study, enrollment date means the first surgical date. Therefore, the living status of patients was evaluated using medical records from when the patients died at the hospital and phone interviews or local municipality records if patient deaths were not recorded in the HIS.

Neuroimages were retrospectively assessed for the lesion configurations, such as tumor location, degree of edema, necrosis, and hypervascularization. The hypervascularization of tumor was defined as the visualizing vascular structures inside or around a tumor (flow void sign) in neuroimaging.<sup>[11]</sup> Meanwhile, the degree of mass effect, tumor necrosis, and enhancement were determined according to Lacroix *et al.*<sup>[12]</sup>

#### **Statistical analysis**

Patient characteristics, imaging factors, and therapeutic factors were analyzed using descriptive analysis presented as proportions, mean  $\pm$  standard deviation (SD). For survival analysis, the median overall survival time was determined. Therefore, each factor was evaluated using log-rank tests and Kaplan–Meier's survival curve was constructed. The Cox proportional hazard regression model was used to analyze predictors of survival. A P < 0.05 was considered statistically significant. Statistical analyses were performed with SPSS version 17.0 (IBM Corp., Armonk, NY, USA).

### RESULTS

#### **Clinical characteristics**

The clinical manifestations of the population are shown in Table 1. The butterfly tumors were predominately



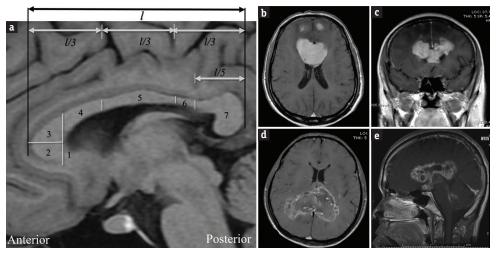

**Figure 1:** (a) The length of corpus callosum (*l*) is divided on the sagittal plane including (1) rostrum, (2) inferior genu, (3) superior genu, (4) posterior genu, (5) body, (6) isthmus, and (7) splenium in T1-weighted magnetic resonance imaging that adapted from Highley *et al.* (b and c) The contrast-enhanced T1-weighted magnetic resonance imaging showing vivid enhancement of genu lymphoma with bifrontal extension. (d) The axial contrast-enhanced T1-weighted magnetic resonance imaging showing low enhancement of splenium glioblastoma. (e) The sagittal contrast-enhanced T1-weighted magnetic resonance imaging showing enhancement of whole corpus callosum germinoma with subependymal dissemination

Table 1: Baseline clinical characteristics
--

Age (year)       16 (32.0)         >40       34 (68.0)         Mean of age (year)±SD       48.94±163         Sex       Male       31 (62.0)         Female       19 (38.0)         Onset (months)       20 (40.0)         1       12 (24.0)         2       5 (10.0)         3       7 (14.0)         >4       6 (12.0)         Signs and symptoms       Hemiparesis         Hemiparesis       20 (40.0)         Seizure       9 (18.0)         Aphasia       2 (4.0)         Alteration of consciousness       14 (28.0)         Progressive headache       20 (40.0)         Behavior change       7 (14.0)         Cranial nerve palsy       7 (14.0)         Diziness or vertigo       1 (2.0)         Karnofsky performance status score       ≤70         ≤70       10 (20.0)         >70       27 (54.0)         Imaging       Mean of preoperative tumor size (cm)±SD       5.12±1.39         Number of tumor       Single       26 (52.0)         2       8 (16.0)       3       3 (6.0)         24       7 (14.0)       Inferior genu       24 (48.0)         Superior		n (%)
$\begin{array}{cccc} \leq 40 & 16 (32.0) \\ > 40 & 34 (68.0) \\ Mean of age (year) \pm SD & 48.94 \pm 16.3 \\ Sex & & & & \\ Male & 31 (62.0) \\ Female & 19 (38.0) \\ Onset (months) & < 1 & 20 (40.0) \\ 1 & 12 (24.0) \\ 2 & 5 (10.0) \\ 3 & 7 (14.0) \\ >4 & 6 (12.0) \\ Signs and symptoms & & \\ Hemiparesis & 20 (40.0) \\ Seizure & 9 (18.0) \\ Aphasia & 2 (4.0) \\ Alteration of consciousness & 14 (28.0) \\ Progressive headache & 20 (40.0) \\ Behavior change & 7 (14.0) \\ Oranial nerve palsy & 7 (14.0) \\ Dizziness or vertigo & 1 (2.0) \\ Karnofsky performance status score & \\ \leq 70 & 10 (20.0) \\ >70 & 27 (54.0) \\ Imaging & & \\ Mean of prooperative tumor size (cm) \pm SD & 5.12 \pm 1.39 \\ Number of tumor & \\ Single & 26 (52.0) \\ 2 & 8 (16.0) \\ 3 & 3 (60.0) \\ Orapus callosum involvement & \\ Rostrum & 20 (40.0) \\ Initial multifocal appearance & 18 (36.0) \\ Corpus callosum involvement & \\ Rostrum & 20 (40.0) \\ Inferior genu & 23 (46.0) \\ Superior genu & 23 (46.0) \\ Superior body & 15 (30.0) \\ Middle body & 13 (26.0) \\ Posterior body & 15 (30.0) \\ Middle body & 13 (26.0) \\ Posterior body & 15 (30.0) \\ Middle body & 13 (26.0) \\ Posterior body & 15 (30.0) \\ Middle body & 13 (26.0) \\ Right predominate & 11 (22.0) \\ Left predominate & 11 (22.0$	Factor	
>40 $34 (68.0)$ Mean of age (year)±SD $48.94\pm16.3$ Sex       31 (62.0)         Female       19 (38.0)         Onset (months)       2         <1	Age (year)	
Mean of age (year)±SD $48.94\pm16.3$ Sex       31 (62.0)         Female       19 (38.0)         Onset (months)       2         <1	<u>≤</u> 40	16 (32.0)
Sex       Male       31 (62.0)         Female       19 (38.0)         Onset (months)       20 (40.0)         1       12 (24.0)         2       5 (10.0)         3       7 (14.0)         >4       6 (12.0)         Signs and symptoms       Hemiparesis         Hemiparesis       20 (40.0)         Seizure       9 (18.0)         Aphasia       2 (4.0)         Alteration of consciousness       14 (28.0)         Progressive headache       20 (40.0)         Behavior change       7 (14.0)         Cranial nerve palsy       7 (14.0)         Dizziness or vertigo       1 (2.0)         Karnofsky performance status score $\leq 70$ $\leq 70$ 10 (20.0)         >70       10 (20.0)         >70       10 (20.0)         2       8 (16.0)         Mumber of tumor       Single       26 (52.0)         2       8 (16.0)       3         Single       26 (52.0)       3         3       3 (6.0)       24         Initial multifocal appearance       18 (36.0)         Corpus callosum involvement       Rostrum       20 (40.0)	>40	34 (68.0)
Male31 (62.0)Female19 (38.0)Onset (months) $<$	Mean of age (year)±SD	48.94±16.3
Female19 (38.0)Onset (months) $<1$ 20 (40.0)112 (24.0)25 (10.0)37 (14.0)>46 (12.0)Signs and symptoms $Hemiparesis20 (40.0)Seizure9 (18.0)Aphasia2 (4.0)Alteration of consciousness14 (28.0)Progressive headache20 (40.0)Behavior change7 (14.0)Cranial nerve palsy7 (14.0)Dizziness or vertigo1 (2.0)Karnofsky performance status score\leq 70\leq 7010 (20.0)>7027 (54.0)Imaging=Mean of preoperative tumor size (cm)±SD5.12\pm1.39Number of tumor=Single26 (52.0)28 (16.0)33 (6.0)\geq 47 (14.0)Initial multifocal appearance18 (36.0)Corpus callosum involvement=Rostrum20 (40.0)Inferior genu24 (48.0)Superior genu23 (46.0)Posterior body13 (26.0)Posterior body13 (26.0)Posterior body21 (42.0)Isthmus19 (38.0)Splenium20 (40.0)Symmetrical28 (56.0)Right predominate11 (22.0)Left predominate11 (22.0)Midline shift (mm)<5$	Sex	
Onset (months) $20 (40.0)$ 1 $20 (40.0)$ 1 $2 (24.0)$ 2 $5 (10.0)$ 3 $7 (14.0)$ >4 $6 (12.0)$ Signs and symptoms $9 (18.0)$ Hemiparesis $20 (40.0)$ Seizure $9 (18.0)$ Aphasia $2 (4.0)$ Alteration of consciousness $14 (28.0)$ Progressive headache $20 (40.0)$ Behavior change $7 (14.0)$ Cranial nerve palsy $7 (14.0)$ Dizziness or vertigo $1 (2.0)$ Karnofsky performance status score $\leq 70$ $\leq 70$ $27 (54.0)$ ImagingMean of preoperative tumor size (cm) $\pm$ SDNumber of tumor $single$ Single $26 (52.0)$ 2 $8 (16.0)$ 3 $3 (6.0)$ $\geq 4$ $7 (14.0)$ Initial multifocal appearance $18 (36.0)$ Corpus callosum involvement $20 (40.0)$ Inferior genu $24 (48.0)$ Superior genu $23 (46.0)$ Posterior body $13 (26.0)$ Posterior body $13 (26.0)$ Posterior body $12 (42.0)$ Ishmus $19 (38.0)$ Splenium $20 (40.0)$ Symmetrical $28 (56.0)$ Right predominate $11 (22.0)$ Midlie body $13 (26.0)$ Obserior genu $21 (42.0)$ Ishmus $19 (38.0)$ Splenium $20 (40.0)$ Symmetrical $28 (56.0)$ Right predominate $11 (22.0)$ Left predominate $11 (22$	Male	31 (62.0)
$<1$ 20 (40.0)         1       12 (24.0)         2       5 (10.0)         3       7 (14.0)         >4       6 (12.0)         Signs and symptoms       Hemiparesis         Hemiparesis       20 (40.0)         Seizure       9 (18.0)         Aphasia       2 (4.0)         Alteration of consciousness       14 (28.0)         Progressive headache       20 (40.0)         Behavior change       7 (14.0)         Cranial nerve palsy       7 (14.0)         Dizziness or vertigo       1 (2.0)         Karnofsky performance status score $\leq 70$ $\leq 70$ 27 (54.0)         Imaging       Mean of preoperative tumor size (cm) $\pm$ SD $5.12 \pm 1.39$ Number of tumor $single$ 26 (52.0)         2       8 (16.0) $3$ 3       3 (6.0) $\geq 4$ Number of tumor $single$ $26 (52.0)$ 2       8 (16.0) $3$ 3       3 (6.0) $\geq 4$ Corpus callosum involvement $R$ $Rostrum$ Rostrum       20 (40.0)       Inferior genu       24 (48.0) <t< td=""><td>Female</td><td>19 (38.0)</td></t<>	Female	19 (38.0)
112 (24.0)25 (10.0)37 (14.0)>46 (12.0)Signs and symptoms6 (12.0)Hemiparesis20 (40.0)Seizure9 (18.0)Aphasia2 (4.0)Alteration of consciousness14 (28.0)Progressive headache20 (40.0)Behavior change7 (14.0)Cranial nerve palsy7 (14.0)Dizziness or vertigo1 (2.0)Karnofsky performance status score $\leq 70$ $\leq 70$ 10 (20.0)>7027 (54.0)Imaging10 (20.0)Mean of preoperative tumor size (cm)±SD5.12±1.39Number of tumor3 (6.0) $\geq 4$ 7 (14.0)Initial multifocal appearance18 (36.0)Corpus callosum involvement8 (16.0)Rostrum20 (40.0)Inferior genu24 (48.0)Superior genu23 (46.0)Posterior genu18 (36.0)Anterior body13 (26.0)Posterior body13 (26.0)Posterior body21 (42.0)Isthmus19 (38.0)Splenium20 (40.0)Symmetrical28 (56.0)Right predominate11 (22.0)Left predominate11 (22.0)Midline shift (mm)<5	Onset (months)	
$\begin{array}{ccccc} 2 & 5 (10.0) \\ 3 & 7 (14.0) \\ >4 & 6 (12.0) \\ \\ Signs and symptoms \\ Hemiparesis & 20 (40.0) \\ Seizure & 9 (18.0) \\ Aphasia & 2 (4.0) \\ \\ Alteration of consciousness & 14 (28.0) \\ Progressive headache & 20 (40.0) \\ \\ Behavior change & 7 (14.0) \\ \\ Cranial nerve palsy & 7 (14.0) \\ \\ Dizziness or vertigo & 1 (2.0) \\ \\ Karnofsky performance status score & \\ \leq 70 & 10 (20.0) \\ >70 & 27 (54.0) \\ \\ Imaging & \\ \\ Mean of preoperative tumor size (cm)\pm SD & 5.12\pm 1.39 \\ \\ Number of tumor \\ \\ Single & 26 (52.0) \\ 2 & 8 (16.0) \\ 3 & 3 (6.0) \\ \geq 4 & 7 (14.0) \\ \\ Initial multifocal appearance & 18 (36.0) \\ \\ Corpus callosum involvement \\ \\ Rostrum & 20 (40.0) \\ \\ Inferior genu & 24 (48.0) \\ \\ Superior genu & 24 (48.0) \\ \\ Superior genu & 23 (46.0) \\ \\ Posterior body & 15 (30.0) \\ \\ Middle body & 13 (26.0) \\ \\ Posterior body & 15 (30.0) \\ \\ Middle body & 13 (26.0) \\ \\ Posterior body & 15 (30.0) \\ \\ \\ Middle body & 13 (26.0) \\ \\ Posterior body & 11 (22.0) \\ \\ \\ Ishmus & 19 (38.0) \\ \\ \\ Splenium & 20 (40.0) \\ \\ \\ \\ \\ \\ \\ \\ \\ \\ \\ \\ \\ \\ \\ \\ \\ \\ \\$	<1	20 (40.0)
$\begin{array}{ccccc} 3 & 7 (14.0) \\ >4 & 6 (12.0) \\ \\ \\ \\ \\ \\ \\ \\ \\ \\ \\ \\ \\ \\ \\ \\ \\ \\ \\$	1	12 (24.0)
>4 $6(12.0)$ Signs and symptoms $20 (40.0)$ Seizure $9 (18.0)$ Aphasia $2 (4.0)$ Alteration of consciousness $14 (28.0)$ Progressive headache $20 (40.0)$ Behavior change $7 (14.0)$ Cranial nerve palsy $7 (14.0)$ Dizziness or vertigo $1 (2.0)$ Karnofsky performance status score $\leq 70$ $\leq 70$ $10 (20.0)$ >70 $27 (54.0)$ ImagingMean of preoperative tumor size (cm) $\pm$ SDNumber of tumor $5 .12 \pm 1.39$ Number of tumor $3 (6.0)$ $\geq 4$ $7 (14.0)$ Initial multifocal appearance $18 (36.0)$ Corpus callosun involvement $20 (40.0)$ Inferior genu $24 (48.0)$ Superior genu $23 (46.0)$ Posterior genu $23 (46.0)$ Posterior body $15 (30.0)$ Middle body $13 (26.0)$ Posterior body $21 (42.0)$ Isthmus $19 (38.0)$ Splenium $20 (40.0)$ Kight predominate $11 (22.0)$ Left predominate $11 (22.0)$ Midline shift (mm) $< 5 $ $< 5 $ $38 (76.0)$ $\geq 5 $ $12 (24.0)$ Degree of cerebral edema $2 (4.0)$	2	5 (10.0)
Signs and symptoms $20 (40.0)$ Seizure $9 (18.0)$ Aphasia $2 (4.0)$ Alteration of consciousness $14 (28.0)$ Progressive headache $20 (40.0)$ Behavior change $7 (14.0)$ Cranial nerve palsy $7 (14.0)$ Dizziness or vertigo $1 (2.0)$ Karnofsky performance status score $\leq 70$ $\leq 70$ $10 (20.0)$ >70 $27 (54.0)$ ImagingMean of preoperative tumor size (cm) $\pm$ SDNumber of tumor $5.12\pm1.39$ Number of tumor $8 (16.0)$ $3$ $3 (6.0)$ $\geq 4$ $7 (14.0)$ Initial multifocal appearance $18 (36.0)$ Corpus callosum involvement $20 (40.0)$ Inferior genu $23 (46.0)$ Posterior genu $23 (46.0)$ Posterior genu $23 (46.0)$ Posterior body $13 (26.0)$ Posterior body $13 (26.0)$ Posterior body $21 (42.0)$ Ishmus $19 (38.0)$ Splenium $20 (40.0)$ Symmetrical $28 (56.0)$ Right predominate $11 (22.0)$ Left predominate $11 (22.0)$ Midine shift (mm) $< 5$ $< 5$ $38 (76.0)$ $\geq 5$ $12 (24.0)$ Degree of cerebral edema $N_0$ No $2 (4.0)$	3	7 (14.0)
Hemiparesis $20 (40.0)$ Seizure $9 (18.0)$ Aphasia $2 (4.0)$ Alteration of consciousness $14 (28.0)$ Progressive headache $20 (40.0)$ Behavior change $7 (14.0)$ Cranial nerve palsy $7 (14.0)$ Dizziness or vertigo $1 (2.0)$ Karnofsky performance status score $\leq 70$ $\leq 70$ $10 (20.0)$ >70 $27 (54.0)$ ImagingMean of preoperative tumor size (cm) $\pm$ SDNumber of tumor $5.12\pm1.39$ Number of tumor $8 (16.0)$ $3$ $3 (6.0)$ $\geq 4$ $7 (14.0)$ Initial multifocal appearance $18 (36.0)$ Corpus callosum involvement $20 (40.0)$ Inferior genu $23 (46.0)$ Posterior genu $23 (46.0)$ Posterior genu $23 (46.0)$ Middle body $13 (26.0)$ Posterior body $21 (42.0)$ Isthmus $19 (38.0)$ Splenium $20 (40.0)$ Middle body $13 (26.0)$ Posterior body $21 (42.0)$ Isthmus $19 (38.0)$ Splenium $20 (40.0)$ Middle body $13 (26.0)$ Posterior body $21 (42.0)$ Isthmus $19 (38.0)$ Splenium $20 (40.0)$ Symmetrical $28 (56.0)$ Right predominate $11 (22.0)$ Midine shift (mm) $< 5$ $< 5$ $38 (76.0)$ $\geq 5$ $12 (24.0)$ Degree of cerebral edema $N_0$ No $2 (4.0)$ <td>&gt;4</td> <td>6 (12.0)</td>	>4	6 (12.0)
Seizure $9$ (18.0)Aphasia $2$ (4.0)Alteration of consciousness $14$ (28.0)Progressive headache $20$ (40.0)Behavior change $7$ (14.0)Cranial nerve palsy $7$ (14.0)Dizziness or vertigo $1$ (2.0)Karnofsky performance status score $\leq 70$ $\leq 70$ $27$ (54.0)Imaging $10$ (20.0)Number of tumor $26$ (52.0) $2$ $8$ (16.0) $3$ $3$ (6.0) $\geq 4$ $7$ (14.0)Initial multifocal appearance $18$ (36.0)Corpus callosum involvement $20$ (40.0)Inferior genu $24$ (48.0)Superior genu $23$ (46.0)Posterior body $15$ (30.0)Middle body $13$ (26.0)Posterior body $21$ (42.0)Isthmus $19$ (38.0)Splenium $20$ (40.0)Symmetry of tumor $5$ Symmetrical $28$ (56.0)Right predominate $11$ (22.0)Midline shift (mm) $< 5$ $< 5$ $12$ (24.0)Degree of cerebral edema $No$ No $2$ (4.0)	Signs and symptoms	
Aphasia $2$ (4.0)Alteration of consciousness14 (28.0)Progressive headache20 (40.0)Behavior change7 (14.0)Cranial nerve palsy7 (14.0)Dizziness or vertigo1 (2.0)Karnofsky performance status score $\leq 70$ $\leq 70$ 10 (20.0)>7027 (54.0)ImagingMean of preoperative tumor size (cm) $\pm$ SDNumber of tumor5.12 $\pm$ 1.39Number of tumor8 (16.0)33 (6.0) $\geq 4$ 7 (14.0)Initial multifocal appearance18 (36.0)Corpus callosum involvement20 (40.0)Inferior genu24 (48.0)Superior genu23 (46.0)Posterior body15 (30.0)Middle body13 (26.0)Posterior body21 (42.0)Isthmus19 (38.0)Splenium20 (40.0)Symmetrical28 (56.0)Right predominate11 (22.0)Left predominate11 (22.0)Midline shift (mm) $< 5$ $< 5$ 38 (76.0) $\geq 5$ 12 (24.0)Degree of cerebral edema2 (4.0)		20 (40.0)
Alteration of consciousness14 (28.0)Progressive headache20 (40.0)Behavior change7 (14.0)Cranial nerve palsy7 (14.0)Dizziness or vertigo1 (2.0)Karnofsky performance status score $\leq 70$ $\leq 70$ 10 (20.0)>7027 (54.0)ImagingMean of preoperative tumor size (cm)±SDNumber of tumor $Single$ $2$ 8 (16.0) $3$ 3 (6.0) $\geq 4$ 7 (14.0)Initial multifocal appearance18 (36.0)Corpus callosum involvement20 (40.0)Inferior genu24 (48.0)Superior genu23 (46.0)Posterior body15 (30.0)Middle body13 (26.0)Posterior body21 (42.0)Isthmus19 (38.0)Splenium20 (40.0)Symmetrical28 (56.0)Right predominate11 (22.0)Midline shift (mm) $< 5$ $< 5$ 12 (24.0)Degree of cerebral edema2 (4.0)	Seizure	9 (18.0)
Progressive headache $20 (40.0)$ Behavior change $7 (14.0)$ Cranial nerve palsy $7 (14.0)$ Dizziness or vertigo $1 (2.0)$ Karnofsky performance status score $\leq 70$ $\leq 70$ $10 (20.0)$ >70 $27 (54.0)$ ImagingMean of preoperative tumor size (cm)±SDNumber of tumor $5.12\pm1.39$ Number of tumor $8 (16.0)$ $3$ $3 (6.0)$ $\geq 4$ $7 (14.0)$ Initial multifocal appearance $18 (36.0)$ Corpus callosum involvement $20 (40.0)$ Inferior genu $24 (48.0)$ Superior genu $23 (46.0)$ Posterior genu $23 (46.0)$ Posterior body $15 (30.0)$ Middle body $13 (26.0)$ Posterior body $21 (42.0)$ Isthmus $19 (38.0)$ Splenium $20 (40.0)$ Symmetrical $28 (56.0)$ Right predominate $11 (22.0)$ Left predominate $11 (22.0)$ Midline shift (mm) $<5$ $<5$ $38 (76.0)$ $\geq 5$ $12 (24.0)$ Degree of cerebral edema $2 (4.0)$	Aphasia	2 (4.0)
Behavior change7 (14.0)Cranial nerve palsy7 (14.0)Dizziness or vertigo1 (2.0)Karnofsky performance status score $\leq 70$ $\geq 70$ 27 (54.0)ImagingMean of preoperative tumor size (cm) $\pm$ SDNumber of tumor $5.12\pm1.39$ Number of tumor $26 (52.0)$ 28 (16.0)33 (6.0) $\geq 4$ 7 (14.0)Initial multifocal appearance18 (36.0)Corpus callosum involvement20 (40.0)Inferior genu23 (46.0)Superior genu13 (26.0)Posterior genu13 (26.0)Middle body13 (26.0)Posterior body11 (22.0)Isthmus19 (38.0)Splenium20 (40.0)Symmetrical28 (56.0)Right predominate11 (22.0)Midline shift (mm) $\leq 5$ $\leq 5$ 38 (76.0) $\geq 5$ 12 (24.0)Degree of cerebral edema2 (4.0)	Alteration of consciousness	14 (28.0)
Cranial nerve palsy7 (14.0)Dizziness or vertigo1 (2.0)Karnofsky performance status score $\leq 70$ >7027 (54.0)Imaging27 (54.0)Mean of preoperative tumor size (cm)±SD $5.12\pm1.39$ Number of tumor $26 (52.0)$ 28 (16.0)33 (6.0) $\geq 4$ 7 (14.0)Initial multifocal appearance18 (36.0)Corpus callosum involvement20 (40.0)Inferior genu23 (46.0)Superior genu23 (46.0)Posterior genu13 (26.0)Posterior body13 (26.0)Posterior body21 (42.0)Isthmus19 (38.0)Splenium20 (40.0)Symmetrical28 (56.0)Right predominate11 (22.0)Midline shift (mm) $\leq 5$ $\leq 5$ 38 (76.0) $\geq 5$ 12 (24.0)Degree of cerebral edema2 (4.0)	Progressive headache	20 (40.0)
Dizziness or vertigo1 (2.0)Karnofsky performance status score $\leq 70$ 10 (20.0)>7027 (54.0)ImagingMean of preoperative tumor size (cm)±SD $5.12\pm1.39$ Number of tumor26 (52.0)28 (16.0)33 (6.0) $\geq 4$ 7 (14.0)Initial multifocal appearance18 (36.0)Corpus callosum involvement20 (40.0)Inferior genu23 (46.0)Superior genu23 (46.0)Posterior genu13 (26.0)Posterior body15 (30.0)Middle body13 (26.0)Posterior body21 (42.0)Isthmus19 (38.0)Splenium20 (40.0)Symmetrical28 (56.0)Right predominate11 (22.0)Midline shift (mm)<5	Behavior change	7 (14.0)
Karnofsky performance status score $\leq 70$ 10 (20.0)>7027 (54.0)ImagingMean of preoperative tumor size (cm)±SD $5.12\pm1.39$ Number of tumor26 (52.0)28 (16.0)33 (6.0) $\geq 4$ 7 (14.0)Initial multifocal appearance18 (36.0)Corpus callosum involvement20 (40.0)Inferior genu23 (46.0)Superior genu18 (36.0)Anterior body15 (30.0)Middle body13 (26.0)Posterior body12 (42.0)Isthmus19 (38.0)Splenium20 (40.0)Symmetrical28 (56.0)Right predominate11 (22.0)Midline shift (mm)<5	Cranial nerve palsy	7 (14.0)
$ \begin{array}{cccc} \leq 70 & 10 & (20.0) \\ >70 & 27 & (54.0) \\ \hline \text{Imaging} & \\ \hline \text{Mean of preoperative tumor size (cm)\pm\text{SD}} & \\ \text{Single} & 26 & (52.0) \\ 2 & 8 & (16.0) \\ 3 & 3 & (6.0) \\ \geq 4 & 7 & (14.0) \\ \hline \text{Initial multifocal appearance} & 18 & (36.0) \\ \hline \text{Corpus callosum involvement}} & \\ \hline \text{Rostrum} & 20 & (40.0) \\ \hline \text{Inferior genu} & 24 & (48.0) \\ \hline \text{Superior genu} & 23 & (46.0) \\ \hline \text{Posterior genu} & 18 & (36.0) \\ \hline \text{Anterior body} & 15 & (30.0) \\ \hline \text{Middle body} & 13 & (26.0) \\ \hline \text{Posterior body} & 21 & (42.0) \\ \hline \text{Isthmus} & 19 & (38.0) \\ \hline \text{Splenium} & 20 & (40.0) \\ \hline \text{Symmetrical} & 28 & (56.0) \\ \hline \text{Right predominate} & 11 & (22.0) \\ \hline \text{Left predominate} & 11 & (22.0) \\ \hline \text{Left predominate} & 11 & (22.0) \\ \hline \text{Midline shift (mm)} & < 5 & 38 & (76.0) \\ \geq 5 & 12 & (24.0) \\ \hline \text{Degree of cerebral edema} \\ \hline \text{No} & 2 & (4.0) \\ \end{array}$	Dizziness or vertigo	1 (2.0)
>7027 (54.0)ImagingMean of preoperative tumor size (cm) $\pm$ SD5.12 $\pm$ 1.39Number of tumorSingle26 (52.0)28 (16.0)33 (6.0) $\geq$ 47 (14.0)Initial multifocal appearance18 (36.0)Corpus callosum involvement20 (40.0)Inferior genu23 (46.0)Superior genu23 (46.0)Posterior genu18 (36.0)Anterior body15 (30.0)Middle body13 (26.0)Posterior body21 (42.0)Isthmus19 (38.0)Splenium20 (40.0)Symmetrical28 (56.0)Right predominate11 (22.0)Left predominate11 (22.0)Midline shift (mm)<5	Karnofsky performance status score	
Imaging5.12±1.39Number of tumor26 (52.0)28 (16.0)33 (6.0)≥47 (14.0)Initial multifocal appearance18 (36.0)Corpus callosum involvement20 (40.0)Inferior genu24 (48.0)Superior genu23 (46.0)Posterior genu18 (36.0)Anterior body15 (30.0)Middle body13 (26.0)Posterior body21 (42.0)Isthmus19 (38.0)Splenium20 (40.0)Symmetrical28 (56.0)Right predominate11 (22.0)Left predominate11 (22.0)Midline shift (mm)<5	≤70	10 (20.0)
Mean of preoperative tumor size (cm)±SD $5.12\pm1.39$ Number of tumor $26 (52.0)$ 2 $8 (16.0)$ 3 $3 (6.0)$ ≥4 $7 (14.0)$ Initial multifocal appearance $18 (36.0)$ Corpus callosum involvement $20 (40.0)$ Inferior genu $24 (48.0)$ Superior genu $23 (46.0)$ Posterior genu $23 (46.0)$ Posterior genu $18 (36.0)$ Anterior body $15 (30.0)$ Middle body $13 (26.0)$ Posterior body $21 (42.0)$ Isthmus $19 (38.0)$ Splenium $20 (40.0)$ Symmetrical $28 (56.0)$ Right predominate $11 (22.0)$ Left predominate $11 (22.0)$ Midline shift (mm) $<5$ $<5$ $38 (76.0)$ $\geq 5$ $12 (24.0)$ Degree of cerebral edema $No$ No $2 (4.0)$	>70	27 (54.0)
Number of tumor26 (52.0)28 (16.0)33 (6.0) $\geq 4$ 7 (14.0)Initial multifocal appearance18 (36.0)Corpus callosum involvement20 (40.0)Inferior genu24 (48.0)Superior genu23 (46.0)Posterior genu18 (36.0)Anterior body15 (30.0)Middle body13 (26.0)Posterior body11 (22.0)Isthmus19 (38.0)Splenium20 (40.0)Symmetry of tumor28 (56.0)Right predominate11 (22.0)Left predominate11 (22.0)Midline shift (mm) $< 5$ $< 5$ 38 (76.0) $\geq 5$ 12 (24.0)Degree of cerebral edemaNoNo2 (4.0)	Imaging	
Single $26 (52.0)$ 2 $8 (16.0)$ 3 $3 (6.0)$ ≥4 $7 (14.0)$ Initial multifocal appearance $18 (36.0)$ Corpus callosum involvement $20 (40.0)$ Inferior genu $24 (48.0)$ Superior genu $23 (46.0)$ Posterior genu $18 (36.0)$ Anterior body $15 (30.0)$ Middle body $13 (26.0)$ Posterior body $21 (42.0)$ Isthmus $19 (38.0)$ Splenium $20 (40.0)$ Symmetry of tumor $28 (56.0)$ Right predominate $11 (22.0)$ Left predominate $11 (22.0)$ Midline shift (mm) $< 5 \\ 5 \\ 5 \\ 12 (24.0)$ Degree of cerebral edema $No $ $2 (4.0)$	Mean of preoperative tumor size (cm)±SD	5.12±1.39
28 (16.0)33 (6.0)≥47 (14.0)Initial multifocal appearance18 (36.0)Corpus callosum involvement20 (40.0)Inferior genu24 (48.0)Superior genu23 (46.0)Posterior genu18 (36.0)Anterior body15 (30.0)Middle body13 (26.0)Posterior body21 (42.0)Isthmus19 (38.0)Splenium20 (40.0)Symmetry of tumor28 (56.0)Right predominate11 (22.0)Left predominate11 (22.0)Midline shift (mm)<5	Number of tumor	
3 $3 (6.0)$ ≥47 (14.0)Initial multifocal appearance18 (36.0)Corpus callosum involvement20 (40.0)Inferior genu24 (48.0)Superior genu23 (46.0)Posterior genu18 (36.0)Anterior body15 (30.0)Middle body13 (26.0)Posterior body21 (42.0)Isthmus19 (38.0)Splenium20 (40.0)Symmetry of tumor28 (56.0)Right predominate11 (22.0)Left predominate11 (22.0)Midline shift (mm)<5	Single	26 (52.0)
≥4 7 (14.0)  Initial multifocal appearance 18 (36.0) Corpus callosum involvement Rostrum 20 (40.0) Inferior genu 24 (48.0) Superior genu 23 (46.0) Posterior genu 18 (36.0) Anterior body 15 (30.0) Middle body 13 (26.0) Posterior body 21 (42.0) Isthmus 19 (38.0) Splenium 20 (40.0) Symmetry of tumor Symmetrical 28 (56.0) Right predominate 11 (22.0) Left predominate 11 (22.0) Midline shift (mm) <5 38 (76.0) ≥5 12 (24.0) Degree of cerebral edema No 2 (4.0) (40.0) No 2 (4.0) No 2 (4.0) No 2 (4.0) Summetrical 28 (56.0) No 2 (4.0) No 2	2	8 (16.0)
Initial multifocal appearance18 (36.0)Corpus callosum involvement20 (40.0)Inferior genu24 (48.0)Superior genu23 (46.0)Posterior genu18 (36.0)Anterior body15 (30.0)Middle body13 (26.0)Posterior body21 (42.0)Isthmus19 (38.0)Splenium20 (40.0)Symmetry of tumor28 (56.0)Right predominate11 (22.0)Left predominate11 (22.0)Midline shift (mm) $< 5$ $< 5$ 38 (76.0) $\geq 5$ 12 (24.0)Degree of cerebral edemaNoNo2 (4.0)	3	3 (6.0)
Corpus callosum involvement $20 (40.0)$ Inferior genu $24 (48.0)$ Superior genu $23 (46.0)$ Posterior genu $18 (36.0)$ Anterior body $15 (30.0)$ Middle body $13 (26.0)$ Posterior body $21 (42.0)$ Isthmus $19 (38.0)$ Splenium $20 (40.0)$ Symmetry of tumor $28 (56.0)$ Right predominate $11 (22.0)$ Left predominate $11 (22.0)$ Midline shift (mm) $<5 $ $<5 $ $38 (76.0)$ $\geq 5 $ $12 (24.0)$ Degree of cerebral edema $No$ No $2 (4.0)$	$\geq 4$	7 (14.0)
Rostrum       20 (40.0)         Inferior genu       24 (48.0)         Superior genu       23 (46.0)         Posterior genu       18 (36.0)         Anterior body       15 (30.0)         Middle body       13 (26.0)         Posterior body       21 (42.0)         Isthmus       19 (38.0)         Splenium       20 (40.0)         Symmetry of tumor       20 (40.0)         Symmetrical       28 (56.0)         Right predominate       11 (22.0)         Left predominate       11 (22.0)         Midline shift (mm)       <5	Initial multifocal appearance	18 (36.0)
Inferior genu       24 (48.0)         Superior genu       23 (46.0)         Posterior genu       18 (36.0)         Anterior body       15 (30.0)         Middle body       13 (26.0)         Posterior body       21 (42.0)         Isthmus       19 (38.0)         Splenium       20 (40.0)         Symmetry of tumor       28 (56.0)         Right predominate       11 (22.0)         Left predominate       11 (22.0)         Midline shift (mm)          <5	Corpus callosum involvement	
Superior genu23 (46.0)Posterior genu18 (36.0)Anterior body15 (30.0)Middle body13 (26.0)Posterior body21 (42.0)Isthmus19 (38.0)Splenium20 (40.0)Symmetry of tumor28 (56.0)Right predominate11 (22.0)Left predominate11 (22.0)Midline shift (mm) $<5$ $<5$ 38 (76.0) $\geq 5$ 12 (24.0)Degree of cerebral edemaNoNo2 (4.0)	Rostrum	20 (40.0)
Posterior genu18 (36.0)Anterior body15 (30.0)Middle body13 (26.0)Posterior body21 (42.0)Isthmus19 (38.0)Splenium20 (40.0)Symmetry of tumor28 (56.0)Right predominate11 (22.0)Left predominate11 (22.0)Midline shift (mm) $< 5$ $< 5$ 38 (76.0) $\geq 5$ 12 (24.0)Degree of cerebral edema $No$ No2 (4.0)	Inferior genu	24 (48.0)
Anterior body15 (30.0)Middle body13 (26.0)Posterior body21 (42.0)Isthmus19 (38.0)Splenium20 (40.0)Symmetry of tumor28 (56.0)Right predominate11 (22.0)Left predominate11 (22.0)Midline shift (mm) $<5$ $<5$ 38 (76.0) $\geq 5$ 12 (24.0)Degree of cerebral edemaNoNo2 (4.0)	Superior genu	23 (46.0)
Middle body13 (26.0)Posterior body21 (42.0)Isthmus19 (38.0)Splenium20 (40.0)Symmetry of tumor28 (56.0)Right predominate11 (22.0)Left predominate11 (22.0)Midline shift (mm) $<5$ $<5$ 38 (76.0) $\geq 5$ 12 (24.0)Degree of cerebral edemaNoNo2 (4.0)	Posterior genu	18 (36.0)
Posterior body21 (42.0)Isthmus19 (38.0)Splenium20 (40.0)Symmetry of tumor28 (56.0)Right predominate11 (22.0)Left predominate11 (22.0)Midline shift (mm) $<5$ $<5$ 38 (76.0) $\geq 5$ 12 (24.0)Degree of cerebral edemaNoNo2 (4.0)	Anterior body	15 (30.0)
Isthmus19 (38.0)Splenium20 (40.0)Symmetry of tumor28 (56.0)Right predominate11 (22.0)Left predominate11 (22.0)Midline shift (mm) $<5$ $<5$ 38 (76.0) $\geq 5$ 12 (24.0)Degree of cerebral edemaNoNo2 (4.0)	Middle body	13 (26.0)
Splenium20 (40.0)Symmetry of tumor28 (56.0)Right predominate11 (22.0)Left predominate11 (22.0)Midline shift (mm) $<5$ $<5$ 38 (76.0) $\geq 5$ 12 (24.0)Degree of cerebral edemaNoNo2 (4.0)	Posterior body	21 (42.0)
Symmetry of tumorSymmetrical28 (56.0)Right predominate11 (22.0)Left predominate11 (22.0)Midline shift (mm) $(5 - 38 (76.0))$ $\geq 5$ 12 (24.0)Degree of cerebral edemaNoNo2 (4.0)	Isthmus	19 (38.0)
Symmetrical28 (56.0)Right predominate11 (22.0)Left predominate11 (22.0)Midline shift (mm) $38 (76.0)$ $\geq 5$ 12 (24.0)Degree of cerebral edema $No$ $No$ 2 (4.0)	Splenium	20 (40.0)
Symmetrical28 (56.0)Right predominate11 (22.0)Left predominate11 (22.0)Midline shift (mm) $38 (76.0)$ $\geq 5$ 12 (24.0)Degree of cerebral edema $No$ $No$ 2 (4.0)	Symmetry of tumor	
Left predominate11 (22.0)Midline shift (mm) $<5$ $<5$ 38 (76.0) $\geq 5$ 12 (24.0)Degree of cerebral edema $<$ No2 (4.0)		28 (56.0)
Left predominate11 (22.0)Midline shift (mm) $<5$ $<5$ 38 (76.0) $\geq 5$ 12 (24.0)Degree of cerebral edema $<$ No2 (4.0)	Right predominate	11 (22.0)
Midline shift (mm) $38 (76.0)$ $\geq 5$ 12 (24.0)Degree of cerebral edema $2 (4.0)$		
$<5$ $38 (76.0)$ $\geq 5$ $12 (24.0)$ Degree of cerebral edema $2 (4.0)$		. ,
≥5 12 (24.0) Degree of cerebral edema No 2 (4.0)		38 (76.0)
Degree of cerebral edema No 2 (4.0)		
No 2 (4.0)	—	
Contd	-	2 (4.0)
		Contd

<b>n</b> (%) 3 (26.0) 25 (50) 10 (20) 6 (72.0) 4 (8.0) 2 (4.0) 3 (16.0) 8 (16.0) 6 (12.0)
25 (50) 10 (20) 6 (72.0) 4 (8.0) 2 (4.0) 8 (16.0) 8 (16.0)
10 (20) 6 (72.0) 4 (8.0) 2 (4.0) 8 (16.0) 8 (16.0)
6 (72.0) 4 (8.0) 2 (4.0) 3 (16.0) 8 (16.0)
4 (8.0) 2 (4.0) 3 (16.0) 3 (16.0)
4 (8.0) 2 (4.0) 3 (16.0) 8 (16.0)
2 (4.0) 3 (16.0) 3 (16.0)
8 (16.0) 8 (16.0)
8 (16.0)
. ,
. ,
5 (12.0)
6 (72.0)
7 (34.0)
7 (14.0)
4 (8.0)
7 (34.0)
5 (10.0)
6 (6.0)
2 (4.0)
3 (6.0)
5 (12.0)
5 (10.0)
7 (14.0)
4 (8.0)
3 (6.0)
7 (54.0)
3 (6.0)
1 (2.0)
0
74±658

CSF: Cerebrospinal fluid, LDH: Lactate dehydrogenase,

DLBC: Diffuse large B-cell lymphoma, SD: Standard deviation

found in males and were common in adults. Therefore, the mean age was 48.94 (+SD 16.3) while ranging in age between 11 and 84 years. The patients usually suffered progressive headaches and hemiparesis. Less than 20% of cases had seizures at the presentation. Most of the patients had an unfavorable performance status. Most glioma was found in adults with a mean age of 48.1 years  $\pm$  SD 15.3. There was one case of a 13-year-old boy with diffuse astrocytoma. Moreover, all of PCNL was in the adult population, with a mean age of 55.5 years  $\pm$  SD 11.9.

The diffuse large B-cell lymphoma with non-AIDS was the most common diagnosis while glioblastoma could be found in 30% of cases. Interestingly, the germ cell tumor was rarely diagnosed (6%). Based on anatomical configuration, the tumors immersed frequently at the genu of corpus callosum while 12% of tumors involved the whole corpus callosum. In detail, there were PCNL (66.6%), glioblastoma (16.7%), and germ cell tumor (16.7%) as shown in Figure 1e.

Hypervascularization of the tumor was noticed in glioma while there were no signs of flow void seen in lymphoma or germ cell tumors (Chi-square test, P < 0.001). Two-thirds (58.8%) of the hypervascular configurations were found in glioblastoma whereas the remaining configurations were diffuse astrocytoma (23.5%), anaplastic astrocytoma (11.8%), and gemistrocytic astrocytoma (5.9%). Almost half of tumor necrosis (44.8%) were observed in glioma and more than two-thirds (64.3%) had extensive necrosis (>50% of tumor size) in glioblastoma.

Table 2 demonstrates the treatment and outcome of butterfly tumors. Surgical management was the treatment of choice in butterfly tumors because histological diagnosis should be confirmed. The majority of operations were flameless navigator-guided biopsies; there were no cases of total tumor resection. Adjuvant therapy after surgery was radiation and chemotherapy. According to histology, several regimens of chemotherapy were chosen in 34% of cases. Unfortunately, the general outcome of butterfly tumor was quite poor. Half of the patients developed progressive diseases. The mortality rate was 78%.

#### Survival of butterfly tumor

The prognosis of butterfly tumor was pitiable as shown in Figure 2a. Thus, the overall median survival time was 16.03 (95% confidence interval [CI]: 14.0–19.8), while the 1-, 2-, and 5-year survival probability were 78.3, 24.3, and 8.1, respectively. Allowing for histology, glioblastoma was the most fatal tumor with a very poor prognosis. The median survival time of the disease was 8.49 (95% CI: 1.47–17.40), whereas diffuse astrocytoma had a favorable prognosis. In addition, anaplastic astrocytoma had a survival similar with PCNL as shown in Table 3.

According to the aim of the study, the Cox proportional hazard regression model was used to analyze each factor which correlated with survival. Table 4 shows the results of both univariate and multivariate analysis. Initially, the significant factors were age >40 years, KPS score  $\leq$ 70, degree of tumor necrosis, tumor at posterior genu and splenium, tumor extended to frontal lobe, and glioblastoma in univariate analysis. KPS score  $\leq$ 70, splenium tumor, and glioblastoma were significant predictors associated with death. Finally, the Kaplan–Meier survival curves were constructed and log-rank tests were used to analyze the factors associated with death. Finally, KPS score  $\leq$ 70, splenium involvement, and glioblastoma

Table 2: Treatment and outcome of butterfly lesion				
	n (%)			
Treatment				
Surgery				
Flameless navigator guide biopsy	42 (84.0)			
Partial resection	7 (14.0)			
Decompressive craniectomy with tumor resection	1 (2.0)			
Radiation therapy				
No	11 (22.0)			
Cranial	37 (74.0)			
Craniospinal	2 (4.0)			
Chemotherapy				
No	33 (66.0)			
Temozolomide	8 (16.0)			
Methotrexate	6 (12.0)			
Vincristine with cyclophosphamide	1 (2.0)			
Other regimens	2 (4.0)			
Complication				
Brain herniation	3 (6.0)			
Postoperative hemorrhage	2 (4.0)			
Postoperative CSF leakage	1 (2.0)			
Surgical site infection	2 (4.0)			
Outcome				
Death	39 (78.0)			
Progressive disease	25 (50.0)			
Larger residual tumor	11 (22.0)			
Newly distant tumor	7 (14.0)			
Delay leptomeningeal dissemination	1 (2.0)			
Larger tumor with newly distant tumor	1 (2.0)			
Larger tumor with delay leptomeningeal dissemination	4 (8.0)			
Larger tumor, newly distant tumor, and delay	1 (2.0)			
leptomeningeal dissemination				
Histology of butterfly lesion				
DLBC	18 (36.0)			
Glioblastoma	15 (30.0)			
Anaplastic astrocytoma	5 (10.0)			
Diffuse astrocytoma	7 (14.0)			
Gemistocystic astrocytoma	2 (4.0)			
Germinoma	2 (4.0)			
Yolk sac tumor	1 (2.0)			
CSF: Cerebrospinal fluid DI BC: Diffuse large B-cell ly				

CSF: Cerebrospinal fluid, DLBC: Diffuse large B-cell lymphoma

were significant predictors associated with death as shown in Figure 2b-d.

#### DISCUSSION

The intracranial neoplasms involving the bilateral corpus callosum construct a midline configuration in the axial plain which looks like a butterfly in the head. The differential diagnoses in these lesions are infection,<sup>[13]</sup> trauma (diffuse axonal injury),<sup>[14]</sup> demyelinating disease,<sup>[15]</sup> or tumor.<sup>[3,4]</sup> Therefore, the majority of butterfly lesions are primary malignant tumors, especially PCNL. In the literature, butterfly glioblastomas have frequently been mentioned.<sup>[3,16,17]</sup>

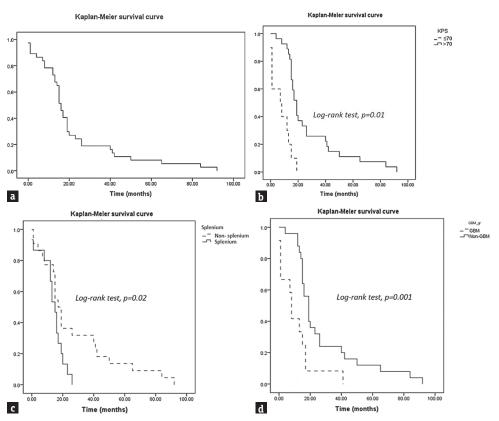

Figure 2: Survival of the butterfly tumor according to prognostic factors using Kaplan–Meier curves and log-rank tests. (a) Overall survival curve with the median overall survival 16.03 months (95% confidence interval: 14.0–19.8). (b) The patients who had Karnofsky Performance Status >70 (solid line) and Karnofsky Performance Status  $\leq$ 70 (dashed line). (c) Splenium cluster (solid line) and nonsplenium cluster (dashed line). (d) Glioblastoma subgroup (dashed line) and nonsplenium cluster (dashed line).

Table 3: Survival time of butterfly lesion				
Butterfly tumor	Median survival time (month)	S	//0)	
		1 year	2 years	5 years
Overall	16.03	78.3	24.3	8.1
Diffuse astrocytoma	26.59	100.0	66.7	33.3
Gemistocytic astrocytoma	20.32	100.0	50.0	0
Anaplastic astrocytoma	15.37	75.0	25.0	25.0
Glioblastoma	8.49	41.6	8.3	0
DLBC	16.16	100.0	15.3	0

DLBC: Diffuse large B-cell lymphoma

Conversely, diffuse large B-cell lymphomas were more common than glioblastomas in the present study.

Considering the clinical manifestations of these tumors, progressive headaches, and motor weakness are common presentations due to large tumors, perhaps, extending into the motor pathway. In spite of a common tumor invading at the genu, the splenium was a significant location for predicting prognosis. The corpus callosum has complex fibers connected to both the cerebral interhemispheres. Based on diffuse tensor imaging, Rimkus *et al.* studied the neuronal damage of the corpus callosum in relapsing-remitting multiple sclerosis. The destruction of the corpus callosum significantly increased

in the posterior midbody and splenium.<sup>[18]</sup> Acceleration loading involved the corpus callosum, especially in genu, was correlated with unfavorable outcome in traumatic brain injuries.<sup>[14,19,20]</sup> Contrariwise, the tumor invading the splenium of the corpus callosum is associated with poor outcome in multivariate analysis. As the splenium realized in several associative pathways is associated with memory and cognitive function, the pathology at this region made for worse prognosis.<sup>[21]</sup>

Furthermore, patient performance status is the key to favorable outcome and prognosis in neurooncology. Focusing primarily on B-cell central nervous system (CNS) lymphoma, poor performance status

Factor	Univariate analysi	S	rd ratio for death Multivariable analysis		
	Hazard ratio (95% CI)	Р	Hazard ratio (95% CI)	Р	
Sex					
Male	Reference				
Female	1.15 (0.59-2.26)	0.67			
Age (year)					
<u>≤</u> 40	Reference		Reference		
>40	2.51 (1.05-6.02)	0.03	0.77 (0.25-2.40)	0.66	
Signs and symptoms*					
Hemiparesis	1.99 (0.95-4.14)	0.06			
Seizure	0.61 (0.24-1.49)	0.28			
Aphasia	0.66 (0.08-4.89)	0.68			
Alteration of consciousness	1.96 (0.96-4.01)	0.06			
Progressive headache	0.90 (0.44-1.83)	0.78			
Behavior change	1.06 (0.45-2.45)	0.88			
Cranial nerve palsy	1.10 (0.42-2.86)	0.84			
Dizziness and vertigo	2.73 (0.35-21.24)	0.33			
Karnofsky performance status score					
≤70	Reference		Reference		
>70	0.94 (0.91-9.78)	0.002	0.02 (0.005-0.13)	< 0.001	
Preoperative tumor size (cm)					
<5	Reference				
≥5	1.27 (0.62-2.59)	0.50			
Number of tumor					
Single	Reference				
Multiple	0.83 (0.41-1.66)	0.61			
Corpus callosum involvement*					
Rostrum	1.08 (0.54-2.13)	0.82			
Inferior genu	0.87 (0.44-1.71)	0.70			
Superior genu	1.21 (0.63-2.35)	0.55			
Posterior genu	2.13 (1.06-4.67)	0.03	1.96 (0.76-5.07)	0.16	
Anterior body	1.15 (0.57-2.33)	0.69			
Middle body	1.10 (0.52-2.31)	0.26			
Posterior body	1.08 (0.55-2.14)	0.80			
Isthmus	1.76 (0.86-3.58)	0.11			
Splenium	2.14 (1.02-4.49)	0.04	5.23 (1.85-14.76)	0.002	
Symmetry of tumor					
Symmetrical	Reference				
Asymmetrical	0.76 (0.49-1.19)	0.24			
Midline shift (mm)					
<5	Reference				
≥5	1.18 (0.53-2.61)	0.68			
Degree of cerebral edema					
<tumor< td=""><td>Reference</td><td></td><td></td><td></td></tumor<>	Reference				
≥tumor	1.09 (0.53-2.20)	0.80			
Degree of necrosis (%)					
<50	Reference		Reference		
≥50	4.22 (1.60-11.14)	0.004	3.79 (0.84-17.14)	0.08	
Degree of enhancement					
No-low enhancement	Reference				
High enhancement	1.56 (0.74-3.27)	0.23			
Hypervascularization*	1.34 (0.67-2.67)	0.39			
Intratumoral hemorrhage*	1.07 (3.75-3.07)	0.89			
Cystic appearance*	0.54 (0.12-2.40)	0.42			

S62

Table 4: Contd					
Factor	Univariate analysis		Multivariable analysis		
	Hazard ratio (95% CI)	Р	Hazard ratio (95% CI)	Р	
Frontal lobe extension*	0.36 (0.16-0.78)	0.01	0.90 (0.31-2.59)	0.85	
Leptomeningeal dissemination*	1.15 (0.66-2.00)	0.61			
Surgery					
Biopsy	Reference				
Resection	0.60 (0.20-1.75)	0.35			
Radiation therapy*	0.71 (0.35-1.44)	0.34			
Chemotherapy*	1.00 (0.67-1.50)	0.98			
Histology					
Diffuse astrocytoma	Reference		Reference		
Anaplastic astrocytoma	2.54 (0.63-10.26)	0.18	1.39 (0.56-9.70)	0.63	
Glioblastoma	6.56 (1.99-21.64)	0.002	61.48 (0.44-447.38)	< 0.001	
DLBC	2.91 (0.91-9.29)	0.07	1.49 (0.36-6.10)	0.57	

\*Reference is "no group" according to each factor. CI: Confidence interval, DLBC: Diffuse large B-cell lymphoma

was a significant factor associated with prognosis. Moreover, lymphoma involved the deep structure of the brain, such as corpus callosum, basal ganglion, and the brainstem and was significantly associated with poor survival.<sup>[4]</sup> In addition, butterfly lymphoma had a median survival time shorter than nondeep-seated PCNL (16.16 months vs. 35–52 months,<sup>[4,8]</sup> respectively).

Considering the patients with glioma, previous studies reported the clinical characteristics of low-grade glioma associated with negative factors included being aged >40 years at diagnosis, presence of neurologic deficit before surgery seizure, diameter of the tumor >6 cm, KPS score <70, tumor crossing the midline, and astrocytoma histology subtype.<sup>[22-24]</sup>

High-grade glioma has negative factors, including being aged >50 years, KPS score <70, glioblastoma subtype, tumor resection >98%, postoperative radiation, and temozolomide in the glioblastoma subtype.<sup>[12,25-27]</sup>

In multivariable analysis, glioblastoma histology subtype was the unfavorable predictor of survival outcome. Considering glioma, the histologic subtype and grading demonstrated the significant prognostic value.<sup>[28]</sup> The median overall survival was between 100 months and 10.5 years for the patient with low-grade glioma,<sup>[22,23]</sup> 16 months for anaplastic astrocytoma,<sup>[25]</sup> and 6–14 months for glioblastoma.<sup>[29,30]</sup>

We reported the median survival of butterfly glioblastoma was 8.49 months, which is similar to the previous study,<sup>[3]</sup> whereas patients with nonbutterfly glioblastoma who received a biopsy had a median survival between 6.3 and 6.6 months.<sup>[29,31]</sup> Limitations of these clusters are unresectable. Lacroix *et al.* mentioned the extensive tumor resection of more than 98% that

improved the prognosis in multivariable analysis.<sup>[12]</sup> Perhaps, surgical management was inadequate; thus, tumor load influenced more than adjuvant therapy. Therefore, the type of adjuvant chemotherapy was not a significant factor.

For glioma, the classification of the CNS tumor was revised in 2016. One of the new entities is the diffuse midline glioma which often involves the brainstem, spinal cord, or thalamus and is commonly found in the pediatric population. In addition, these tumors are associated with K27M mutations in the gene H3F3A.<sup>[32-34]</sup> Although the butterfly gliomas are in the anatomical midline, these tumors are not mentioned in the new entity. Furthermore, the corpus callosum gliomas are mainly established in adults. The authors hypothesize that butterfly glioma might be a subcategory of diffuse glioma. Furthermore, IDH status has recently been used to predict prognosis in glioma. Zakrzewska et al. reported that the molecular profiles of butterfly glioblastoma were not associated with TP53, epidermal growth factor receptor, and MDM2 alterations. However, the right hemispheric tumor had a high level of microsatellite instability and loss of heterozygosity (LOH) in chromosome 5q, 9p, and 13q while the left side tumors had LOH in chromosome 3p, 5q, 9p, 9q, 10p, 10q, and 13q.<sup>[17]</sup> The molecular investigation in these types of tumors needs to be explored for a descriptive unique subtype.

The other limitations of the present study are its retrospective methodology and population size; however, this method is appropriate for the unusual manifestation of disease. Clarifying definitions before review helps diminish bias. On the contrary, the strengths of this present study include focusing on strong outcome. Mortality is solid evidence in which to assess outcome and prognosis.

### CONCLUSIONS

This study provides a widespread assessment of butterfly lesions, including clinical characteristics, treatment, outcome, and prognosis. The results highlight the factors which significantly impact survival, including good performance status, splenium tumor involvement, and glioblastoma cluster. Furthermore, butterfly glioma might be organized into a specific cohort. Genetic profiling is feasibly useful to distinguish between diffuse midline glioma and butterfly glioma subtype in the future.

# Financial support and sponsorship

Nil.

#### **Conflicts of interest**

There are no conflicts of interest.

#### References

- Bourekas EC, Varakis K, Bruns D, Christoforidis GA, Baujan M, Slone HW, *et al.* Lesions of the corpus callosum: MR imaging and differential considerations in adults and children. AJR Am J Roentgenol 2002;179:251-7.
- 2. Georgy BA, Hesselink JR, Jernigan TL. MR imaging of the corpus callosum. AJR Am J Roentgenol 1993;160:949-55.
- Dziurzynski K, Blas-Boria D, Suki D, Cahill DP, Prabhu SS, Puduvalli V, *et al.* Butterfly glioblastomas: A retrospective review and qualitative assessment of outcomes. J Neurooncol 2012;109:555-63.
- Iwadate Y, Suganami A, Ikegami S, Shinozaki N, Matsutani T, Tamura Y, *et al.* Non-deep-seated primary CNS lymphoma: Therapeutic responses and a molecular signature. J Neurooncol 2014;117:261-8.
- Kei PL, Kok TY, Linn YC, Padhy AK. Butterfly lesion of the corpus callosum: An unusual case of extramedullary myeloid sarcoma (granulocytic sarcoma). Clin Nucl Med 2011;36:365-6.
- Chaudhari VV, Yim CM, Hathout H, Lai A, Donovan SM. Atypical imaging appearance of toxoplasmosis in an HIV patient as a butterfly lesion. J Magn Reson Imaging 2009;30:873-5.
- Hammersen S, Brock M, Cervós-Navarro J. Adult neuronal ceroid lipofuscinosis with clinical findings consistent with a butterfly glioma. Case report. J Neurosurg 1998;88:314-8.
- Dalia S, Forsyth P, Chavez J, Price S, Shah B, Bello C, *et al.* Primary B-cell CNS lymphoma clinicopathologic and treatment outcomes in 89 patients from a single tertiary care center. Int J Hematol 2014;99:450-6.
- Highley JR, Esiri MM, McDonald B, Cortina-Borja M, Herron BM, Crow TJ. The size and fibre composition of the corpus callosum with respect to gender and schizophrenia: A post-mortem study. Brain 1999;122(Pt 1):99-110.
- Karnofsky DA, Abelmann WH, Craver LF, Burchenal JH. The use of the nitrogen mustards in the palliative treatment of carcinoma – With particular reference to bronchogenic carcinoma. Cancer 1948;1:634-56.
- Kato H, Kanematsu M, Mizuta K, Aoki M, Kuze B, Ohno T, et al. "Flow-void" sign at MR imaging: A rare finding of extracranial head and neck schwannomas. J Magn Reson Imaging 2010;31:703-5.
- 12. Lacroix M, Abi-Said D, Fourney DR, Gokaslan ZL, Shi W, DeMonte F, *et al.* A multivariate analysis of 416 patients with

glioblastoma multiforme: Prognosis, extent of resection, and survival. J Neurosurg 2001;95:190-8.

- 13. Tahara J, Shinozuka J, Awaguni H, Tanaka SI, Makino S, Maruyama R, *et al.* Mild encephalopathy with reversible lesions in the splenium of corpus callosum and bilateral cerebral deep white matter in identical twins. Pediatr Rep 2016;8:6615.
- Mendelsohn DB, Levin HS, Harward H, Bruce D. Corpus callosum lesions after closed head injury in children: MRI, clinical features and outcome. Neuroradiology 1992;34:384-8.
- Bower RS, Burrus TM, Giannini C, Erickson BJ, Meyer FB, Pirko I, *et al.* Teaching neuroimages: Demyelinating disease mimicking butterfly high-grade glioma. Neurology 2010;75:e4-5.
- Arora M, Praharaj SK. Butterfly glioma of corpus callosum presenting as catatonia. World J Biol Psychiatry 2007;8:54-5.
- Zakrzewska M, Szybka M, Zakrzewski K, Biernat W, Kordek R, Rieske P, *et al.* Diverse molecular pattern in a bihemispheric glioblastoma (butterfly glioma) in a 16-year-old boy. Cancer Genet Cytogenet 2007;177:125-30.
- Rimkus Cde M, Junqueira Tde F, Callegaro D, Otaduy MC, Leite Cda C. Segmented corpus callosum diffusivity correlates with the Expanded Disability Status Scale score in the early stages of relapsing-remitting multiple sclerosis. Clinics (Sao Paulo) 2013;68:1115-20.
- Cicuendez M, Castaño-León A, Ramos A, Hilario A, Gómez PA, Lagares A. Prognostic value of corpus callosum injuries in severe head trauma. Acta Neurochir (Wien) 2017;159:25-32.
- Matsukawa H, Shinoda M, Fujii M, Takahashi O, Yamamoto D, Murakata A, *et al.* Genu of corpus callosum in diffuse axonal injury induces a worse 1-year outcome in patients with traumatic brain injury. Acta Neurochir (Wien) 2011;153:1687-93.
- Sammler D, Kotz SA, Eckstein K, Ott DV, Friederici AD. Prosody meets syntax: The role of the corpus callosum. Brain 2010;133:2643-55.
- Leighton C, Fisher B, Bauman G, Depiero S, Stitt L, MacDonald D, *et al.* Supratentorial low-grade glioma in adults: An analysis of prognostic factors and timing of radiation. J Clin Oncol 1997;15:1294-301.
- Lote K, Egeland T, Hager B, Stenwig B, Skullerud K, Berg-Johnsen J, *et al.* Survival, prognostic factors, and therapeutic efficacy in low-grade glioma: A retrospective study in 379 patients. J Clin Oncol 1997;15:3129-40.
- 24. Pignatti F, van den Bent M, Curran D, Debruyne C, Sylvester R, Therasse P, *et al.* Prognostic factors for survival in adult patients with cerebral low-grade glioma. J Clin Oncol 2002;20:2076-84.
- 25. Sarica FB, Cekinmez M, Tufan K, Sen O, Onal HC, Mertsoylu H, et al. Five-year follow-up results for patients diagnosed with anaplastic astrocytoma and effectiveness of concomitant therapy with temozolomide for recurrent anaplastic astrocytoma. Asian J Neurosurg 2012;7:181-90.
- 26. Stupp R, Hegi ME, Mason WP, van den Bent MJ, Taphoorn MJ, Janzer RC, *et al.* Effects of radiotherapy with concomitant and adjuvant temozolomide versus radiotherapy alone on survival in glioblastoma in a randomised phase III study: 5-year analysis of the EORTC-NCIC trial. Lancet Oncol 2009;10:459-66.
- 27. Wen PY, Kesari S. Malignant glioma in adults. N Engl J Med 2008;21:492-506.
- Iwamoto FM, Reiner AS, Nayak L, Panageas KS, Elkin EB, Abrey LE. Prognosis and patterns of care in elderly patients with glioma. Cancer 2009;115:5534-40.
- Filippini G, Falcone C, Boiardi A, Broggi G, Bruzzone MG, Caldiroli D, *et al.* Prognostic factors for survival in 676 consecutive patients with newly diagnosed primary glioblastoma. Neuro Oncol 2008;10:79-87.

S64

- Ma X, Lv Y, Liu J, Wang D, Huaug Q, *et al.* Survival analysis of 205 patients with glioblastoma multiforme: Clinical characteristics, treatment and prognosis in China. J Clin Neurosci 2009;16:1595-8.
- Simpson JR, Horton J, Scott C, Curran WJ, Rubin P, Fischbach J, *et al.* Influence of location and extent of surgical resection on survival of patients with glioblastoma multiforme: Results of three consecutive Radiation Therapy Oncology Group (RTOG) clinical trials. Int J Radiat Oncol Biol Phys 1993;26:239-44.
- 32. Louis DN, Perry A, Reifenberger G, von Deimling A,

Figarella-Branger D6, Cavenee WK, *et al.* The 2016 World Health Organization Classification of Tumors of the Central Nervous System: A summary. Acta Neuropathol 2016;131:803-20.

- Sturm D, Witt H, Hovestadt V, Khuong-Quang DA, Jones DT, Konermann C, *et al.* Hotspot mutations in H3F3A and IDH1 define distinct epigenetic and biological subgroups of glioblastoma. Cancer Cell 2012;22:425-37.
- Venneti S, Santi M, Felicella MM, Yarilin D, Phillips JJ, Sullivan LM, *et al.* A sensitive and specific histopathologic prognostic marker for H3F3A K27M mutant pediatric glioblastomas. Acta Neuropathol 2014;128:743-53.