Endoscopic endonasal repair of spontaneous sphenoid sinus lateral wall meningocele presenting with cerebrospinal fluid leak

Ali Erdem Yıldırım, Denizhan Dıvanlıoglu, Nuri Eralp Cetınalp, Ahmed Deniz Belen

Department of Neurosurgery, Ankara Numune Education and Research Hospital, Ankara, Turkey

ABSTRACT

Spontaneous sphenoid sinus lateral wall meningoceles are rare lesions with an unknown etiology. Endoscopic endonasal technique is a considerable route in the treatment of this condition. The aim of this paper is to report the etiology, surgical technique, and outcome in a patient repaired via endoscopic endonasal approach. A 51-year-old male patient applied with rhinorrhea started three months ago after an upper respiratory infection. There were no history of trauma or sinus operation. Biochemical analysis of the fluid was positive for beta-2-transferrin. This asypthomatic patient had undergone for repairment of lateral sphenoid sinus meningocele with endoscopic endonasal transsphenoidal approach. After endoscopic endonasal meningocele closure procedure no complications occured and a quick recovery was observed. Endoscopic endonasal approach is an effective and safe treatment modality of spontaneous lateral sphenoid sinus meningoceles and efficient in anterior skull base reconstruction.

Key words: Cerebrospinal fluid leak, endoscopic endonasal surgery, meningocele, sphenoid sinus lateral wall, spontaneus

Introduction

Meningoencephaloceles or meningoceles of sphenoid sinus are infrequent lesions which occur as a result of trauma, iatrogenic injury, or skull base erosion due to inflammatory or neoplastic disorders.^[1] Spontaneous meningocele of the sphenoid sinus lateral wall is extremely rare and the theory behind that is the incoplete fusion of sphenoid greater wing embriyologic precursor with presphenoid and basisiphenoid which can be concluded in a persistent channel called the lateral craniopharyngeal (Stenberg) canal.^[1,2] Erosion of skull base and increased intracranial pressure with the background of spontaneous meningocele of lateral sphenoid sinus is another suggested theory.^[3] Also in congenital skull base, defects may be diagnosed in adulthood

Access this article online	
Quick Response Code:	
	Website: www.ruralneuropractice.com
	DOI: 10.4103/0976-3147.131668

incidentally during an investigation for headache, CSF-rinorrhea or meningitis.^[1] Beta 2 transferrin, MRI and CT cisternographies should be done for diagnosis. The main target for the treatment is to prevent complications such as meningitidis, intracranial abscess and pneumocephalus.^[4]

Traditional treatment for CSF-leak via craniotomy with 70-80% success.^[4] Besides some known advantages of the transcranial approach, there is a 40% recurrence rate reported with the increased morbidity including anosmia, frontal lobe injury, seisures, memory deficits and intracranial hemorrages.^[2,5] Endoscopic endonasal technique eliminates most of the limitations and became highly considerable. With the endoscopic procedure not only an excellent visualization is provided but there are also many outcome studies reporting decreased morbidity rates and improved closure rates.^[6] Besides being safe and efficient, endoscopic endonasal surgery is also sufficient in protection of nasal anatomic structures and normal neural functions. In this report, we present a rarely seen case of spontaneous meningocele of lateral sphenoid sinus who received a endoscopic endonasal repair procedure.

Address for correspondence:

Dr. Ali Erdem Yildirim MD, Department of Neurosurgery, Ankara Numune Research and Education Hospital, Ankara, Turkey. E-mail: alierdemyildirim@gmail.com

Case Report

A 51-year-old male patient applied to our hospital with the complaint of rhinorrhea started three months ago after an upper respiratory infection. There were no any other symptoms present such as headache or fever and also there were no history of trauma or sinus operation. Biochemical analysis of the fluid was positive for beta-2-transferrin. Cranial MRI and CT cisternography images show a fluid collection in the right sphenoid sinus and confirm a lateral sphenoid sinus meningocele [Figure 1]. The patient was operated via endoscopic endonasal transsphenoidal approach. In the surgical procedure, a meningocele sac originating from the lateral wall of the right sphenoid sinus exposed subsequent to removal of the sphenoid sinus floor by the right mononostril approach. A CSF leakage was observed from the meningocele sac [Figure 2]. After resection of the meningocele by bipolar electrocoagulation, remnants of the sac were pushed through the bony defect in the lateral wall of the sphenoid sinus by using 30 degree optic endoscope. For a multilayer complete closure of the bony defect, we used fat and fascia lata grafts respectively, harvested from the right lateral thigh incision [Figure 3]. That followed with the application of fibrin sealent. We did not use a lumbar drainage cathether in this patient.

Postoperatively the patient was conscious, responsive and his general condition was good with normal vital functions. No postoperative complication occured and he was discharged at the fifth day of hospitalization. After six months of postoperative follow-up, there was no reccurrence or complication observed.

Discussion

Spontaneous meningocele of lateral sphenoid sinus is an extreme incident without a well understood etiology. Anterior skull base meningoceles could be classified based on the location as described by Van Nouhuys and Bruyn: Sphenoorbital, sphenoethmoid, transethmoid (cribiform), sphenomaxillary, and transsphenoid.^[7] Medial parasellar lesions are relatively more common and may occur with the empty sella syndrome.^[1] The lateral wall meningoceles of the sphenoid sinus are uncommon and generally occur in 26-40% of the patients that have extensive lateral sphenoid sinus pneumatization into the pterygoid process.^[8] A defect of the middle cranial fossa may result in herniation of the temporal lobe into the sphenoid sinus and CSF leakage.^[1] Congenital lateral sphenoid sinus meningoceles are exceedingly rare and theoretically arise from the developmental errors that

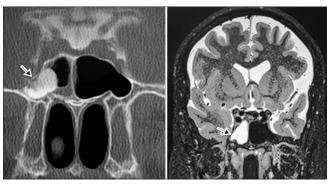

Figure 1: Coronal cranial MRI (T2-weighted) and CT cisternography images of the patient. Arrows showing the lateral sphenoid sinus meningocele

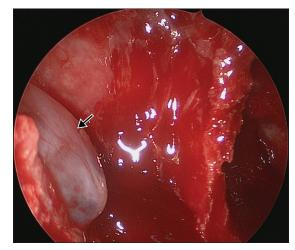

Figure 2: Endoscopic view of sphenoid sinus. Arrow showing the meningocele sac

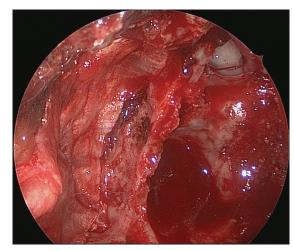

Figure 3: Endoscopic view of sphenoid sinus after meningocele repairment with fascia lata autograft

ocur during the embryogenesis. Incomplete fusion of the greater sphenoid wings with the presphenoid and basisphenoid can result in a persistent lateral craniopharyngeal canal (Sternberg canal) which is first described by Sternberg.^[2] Persistence of craniopheringeal canal may also result in a meningocele and CSF leak.^[1] For the diagnosis of meningocele, various diagnostic modalities, including biochemical (beta-2 transferrin) and imaging studies (CT, MRI, and cisternography), have been previously described in the literature.^[9] The treatment of patients with spontaneous meningocele of the lateral sphenoid sinus is controversial in the literature. There are many surgical repairment procedures described, but there is no common consensus in this management yet. Previously, treatment of skull base meningoceles performed by transcranial approach with a success rate of 70-80% which is not sufficient in terms of neurosurgery. Transcranial approach has some advantages but, besides its advantages, it causes various important morbidities like anosmia, frontal lobe retraction, seizure induction, memory loss and intracranial bleeding.^[5] Today, with advancement of endoscopic surgery, it is possible to treat these diseases with endoscopic endonasal transsphenoidal approach which is a relatively noninvasive technique. There are many reports supported endoscopic approaches to this area.^[6,10] The use of both angled scopes and excellent visualization without any brain retraction is the main advantages of this technique. We obtained a favorable result in our spontaneous lateral sphenoid sinüs meningocele case by conducting endoscopic endonasal repair procedure.

Spontaneous sphenoid sinus lateral wall meningoceles may occur because of increased ICP or persistant lateral craniopharyngeal canal. The clinical manifestations of these lesions are used to be CSF rhinorrhea, headache, and meningitis. By the transsphenoidal approach it is easier to access these lesions located in the sphenoid sinus lateral recess then the transcranial way and the usage of endoscope in endonasal transsphenoidal approach provides excellent visualization and high successful closure rates.

References

- Tabaee A, Anand VK, Cappabianca P, Stamm A, Esposito F, Schwartz TH. Endoscopic management of spontaneous meningoencephalocele of the lateral sphenoid sinus. J Neurosurg 2010;112:1070-7.
- Schick B, Brors D, Prescher A. Sternberg's canal cause of congenital sphenoidal meningocele. Eur Arch Otorhinolaryngol 2000;257:430-2.
- Herman P, Sauvaget E, Guichard JP, Tran Ba Huy P. Intrasphenoidal transsellar encephalocele repaired by endoscopic approach. Ann Otol Rhinol Laryngol 2003;112:890-3.
- Gurston GN, Vijay KA, Saral M, Mehra S, Kacker A, Schwartz TH. Endoscopic endonasal repair of anterior skull base non-traumatic cerebrospinal fluid leaks, meningoceles, and encephaloceles. J Neurosurg 2010;113:961-6.
- Ray BS, Bergland RM. Cerebrospinal fluid fistula: Clinical aspects, techniques of localization, and methods of closure. J Neurosurg 1969;30:399-405.
- Hegazy HM, Carrau RL, Snyderman CH, Kassam A, Zweig J. Transnasal endoscopic repair of cerebrospinal fluid rhinorrhea: A meta-analysis. Laryngoscope 2000;110:1166-72.
- Van Nouhuys JM, Bruyn GW. Nasopharyngeal transsphenoidal encephalocele, craterlike hole in the optic disc and agenesis of the corpus callosum. Pneumoencephalographic visualization in a case. Psychiatr Neurol Neurochir 1964;67:243-58.
- Morley TP, Wortzman G. The importance of the lateral extensions of the sphenoid sinus in post-traumatic cerebrospinal rhinorrhea and meningitis. J Neurosurg 1965;22:326-32.
- 9. Kerr JT, Chu FW, Bayles SW. Cerebrospinal fluid rhinorrhea: Diagnosis and management. Otolaryngol Clin North Am 2005;38:597-611.
- Castelnuovo P, Dallan I, Pistochini A, Battaglia P, Locatelli D, Bignami M. Endonasal endoscopic repair of Sternberg's canal cerebrospinal fluid leaks. Laryngoscope 2007;117:345-9.

How to cite this article: Yildirim AE, Divanlioglu D, Cetinalp NE, Belen AD. Endoscopic endonasal repair of spontaneous sphenoid sinus lateral wall meningocele presenting with cerebrospinal fluid leak. J Neurosci Rural Pract 2014;5:168-70.

Source of Support: Nil. Conflict of Interest: None declared.