Review Article

Magnetic Resonance Imaging Findings in Viral Encephalitis: A Pictorial Essay

Kalaivani Jayaraman, Rajeswaran Rangasami, Anupama Chandrasekharan

NBSTRACT

Department of Radiology and Imaging Sciences, Sri Ramachandra Medical College and Research Institute, Chennai, Tamil Nadu, India

Viral encephalitis by definition is the result of human virus affecting the brain and sparing the meninges. The other nervous system manifestations are meningitis, meningoencephalitis, encephalomyelitis, and encephalomyeloradiculitis. Encephalitis can involve any age group from children to old people. The severity of the disease depends on the viral agent and the host immune system. The patient can present with fever, headache, seizure, neurological deficit, or altered sensorium. Laboratory investigations, imaging, and cerebrospinal fluid analysis are crucial in the diagnosis of encephalitis. Magnetic resonance imaging (MRI) findings may be nonspecific or specific and plays a major role in the diagnosis of encephalitis and predicting the possible cause. This pictorial essay reviews the MRI findings of common types of viral encephalitis.

Keywords: Encephalitis, magnetic resonance imaging, meningoencephalitis, viral encephalitis

INTRODUCTION

 σ iral encephalitis is the result of human virus affecting the central nervous system (CNS). There are two types of encephalitis – primary and secondary. Primary encephalitis is when the virus involves the brain and the spinal cord directly, while secondary encephalitis also called postinfectious encephalitis occurs when infection spreads to brain from another part of the body. The diagnosis is usually obtained based on laboratory investigations. However, imaging plays an important role in early diagnosis and for follow-up. Imaging can show nonspecific findings such as focal or diffuse cerebral altered signal intensity, cerebral edema, diffusion restriction, hemorrhages, necrosis, and enhancement. In some conditions, specific diagnosis can be obtained based on magnetic resonance imaging (MRI) findings. In this pictorial essay, we reviewed the MRI findings of patients with encephalitis referred to our hospital between January 2012 and January 2017 and subsequently proved on serology or cerebrospinal fluid (CSF) tests. The clinical, radiological features, and course are summarized in Table 1.

DISCUSSION

Herpes simplex encephalitis (HSE) Types 1 and 2:

Access this article online				
Quick Response Code:	Website: www.ruralneuropractice.com			
	DOI: 10.4103/jnrp.jnrp_120_18			

HSE is the most common cause of fatal sporadic necrotizing viral encephalitis. The incidence is two cases per million people per year. They are associated with high mortality and morbidity without proper treatment. There are two types described as follows: neonatal HSE and adult type. In adults and older children, HSE commonly involves temporal and frontal lobes and is caused by Type 1 herpes simplex virus (HSV). In neonates, it is commonly caused by Type 2 HSV, being acquired during delivery and there is diffuse brain involvement. CSF and PCR values are usually gold standard for diagnosis; however, MRI findings are considered important for aiding to diagnosis.

Over 95% of the cases of HSE is caused by (HSV)–1. The infection is caused by gaining access through the nasopharyngeal mucosa and reaches brain along the branches of trigeminal nerve. The viral gene remains

Address for correspondence: Dr. Rajeswaran Rangasami, Department of Radiology and Imaging Sciences, Sri Ramachandra Medical College and Research Institute, Chennai - 600 116, Tamil Nadu, India. E-mail: rrajeswaran2000@gmail.com

This is an open access journal, and articles are distributed under the terms of the Creative Commons Attribution-NonCommercial-ShareAlike 4.0 License, which allows others to remix, tweak, and build upon the work non-commercially, as long as appropriate credit is given and the new creations are licensed under the identical terms.

For reprints contact: reprints@medknow.com

How to cite this article: Jayaraman K, Rangasami R, Chandrasekharan A. Magnetic resonance imaging findings in viral encephalitis: A pictorial essay. J Neurosci Rural Pract 2018;9:556-60.



Туре	Clinical findings	Sites	MR findings	Course
HSV-1	Important cause of adult and childhood HSE.	Frontal and temporal lobes, rarely	T2 hyperintensity, restricted diffusion, sometimes	Highly lethal if not treated. Can lead to cystic
	Seizure, altered sensorium, fever	extratemporal	hemorrhages are seen	encephalomalacia
HSV-2	Important cause of neonatal HSE. Seizure, altered sensorium, fever	Diffuse brain involvement	T2 hyperintensity, restricted diffusion. Sometimes hemorrhages are seen	Highly lethal if not treated. Can lead to parenchymal calcification, encephalomalacia
HIV	Neurocognitive impairment, dementia	Periventricular and deep white matter	Diffuse cerebral atrophy. T2 hyperintensities in periventricular and deep white matter	Depends of antiretroviral treatment. Can be lethal
Japanese encephalitis	Fever, headache, neurological deficit, altered sensorium	Thalami commonly involved. Basal ganglia, pons, midbrain, cerebellum are sometimes involved	T2 hyperintensity, restricted diffusion. Sometimes hemorrhages are seen	Only supportive treatment available. Highly lethal in children. Can lead to encephalomalacia
Dengue encephalitis	Fever, headache, altered sensorium	Bilateral thalami, pons, medulla	Hyperintensity on T2WI with areas of restricted diffusion. Sometimes petechial hemorrhages and diffuse cerebral edema may be seen	Only supportive treatment available. Can be lethal due to concomitant multiorgan involvement. Can lead to encephalomalacia
Varicella encephalitis	Can be primary infection or reactivation. Fever, headache, altered sensorium, neurological deficit	Cerebellum, thalami, cerebral cortex, basal ganglia	Hyperintensity on T2WI with areas of restricted diffusion vasculopathy, hemorrhage and necrosis may occur	Supportive treatment. Can lead to encephalomalacia and atrophy
CJD	Myoclonus, rapid progressive dementia, and death	Thalamus, basal ganglia, cerebral cortex	Hyperintensity on T2WI with areas of restricted diffusion	Rapid cerebral atrophy and death
Cytomegalovirus	Most common cause congenital infection. In adults occurs when immunocompromised	Periventricular, cerebral hemispheres	Periventricular calcification, hydrocephalus, microcephaly. Migrational abnormality	Developmental delay, neurological deficit
Rasmussen's	Seizure, sometimes	Unilateral cerebral	Hyperintensity on T2WI	Improves after steroids,
encephalitis	intractable, hemiparesis	hemisphere	in unilateral cerebral hemisphere, restricted diffusion, atrophy	intravenous immunoglobulin or unilateral hemispherectomy
Parechovirus encephalitis	Seizure in neonates	Cerebral white matter, corpus callosum	T2 hyperintensity, restricted diffusion in cerebral white matter	Supportive treatment. Can sometimes lead to encephalomalacia and atrophy

			1 1 0 11 1 1	
Table 1. Summary	z of magnetic resonat	ice imaging and clin	ical findings in various c	ommon viral encephalitis
Table L. Summar	of magnetic resonal	ice maging and em	icai infunizo in variouo c	ommon viral enceptiancis

MR: Magnetic resonance, HSV: Herpes simplex virus, HSE: Herpes simplex encephalitis, HIV: Human immunodeficiency virus, T2WI: T2-weighted images, CJD: Creutzfeldt–Jakob Disease

latent within until any triggering event occurs such as trauma, stress, immune suppression status, or sometimes may occur spontaneously. Patients commonly present with fever, headache, photophobia, generalized weakness, and seizures.^[1] MR imaging shows hypersensitivity involving the cortical and the subcortical regions of bilateral temporal, frontal lobes, and insula on T2-weighted images (WI). There may be associated restricted diffusion, gyral swelling, loss of gray-white matter interface, and mild or no enhancement [Figure 1a-c]. Petechial hemorrhages are usually seen after 48 h. Involvement of extratemporal regions, cingulated gyrus can also be sometimes seen. Atrophy and encephalomalacia of the corresponding regions may occur as sequelae. Early diagnosis and treatment with acyclovir is crucial. Common differential diagnoses to be considered are infarcts and status epilepticus.^[2] Status epileptics present unilaterally and typically involves mainly the cortex. Postictal edema usually is more widespread and predominantly affects the entire hemispheric cortex.^[3]

HSV 2 infection is common in neonates and is due to transplacental transmission or infection from birth canal. It commonly causes diffuse brain edema seen as hyperintensity on T2WI. Associated diffusion restriction and hemorrhages may be also be seen.

<557

Human immunodeficiency virus encephalitis

Human immunodeficiency virus (HIV) is infection that has direct and indirect effect on CNS. HIV initially affects the dendritic cells in the skin and mucosa. It then binds to CD4 receptors in the Langerhans cells, then infects, and destroys the CD4 positive T-cells leading to a burst of viremia which causes a widespread tissue dissemination. The HIV-infected cells can pass across the blood-brain barrier and penetrate the brain.

MRI shows volume loss with widening of the ventricle and sulci. Reduced gray-white matter volume is seen in the medial frontal gyri. White matter is near to normal on T1W Images and shows patchy bilateral symmetrical hyperintensity on T2WI/fluid-attenuated inversion recovery (FLAIR) sequence [Figure 2a-c]. HIV lesions do not usually enhance on contrast or show restricted diffusion.^[4] Differential diagnosis includes progressive multifocal leukoencephalopathy (PML). PML is an opportunistic infection caused by John Cunningham virus. On imaging, PML shows multifocal lesions commonly involving the posterior fossa white matter (more specifically the middle cerebellar peduncle). Solitary lesions tend to present in the subcortical U fibers.^[5]

Japanese encephalitis

The causative virus is spread by a mosquito and the disease is commonly found in the South-Asian population; humans are accidental host in the disease. Patients present with symptoms such as fever, rigors, headache, focal neurological deficit, and sometimes may be fatal. Patients who survive may be left with permanent neurological or psychotic sequelae.

MRI characteristics are T2/FLAIR hyperintensity in bilateral thalami [Figure 3a-c]. Unilateral involvement has also been reported, however, to a far less extent. Other regions of involvement are basal ganglia, substantia nigra, red nucleus, pons, hippocampus, cerebral cortex, and cerebellum. In some patients, hemorrhagic transformation may occur, especially in thalami. There is usually no enhancement following contrast administration.^[6] Differential diagnosis to be considered is HSV encephalitis.

Dengue encephalitis

Dengue is a single-stranded RNA virus belonging to the flavivirus genus. This causes dengue fever and dengue hemorrhagic fever. Although dengue is not clinically a neurotropic virus, dengue encephalitis occurs due to neural infection by the virus. Analysis must be done whenever possible to isolate the virus or the antibody from the serum. Studies show that MRI after serology plays a major role in the diagnosis. MRI

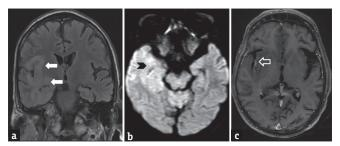

Figure 1: A 40-year-old male patient with herpes simplex virus encephalitis presented with altered sensorium. Fluid-attenuated inversion recovery coronal image (a) shows hyperintensity in the right perisylvian and temporal regions (arrows). Diffusion-weighted imaging image (b) shows restricted diffusion in the right temporal region (arrowhead). Postcontrast T1-weighted images (c) shows mild enhancement in the right temporal cortex (open arrow)

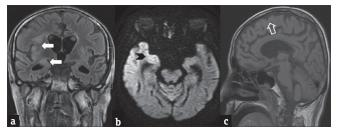

Figure 2: A 34-year-old male patient, positive for human immunodeficiency virus with low CD4 count presented with seizure. Coronal T2 fluid-attenuated inversion recovery image (a) shows hyperintensity in cortex and subcortical white matter of the right temporal region (arrows). Diffusion-weighted imaging (b) shows mild restricted diffusion in the right temporal region (arrowhead). TIW sagittal image (c) shows diffuse cerebral atrophy (open arrow)

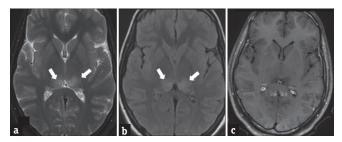

Figure 3: A 15-year-old female patient with Japanese encephalitis presented with bilateral visual disturbances. T2W (a), T2 fluid-attenuated inversion recovery (b) images shows hyperintensity in bilateral posterior thalami (arrows). Postcontrast T1W image (c) shows no contrast enhancement

shows hyperintensity in bilateral thalami and globus pallidus on T2WI. Other sites that may be involved are hippocampus, temporal lobe, and the pons [Figure 4a].^[7] There may be restricted diffusion and variable contrast enhancement [Figure 4b and c].

Varicella zoster encephalitis

The incidence of varicella-zoster has reduced since the introduction of varicella zoster vaccine in 1995. Despite the widespread use of the vaccine, varicella-zoster continues to cause CNS disease. Varicella-zoster encephalitis has a median age of 40–50 years at diagnosis and 30% of the cases are under 15 years. It

is commonly seen in immunocompetent patients.^[8] Symptoms are commonly seen 10 days after chickenpox rash or after varicella vaccination. Meningitis is seen in >50% and encephalitis is seen in 40% of the affected patients.

MRI findings include cerebellitis, mvelitis with hyperintensities T2W/FLAIR seen on sequences. Restriction is usually seen on diffusion-weighted images (DWI). In varicella-zoster vasculopathy with stroke, T2 hyperintensities may be seen in cerebral cortex, basal ganglia, and deep white matter [Figure 5a and b]. Sometimes associated hemorrhages and necrosis may be present [Figure 5c]. Contrast enhancement is patchy and mild in varicella-zoster encephalitis.

Creutzfeldt–Jakob Disease

Prion diseases are a spectrum of neuro-degenerative disease that includes Creutzfeldt–Jakob Disease (CJD), Kuru, Gerstmann-Straussler-Schenker syndrome, and fatal familial insomnia. Out of these, CJD is the most common to affect the humans (90%), caused by proteinaceous infectious particles that are devoid of both DNA and RNA. They are four types of CJD, namely sporadic, familial, iatrogenic and variant. Clinical symptoms include dementia, cerebral atrophy, myoclonic jerks, sensory and psychiatric symptoms, Brownell Oppenheimer variant (cerebellar syndrome), and Heidenhain variant (cortical blindness). CJD affects the

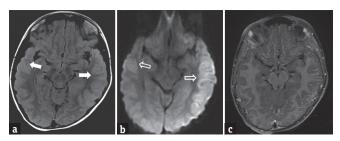

Figure 4: A 6-year-old male child with dengue encephalitis presenting with fever and seizure. Fluid-attenuated inversion recovery image (a) shows hyperintensity in the bilateral temporal regions, better seen on left side (arrows). Diffusion-weighted image (b) shows restricted diffusion (open arrows). Postcontrast T1 image (c) shows no enhancement

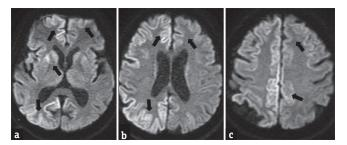

Figure 6: A 65-year-old male with Creutzfeldt–Jakob Disease presenting with progressive weakness of limbs and reduced sensorium. Diffusion-weighted images (a-c) showing restricted diffusion in the right cerebral cortex, basal ganglia and left frontoparietal cortex (arrows). The patient deteriorated over a period of two months

gray matter, more than the white matter. MR imaging shows T2/T2 FLAIR hyperintensities in the basal ganglia, posterior thalamus (Pulvinar sign), posterior medial thalamus (Hockey stick sign), and cerebral cortex [Figure 6a-c].^[9]

Rasmussen's encephalitis

Although it is not part of the acute spectrum discussed, it shows more of a chronic infection picture. It is focal or localized encephalitis that shows clinical symptoms such as epilepsy, hemiparesis, and altered sensorium. Patients affected are between 14 months and 14 years with peak incidence at 6 years of age. Exact etiology of Rasmussen encephalitis is unknown. Viral infection and glutamate toxicity are the two possible etiologies. Although the initial MRI images do not show any finding, with passage of time hypersensitivity on T2W/FLAIR images are noted in the cortical and the subcortical white matter of the affected hemisphere [Figure 7a-c]. Minimal or no enhancement is seen. There may be other areas affected like basal ganglia. Cortical atrophy is noted in late stages.^[10]

Cytomegalovirus encephalitis

Cytomegalovirus is one of the major causes of congenital infection in children. Out of these affected newborns, only 10% develop CNS manifestations. Clinically asymptomatic infants may show normal

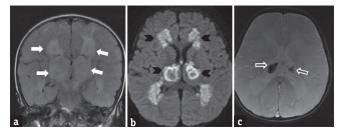

Figure 5: A 2-year-old male child with varicella zoster encephalitis presenting with fever, altered sensorium and later developed prolonged spasticity. Coronal fluid-attenuated inversion recovery (a) image shows hyperintensity in bilateral thalami and periventricular white region (arrows). Diffusion-weighted image (b) shows restricted diffusion (arrowheads). Gradient image (c) shows hemorrhage within bilateral thalami (open arrow)

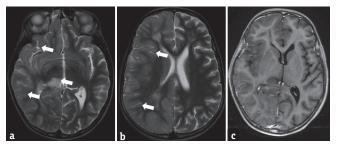

Figure 7: A 9-year-old boy with Rasmussen's encephalitis presented with fever and altered sensorium of 1-month duration. T2-weighted image (a and b) shows hyperintensities in the right thalamus and cerebral cortex (arrows). Postcontrast T1 W (c) image shows no significant enhancement

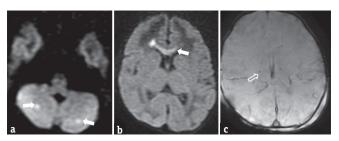

Figure 8: Neonate with cytomegalovirus encephalitis presented with irritable cry and worsening sensorium. Diffusion-weighted images (a and b) show restricted diffusion in the genu of the corpus callosum and bilateral cerebellar hemispheres (arrows). Gradient image (c) shows blooming in bilateral periventricular regions (open arrows), suggesting calcifications

developmental milestones, whereas infants with clinical manifestations such as hepatosplenomegaly, petechiae, and jaundice have worse prognosis. Hearing loss and delayed development are associated long-term risk factors, starting with a general rule that the earlier the presentation, the more grave are the findings.

Imaging findings include microcephaly with ventriculomegaly, white matter volume loss, delayed myelination, and periventricular cysts. The abnormality in the cortex can extend from dysgenesis to lissencephalic pattern. T2/FLAIR images show myelin delay or destruction and white matter volume loss. There may be associated T2 hyperintensities with restricted diffusion [Figure 8a-c]. Periventricular calcifications/cysts with enlarged ventricles may also occur.

Human parechovirus encephalitis

It can manifest in several forms – encephalitis, meningitis, sepsis, respiratory illness, and gastroenteritis. It is an important cause of seizure in the neonatal period. On MRI, T2/FLAIR hyperintensities with restricted diffusion may be seen in the white matter and corpus callosum [Figure 9a-c]. DWI is more sensitive in depicting these findings. Associated petechial hemorrhages may be present.^[11]

CONCLUSION

560

Each of the above-discussed encephalitis has its own typical clinical presentation and MRI characteristics. Knowledge about them helps not only in the diagnosis but also in the management.

Financial support and sponsorship Nil.

Figure 9: A 7-day-old neonate with parechovirus encephalitis presented with seizure and feeding difficulties. Diffusion-weighted images (a-c) showing restricted diffusion in bilateral cerebral white matter and corpus callosum (arrows). The neonate was symptomatically treated and improved

Conflicts of interest

There are no conflicts of interest.

References

- 1. Egdell R, Darren E, Solomon T. Herpes simplex virus encephalitis. BMJ 2012;344:e3630.
- McCabe K, Tyler K, Tanabe J. Diffusion-weighted MRI abnormalities as a clue to the diagnosis of herpes simplex encephalitis. Neurology 2003;61:1015-6.
- Kramer RE, Lüders H, Lesser RP, Weinstein MR, Dinner DS, Morris HH, et al. Transient focal abnormalities of neuroimaging studies during focal status epilepticus. Epilepsia 1987;28:528-32.
- Becker JT, Maruca V, Kingsley LA, Sanders JM, Alger JR, Barker PB, *et al.* Factors affecting brain structure in men with HIV disease in the post-HAART era. Neuroradiology 2012;54:113-21.
- Shah R, Bag AK, Chapman PR, Curé JK. Imaging manifestations of progressive multifocal leukoencephalopathy. Clin Radiol 2010;65:431-9.
- Siu JC, Chan CY, Wong YC, Yuen MK. Magnetic resonance imaging findings of Japanese encephalitis. J Hong Kong Coll Radiol 2004;7:76.
- 7. Varatharaj A. Encephalitis in the clinical spectrum of dengue infection. Neurol India 2010;58:585-91.
- Pahud BA, Glaser CA, Dekker CL, Arvin AM, Schmid DS. Varicella zoster disease of the central nervous system: Epidemiological, clinical, and laboratory features 10 years after the introduction of the varicella vaccine. J Infect Dis 2011;203:316-23.
- Finkenstaedt M, Szudra A, Zerr I, Poser S, Hise JH, Stoebner JM, et al. MR imaging of Creutzfeldt–Jakob disease. Radiology 1996;199:793-8.
- Cece H, Tokay L, Yildiz S, Karakas O, Karakas E, Iscan A, *et al.* Epidemiological findings and clinical and magnetic resonance presentations in subacute sclerosing panencephalitis. J Int Med Res 2011;39:594-602.
- Gupta RK, Soni N, Kumar S, Khandelwal N. Imaging of central nervous system viral diseases. J Magn Reson Imaging 2012;35:477-91.