# Tetraventricular central neurocytoma: A rare presentation with imaging-pathologic correlation

Akin Akakin, Baran Yilmaz, Mustafa Kemal Demir<sup>1</sup>, Ozlem Yapicier<sup>2</sup>, Zafer Orkun Toktas, Turker Kilic

Departments of Neurosurgery, <sup>1</sup>Radiology and <sup>2</sup>Pathology, Bahçeşehir University School of Medicine, Goztepe Medical Park Hospital, Istanbul, Turkey

#### ABSTRACT

Central neurocytoma (CN) is a benign intraventricular neuronal tumor with a favorable prognosis. It accounts approximately 0.25–0.5% of intracranial tumors. In this report, we describe a very rare case of tetraventricular CN with imaging-pathologic correlation, and discuss their atypical features in a location together with treatment options. A 27-year-old man was admitted to the hospital with symptoms of progressive headaches of several months' duration. Magnetic resonance imaging of the brain revealed a well-circumscribed, lobulated intraventricular mass with numerous intratumoral cystlike areas. The mass was located in the enlarged lateral ventricles bilaterally extending to the third and the fourth ventricle. Surgical removal of the 4<sup>th</sup> ventricle component of the tumor was performed. Histomorphological and immunohistochemical findings of the tumor were consistent with CN. After pathological diagnosis, gamma knife surgery was performed. CN may present with atypical features in a location with a usual histopathological findings. To our knowledge, we described the third case of tetraventricular CN, which was partially treated with both surgical resection and radiosurgery.

Key words: Neurocytoma, radiosurgery, surgery, ventricle

## Introduction

Central neurocytoma (CN) is a benign intraventricular neuronal tumor with a favorable prognosis. They are typically seen in young adults and the median age at diagnosis is 34 years with a wide range. It accounts approximately 0.25–0.5% of intracranial tumors.<sup>[1]</sup> CNs are designated as World Health Organization (WHO) Grade II neoplasm, and their preferential localization is the lateral ventricle body.

In this report, we describe a very rare case of tetraventricular CN with imaging-pathologic correlation, and discuss their atypical features in a location together with treatment options.

#### Address for correspondence:

Dr. Baran Yilmaz, Yıldız Mh., 34349 Beşiktaş, İstanbul, Turkey. E-mail: baranylmz@gmail.com

Access this article online	
Quick Response Code:	
exxx Carrier	Website: www.ruralneuropractice.com
	<b>DOI:</b> 10.4103/0976-3147.165415

### Case Report

A 27-year-old man was admitted to the hospital with symptoms of progressive headaches of several months' duration. The patient reported a history of cranial operation following gamma knife surgery for an intraventricular tumor without histopathological diagnosis 4 years prior to the current admission. Magnetic resonance imaging (MRI) of the brain revealed a well-circumscribed, lobulated intraventricular mass with numerous intratumoral cystlike areas. The mass was located in the enlarged lateral ventricles bilaterally extending to the third and the fourth ventricle. The lesion was mixed inhomogeneous signal intensity on T2-weighted and fluid-attenuated inversion recovery MRIs [Figure 1], and unenhanced T1-weighted MRIs [Figure 2a-c]. There was a mild

This is an open access article distributed under the terms of the Creative Commons Attribution-NonCommercial-ShareAlike 3.0 License, which allows others to remix, tweak, and build upon the work non-commercially, as long as the author is credited and the new creations are licensed under the identical terms.

For reprints contact: reprints@medknow.com

How to cite this article: Akakin A, Yilmaz B, Demir MK, Yapicier O, Toktas ZO, Kilic T. Tetraventricular central neurocytoma: A rare presentation with imaging-pathologic correlation. J Neurosci Rural Pract 2015;6:594-7.

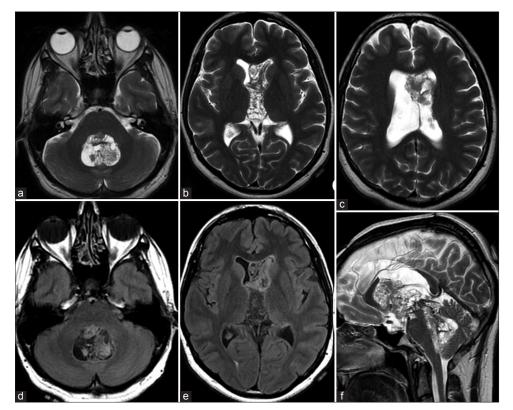

**Figure 1:** Transverse T2-weighted (a-c) and fluid-attenuated inversion recovery (d and e) magnetic resonance images demonstrate well-circumscribed, lobulated tetraventricular mass with inhomogeneous signal intensities. Tetravenricular central neurocytoma is observed on sagittal T2-weighted magnetic resonance (f). There is "bubbly" appearance due to numerous intratumoral cystlike areas

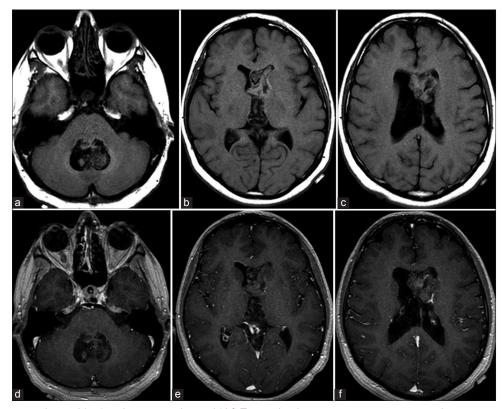

Figure 2: Transverse unenhanced (a-c) and contrast enhanced (d-f) T1-weighted magnetic resonance images demonstrate well-circumscribed, lobulated tetraventricular mass with inhomogeneous signal intensities. There is mild enhancement on contrast-enhanced T1-weighted magnetic resonance images

enhancement on gadolinium-enhanced T1-weighted MRIs [Figure 2d-f]. MRI also revealed partially restricted diffusion that was heterogeneous hyperintense to brain on diffusion-weighted imaging (DWI) and hypointense on corresponding apparent diffusion coefficient (ADC) maps [Figure 3a and b]. Noncontrast computed tomography (CT) scan demonstrated diffuse and diverse calcification of the lesion [Figure 3c]. Preoperative imaging of the other neuraxis was unremarkable.

On the basis of these imaging findings, the patient underwent reoperation via suboccipital craniectomy. Surgical removal of the 4<sup>th</sup> ventricle component of the tumor was performed.

Histopathological examination revealed a neuroepithelial tumor composed of uniform small, round cells in a delicate fibrillary matrix with extensive calcification [Figure 4a]. Capillary-sized blood vessels were seen in a linear arborizing pattern throughout the tumor. Perivascular nucleus-free areas were found in some part of the tumor. Most of the tumor cells showed oligodendroglioma-like features with honey-comb appearance [Figure 4b]. Rare mitotic figures were found in the tumor, but necrosis or vascular endothelial proliferation was not observed. Immunohistochemical staining results showed diffuse positivity of the tumor cells and their processes for synaptophysin [Figure 4c]. No immunoreactivity was seen in the tumor cells for chromogranin A for neurofilament protein or glial fibrillary acidic protein (GFAP). Reactive astrocytes were identified by GFAP-immunoreactive cell processes in the perivascular location. The proliferation index (Ki67) was 4% [Figure 4d]. Histomorphological and immunohistochemical findings of the tumor were consistent with CN.

#### Discussion

Intraventricular tumors may arise from a variety of cells in the region. Most of them are of nonneuronal origin

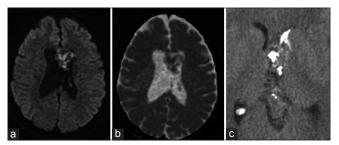

**Figure 3:** The tumor is heterogeneous hyperintense to brain on diffusion-weighted imaging (a) and hypointense on corresponding apparent diffusion coefficient map (b) consistent with partially restricted diffusion. Transverse computed tomography scan demonstrates (c) diffuse and diverse calcification of the lesion

such as oligodendroglioma, ependymoma, meningioma, choroid plexus papilloma, and giant cell astrocytoma. However, intraventricular primary neuronal tumors are considered to be rare. CNs were first defined by Hassoun *et al.* in 1982. They described two cases of primary calcified intraventricular tumors with features of neuronal differentiation.<sup>[2]</sup> The term CN is reserved for neurocytomas that occur in the ventricular system. Similar neoplasms may locate outside the ventricular system, and the WHO 2007 designated the term "extravenricular neurocytoma" for them as a variant of CN.

Although neurocytoma cells most commonly originate from remnants of the subependymal plate or from nuclei of gray matter in the septum pellucidum and lateral ventricle, the exact origin of these tumors remains unclear. The results of cell-culture investigations suggest they arise from bipotential progenitor cells that are capable of both neuronal and glial differentiation.<sup>[3]</sup>

CNs typically occur in the lateral ventricle with or without extension into the third ventricle.<sup>[4]</sup> Approximately fifty percent of CNs is located in the anterior portion of a lateral ventricle around foramen of Monro, 15% in both lateral and 3<sup>rd</sup> ventricles, and 15% are bilateral.<sup>[5]</sup> Rare locations of CNs have also been reported including the temporal horn of lateral ventricle, 3<sup>rd</sup> ventricle in isolation, 4<sup>th</sup> ventricle in isolation, and 3<sup>rd</sup> and 4<sup>th</sup> ventricles with aqueduct involvement.<sup>[6-9]</sup> Tetraventricular involvement of the disease is extremely rare and to our knowledge only two cases were reported in the literature.<sup>[10,11]</sup> This is the third tetraventricular CN case with classical neuroimaging and histopathological findings including

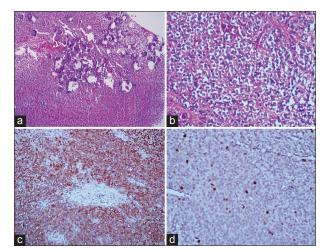

**Figure 4:** Photomicrographs of the biopsy specimen. (a) H and E, ×100. Significant calcification within the tumor composed of small and round darkly stained nuclei. (b) H and E, ×400. Round to oval tumor cells having central nuclei with a moderate amount of clear cytoplasm. (c) Synaptophysin, ×200. Immunoreactivity for synaptophysin of tumor cells. (d) Ki67, ×400. Ki67 immunopositive tumor cells

DWI. On DWI sequence, the tumor shows heterogeneous high signal intensity to the brain with a corresponding low ADC value consisted with restricted diffusion.<sup>[12]</sup>

On MRI, CN appears as a heterogeneous well-circumscribed, lobulated mass isointense or slightly hypointense to gray matter on T1-weighted images and hyperintense on T2-weighted images. Patients with larger tumors may have a "bubbly" appearance due to the presence of multiple cysts like areas. On CT, these tumors are usually hyperattenuating compared to white matter. Calcification is seen in over half of cases, usually diffuse and diverse in nature and readily detected on CT scan. Although varying degrees of contrast material enhancement in CN have been reported, moderate to strong heterogeneous enhancement is usually seen on imaging studies. Prominent flow voids, increased T2 signal intensity in the adjacent periventricular white matter and intratumoral hemorrhage may also be seen. Hydrocephalus is a common finding.<sup>[1,5]</sup>

Recent MR spectroscopy studies have revealed the presence of glycine and alanine with increased choline, glutamate, and glutamine complex in CNs, which is probably a reflection of brain damage or a disturbance of neurotransmitting mechanisms. The classic neuro-imaging findings and the presence of a characteristic peak in the spectrum at 3.55 ppm from an elevation of glycine associated with appropriate clinical setting may differentiate CNs from other intraventricular neoplasms.<sup>[1,5,12]</sup>

Although multi-modality treatments have been offered for CNs, surgery is the primary option for the treatment. The main aims of surgery are to establish the CSF pathway, determine the histological diagnosis and accomplish maximal surgical resection with minimum risk of neurological impairment. A transcortical-transventricular and transcallosal-transventricular routes are the most common surgical approaches for unilaterally located tumors in the anterior part of lateral ventricles. An interhemispheric-transcallosal-transventricular approach may become necessary for the bilateral tumors or in the cases which extend to the third ventricle. In our case, as the complete resection of the tumor seemed to be impossible, we preferred to operate the 4th ventricle component of the tumor to confirm the histopathological diagnosis with minimum risk of neurological impairment.

Fractionated radiotherapy and stereotactic radiosurgery can be considered for residual tumors, especially those with anaplastic features.<sup>[4,13]</sup> However, we avoided using the fractionated radiotherapy due to its risks in a benign tumor in the presented young man since the radiotherapy field was too large. Instead of the radiotherapy choice, gamma knife surgery was preferred, since the tumor control rate following gamma knife surgery is high, and the risk-benefit relationship compares favorably to that following radiotherapy of CN, even when low prescribed doses are used.<sup>[14]</sup> The patient is still in the follow-up period with serial MRI scans.

## Conclusion

CNs may present with atypical features in a location with a usual histopathological findings. To our knowledge, we described the third case of tetraventricular CN, which was partially treated with both surgical resection and radiosurgery.

# Financial support and sponsorship

Nil.

#### **Conflicts of interest**

There are no conflicts of interest.

## References

- Smith AB, Smirniotopoulos JG, Horkanyne-Szakaly I. From the radiologic pathology archives: Intraventricular neoplasms: Radiologic-pathologic correlation. Radiographics 2013;33:21-43.
- Hassoun J, Gambarelli D, Grisoli F, Pellet W, Salamon G, Pellissier JF, et al. Central neurocytoma. An electron-microscopic study of two cases. Acta Neuropathol 1982;56:151-6.
- Figarella-Branger D, Soylemezoglu F, Kleihues P, Hassoun J. Central neurocytoma. In: Kleihues P, Cavenee WK, editors. Pathology and Genetics of Tumours of the Nervous System. Lyon, France: IARC; 2000. p. 107-9.
- Chen H, Zhou R, Liu J, Tang J. Central neurocytoma. J Clin Neurosci 2012;19:849-53.
- Ramsahye H, He H, Feng X, Li S, Xiong J. Central neurocytoma: Radiological and clinico-pathological findings in 18 patients and one additional MRS case. J Neuroradiol 2013;40:101-11.
- Iannelli A, Pieracci N. Tumors in the temporal horn of the lateral ventricle as a cause of epilepsy. J Child Neurol 2008;23:315-20.
- Jain D, Roy S, Chopra S. Atypical central neurocytoma of fourth ventricle with hemorrhagic complication during surgery in a child. Clin Neurol Neurosurg 2012;114:182-4.
- Javedan SP, Manwaring K, Smith KA. Treatment of posterior third ventricular central neurocytoma with endoscopic biopsy, endoscopic third ventriculostomy and stereotactic radiosurgery. Minim Invasive Neurosurg 2003;46:165-8.
- Wong J, Teo C, Kwok B. Central neurocytoma in third and fourth ventricles with aqueductal involvement. Br J Neurosurg 2006;20:57-62.
- Roche PH, Malca S, Gambarelli D, Pellet W. Giant central neurocytoma with tetraventricular and extra-axial extension. Case report. Acta Neurochir (Wien) 1995;133:95-100.
- Yasargil MG, von Ammon K, von Deimling A, Valavanis A, Wichmann W, Wiestler OD. Central neurocytoma: Histopathological variants and therapeutic approaches. J Neurosurg 1992;76:32-7.
- Tlili-Graiess K, Mama N, Arifa N, Kadri K, Hasni I, Krifa H, et al. Diffusion weighted MR imaging and proton MR spectroscopy findings of central neurocytoma with pathological correlation. J Neuroradiol 2014;41:243-50.
- Kim JW, Kim DG, Kim IK, Kim YH, Choi SH, Han JH, et al. Central neurocytoma: Long-term outcomes of multimodal treatments and management strategies based on 30 years' experience in a single institute. Neurosurgery 2013;72:407-13.
- Genc A, Bozkurt SU, Karabagli P, Seker A, Bayri Y, Konya D, et al. Gamma knife radiosurgery for cranial neurocytomas. J Neurooncol 2011;105:647-57.