# Headache in a 27-year-old man: Bilateral serous retinal detachment

Gholamhossein Yaghoubi, Behrouz Heydari, Mohammad Ali Yaghoobi<sup>1</sup>

Department of Ophthalmology, Valiaser Hospital, Ghafari St, Birgand, Southern Khorassan, <sup>1</sup>Department of Internal Medicine, Mashad Medical University, Emmam Reza Hospital Razavi Khorassan, Iran

#### ABSTRACT

A 27-year-old man with a complaint of headache, tinnitus, and visual obscuration presented to a neurologist. Neurologic evaluations, including MRI and CT scan, were within normal limit. The prescribed medicines were propranolol, sumatriptin, valproate sodium, and dexamethasone. Ophthalmic examination was associated with reduction of visual acuity of eyes, bilateral uveitis, and serous retinal detachment. The most probable diagnosis was Vogt–Koyanagi–Harada (VKH) disease. Prescribing high-dose oral steroid and acetazolamide-improved systemic and ocular symptoms. Although HLAB5 is positive in Behçet disease, it also may be seen in VKH.

Key words: HLA-type, retinal finding, Vogt-Koyanagi-Harada

### Introduction

There is a broad spectrum in the differential diagnosis of serous retinal detachment (SRD), particularly when it is bilateral and a history of ocular trauma is lacking.<sup>[1]</sup> Serous retinal detachment is common in chronic central serous chorioretinopathy (CSCR), posterior scleritis, rhegmatogenous retinal detachment with uveal detachment, multifocal choroiditis, uveal melanoma, metastatic tumor, severe hypertensive choroidopathy, Vogt–Koyanagi–Harada disease, and systemic diseases (myxedema, multiple myeloma).<sup>[2]</sup>

Behçet disease is chronic-relapsing with multisystemic inflammatory disorders that are characterized by obliterative vasculitis.<sup>[3]</sup>The major diagnostic criteria were the acute onset of diffuse uveitis in both eyes involving exudative retinal detachment, iridocyclitis, and/or papillary edema and the irritative signs of meningitis. The early ocular change of the disease was

Access this article online	
Quick Response Code:	Website: www.ruralneuropractice.com
	<b>DOI:</b> 10.4103/0976-3147.80109

confirmed by fluoroscein angiography.<sup>[4]</sup> Anterior uveitis and occlusive retinal vasculitis with or without retinitis are characteristic of Behçet disease. Rhegmatogenous retinal detachment has been reported. An unspecified type of retinal detachment was observed subsequent to severe necrotizing retinitis.<sup>[5]</sup>

Very rare cases indicate signs of bilateral SRD, such as Anemic retinopathy secondary to gall bladder cancer, carotid cavernous fistulas, dilated cardiomyopathy, multiple sclerosis, and Waldenström macroglobulinemia.<sup>[6-10]</sup>

#### **Case Report**

A healthy 27-year-old smoker man complaining about prodrome clinical findings, such as severe headache, tinnitus, nausea, and nuchal rigidity for the previous 1 month. He consulted a neurologist; a diagnosis of migranious attack was made and medicine was prescribed accordingly without any relief. He subsequently developed ophthalmic symptom, including red eyes, photophobia, and visual blurring. He has an unremarkable medical and ocular history prior to his complaints. He was not on any systemic medications and had no surgeries in the past. At presentation eyes were red, best corrected visual acuities were 20/100 and 20/200

#### Address for correspondence:

Dr. Gholamhossein Yaghoubi, Department of Ophthalmology, Valiaser Hospital, Ghafari St, Birgand, Southern Khorassan, Iran. E-mail: Yaqubig@yahoo.com

OD and OS, respectively. Pupils were normal and reactive to light without an RAPD. There was nongranulomatous uveitis and anterior segment examination revealed 2+ of anterior chamber reaction without any other abnormal findings in anterior segmen.

Funduscopic examination showed bilateral 2+ vitritis accompanying with posterior pole and peripheral SRDs [Figure 1]. The fluorescein angiography showed leakage on papilla more prominent in the right eye and uniform hyperautofluorescence in the retina mixed with hypoautofluorescence in the areas of SRD contributed to the diagnosis of VKH [Figures 2 and 3]. The patient had 3 weeks history of severe headache that did not improve in spite of prescription of propranolol, sumatriptin, valproat sodium, and dexamethason by neurologist. The MRI and CT-scan were within normal limit in neurological evaluations. Laboratory evaluations, including complit blood count, blood chemistries, syphilis serology, antinuclear antibody, angiotensin converting enzym, and purified protein drivative were negative. The patient refused lumbar puncture. He was thought to have presumed VKH in the acute stage with classic intraocular findings thereafter. After ruling out infectious causes that could account for the clinical presentation, the patient was started on 60 mg of prednisone and topical prednisolone 4 times a day. The day after beginning the medicine, his headache was not relieved but his vision was improved; 250 mg oral acetazolamide was also added to medicine once every 6 h. The day after taking acetazolamide the headache relieved and 2 weeks after medical treatment, visual acuities were 20/20 in the both eyes, anterior chamber was quiet and serous detachments were resolved. The steroid was slowly tapered after resolution of the ocular inflammation but 5 mg of prednisolon was continued for 16 months of follow-up without the appearance of any integumentary findings.

#### Discussion

Based on the ophthalmic and systemic manifestations, we present a case of bilateral SRD as a presenting sign of Vogt–Koyanagi–Harada's disease in a HLAB5-positive man. Various investigators have used the criteria proposed by Sugiura, the American Uveitis Society as well as the revised diagnostic criteria proposed by the First VKH International Workshop Group. These 3 sets of criteria share several clinical features that are considered to be essential for establishing the diagnosis of VKH.<sup>[1,11]</sup> This disease can be associated with panuveitis as an ocular sign, and can be accompanied by meningismus, auditory findings without integumentary problems.

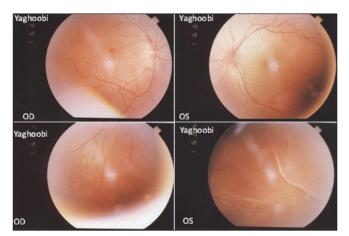

Figure 1: Serous retinal detachment right and left eye

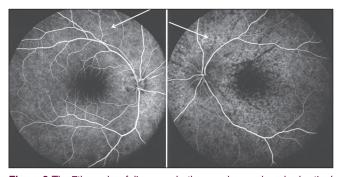

Figure 2: The 7th weeks of diseases, both eyes show reduced subretinal accumulation of fluorescein with certain multifocal hyperfluorescent dots (white arrow).

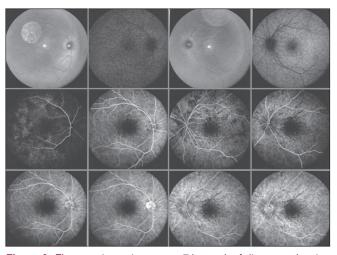

Figure 3: Fluorescein angiogram on 7th week of diseases showing reduced of bilateral optic disc and retinal detachment and uniform hyperautofluorescence in the macula mixed with hypoautofluorescence in the areas of serous retinal detachment

There are genetic factors implicated as one of the pathogenetic signs of VKH and Behçet diseases. As described by Horie *et al*, certain patients have risk alleles, such as human leukocyte antigen (HLA)-B51 and DR4, but others do not. They report a sister case sharing the

same HLA haplotypes but, while the elder sister became ill with Behçet disease the younger was affected with VKH disease.<sup>[12]</sup>

The present case also showed the positive HLAB5 in VKH disease supporting the risk alleles, such as human leukocyte antigen, in certain diseases. Hashida *et al* reported a case of VKH subsequently to recurrent of malignant lymphoma, they suggested an association between soluble interleukin-2 receptor levels and disease activity in VKH and malignant lymphoma, which provides additional evidence providing that VKH can be induced by immune disorders caused by high sIL-2R levels in ML.<sup>[13]</sup>

Vrabechas reported the importance of differential diagnosis between Behçet exudative retinal detachment and other posterior uveitis. He has concluded to consider VKH diseases well, especially if it is recurrent or associated with hemorrhagic retinal vasculitis. He suggested that ocular inflammation often is not the presenting manifestation of Behcet disease and the human leukocyte antigen testing may support the diagnosis.<sup>[5]</sup> This report provides some insight into the pathogenesis of VKH disease, however the lack of echography findings, optical coherent tomography, and cerebrospinal fluid evaluation are limitations of this report. A study about immunity by Yah et al also explains the role of clinical course in the patient and fine balance between tumor-specific immunity and loss of self-tolerance. They define the ocular and systemic autoimmune sequels resembling VKH, which may develop after successful melanoma immunotherapy.<sup>[14]</sup>

This case had an interesting clinical presentation in a HLAB5-positive patient without appearing any integumentary findings, but responded well to a combination of oral steroid and acetazolamide against intractable headache. During 16 months of follow-up the patient did not have any recurrences or ocular and systemic complications.

## References

- McGehee BE, Chaljub G, Shah RK, Oto A, Camacho AC, Tang RA, Bilateral retinal detachment in a patient with Vogt-Koyanagi-Harada syndrome. Emerg Radiol 2005;11:366-71.
- Elagouz M, Stanescu-Segall D, Jackson TL. Uveal Effusion Syndrome. Surv Ophthalmol 2010;55:134-45.
- Sonmez PA, Atmaca LS, Aydintug OT. Update on ocular Behçet's disease. Expert Rev Ophthalmology 2007:2;957-79.
- Hayasaka S, Okabe H, Takahashi J. Systemic corticosteroid treatment in Vogt-Koyanagi-Harada disease. Graefes Arch Clin Exp Ophthalmol 1982;218:9-13.
- Vrabec TR. Exudative Retinal Detachment in Behçet Disease. Arch Ophthalmol 2001;119:1383-6.
- Kunikata H, Udono T, Nishikawa S, Tama M. Bilateral serous macular detachment in a patient with anaemic retinopathy secondary to gall bladder cancer. Br J Ophthalmol 2002;86:1456-7.
- Choi HY, Newman NJ, Biousse V, Hill DC, Costarides AP. Serous retinal detachment following carotid-cavernous fistula. Br J Ophthalmol 2006;90;1440.
- Goodship DJ, Sullivan JO, Chinnery PF, Ryan AK, Ziakas N, Hall CM et al. Dilated cardiomyopathy, sudden cardiac death, hypoplastic discs, and retinal detachment: A new autosomal dominant syndrome. J Med Genet 2002;39:221-3.
- 9. Harsum S, Clark C, Fison P. Retinal detachment diagnosed by magnetic resonance imaging. Emerg Med J 2009;26:304.
- Quhill F, Khan I, Rashid A. Bilateral serous macular detachments in Waldenström's macroglobulinaemia. Postgrad Med J 2009;85:382.
- Rao NA, Sukavatcharin S, Tsai JH. Vogt–Koyanagi–Harada disease diagnostic criteria. Int Ophthalmol 2007:27:195-9.
- Horie Y, Namba K, Kitaichi N, Ohno S. Sister cases of Behçet's disease and Vogt–Koyanagi–Harada disease. Br J Ophthalmol 2008;92:433-4.
- Hashida N, Kanayama S, Kawasaki A, Ogawa K. A Case of Vogt-Koyanagi-Harada Disease Associated with Malignant Lymphoma. JJO 2005;49:253-6.
- Yeh S, Karne NK, Kerkar SP, Heller CK, Palmer DC, Johnson LA, et al. Ocular and Systemic Autoimmunity after Successful Tumor-Infiltrating Lymphocyte Immunotherapy for Recurrent Metastatic Melanoma, Ophthalmology 2009;116:981-9.

Source of Support: Nil, Conflict of Interest: None declared.

Announcement

Android App



A free application to browse and search the journal's content is now available for Android based mobiles and devices. The application provides "Table of Contents" of the latest issues, which are stored on the device for future offline browsing. Internet connection is required to access the back issues and search facility. The application is compatible with all the versions of Android. The application can be downloaded from https://market.android.com/details?id=comm.app.medknow. For suggestions and comments do write back to us.