#### **Review Article**

### Psychiatric Presentations Heralding Hashimoto's Encephalopathy: A Systematic Review and Analysis of Cases Reported in Literature

Vikas Menon, Karthick Subramanian, Jaiganesh Selvapandian Thamizh

Department of Psychiatry, Jawaharlal Institute of Postgraduate Medical Education and Research, Puducherry, India

BSTRAC

Hashimoto's encephalopathy (HE) may often present initially with psychiatric symptoms. These presentations are often variable in clinical aspects, and there has been no systematic analysis of the numerous psychiatric presentations heralding an eventual diagnosis of HE which will guide clinicians to make a correct diagnosis of HE. This systematic review was done to analyze the demographic characteristics, symptom typology, and clinical and treatment variables associated with such forerunner presentations. Electronic databases such as PubMed, ScienceDirect, and Google Scholar databases were searched to identify potential case reports that described initial psychiatric presentations of HE in English language peer-reviewed journals. The generated articles were evaluated and relevant data were extracted using a structured tool. We identified a total of forty articles that described 46 cases. More than half of the total samples (54.4%) were above the age of 50 years at presentation. The most common psychiatric diagnosis heralding HE was acute psychosis (26.1%) followed by depressive disorders (23.9%). Dementia (10.9%) and schizophrenia (2.2%) were uncommon presentations. Antithyroid peroxidase antibodies were elevated in all patients but not antithyroglobulin antibodies. Preexisting hypothyroidism was absent in majority of cases (60.9%). Steroid doses initiated were 500-1000 mg of intravenous methylprednisolone for majority (52.1%) of patients while oral steroid maintenance was required for a significant minority (39.1%). Psychiatric manifestations of HE may be heterogeneous and require a high index of clinical suspicion, especially in older adults. A range of clinical and treatment variables may assist clinicians in making a faster diagnosis and instituting prompt and effective management.

**KEYWORDS:** Acute psychosis, Hashimoto's disease, Hashimoto's encephalopathy, Hashimoto's thyroiditis, psychiatry

#### Introduction

Ashimoto's encephalopathy (HE), known eponymously as steroid-responsive encephalopathy associated with autoimmune thyroiditis, is an uncommon, poorly understood, and often misdiagnosed neuropsychiatric condition. The term, first used by Shaw *et al.* in 1991, broadly subsumes patients who present with varied signs of encephalopathy coupled with elevated levels of thyroid antibodies and good, often dramatic, response to corticosteroid therapy. The first probable case of Hashimoto's disease manifesting with tremors, change in consciousness, cognition and stroke-like episodes was described by Brain *et al.* in 1966 and since then many reports have emerged that highlight the protean neuropsychiatric manifestations of this intriguing condition. [4-6]

The pathogenesis of the condition remains poorly understood. Specifically, it has been observed that while nearly all patients with HE demonstrate elevated levels of antithyroid antibodies, [7,8] a causal or linear relationship between antibody titers and HE has not been established. Other factors

Access this article online

Quick Response Code:

Website:

www.ruralneuropractice.com

DOI:

10.4103/jnrp.jnrp\_440\_16

thought to play a crucial role in pathogenesis of HE include impairments in cerebral perfusion and metabolism owing to diffuse vasculitis and/or disseminated encephalomyelitis.<sup>[9,10]</sup> This, in turn, gives rise to broad spectrum of multifocal deficits that are difficult to capture through rigid diagnostic criteria. Fortunately, there are no such challenges on the treatment side as the condition traditionally responds well to steroid therapy.<sup>[4]</sup> Early recognition of the syndrome remains an important unmet need in HE. Currently, there are no recognized or universally accepted criteria to aid clinicians in making a diagnosis of HE.

In such a scenario, physicians have to rely on clinical observations in the form of case reports/series/analytical

Address for correspondence: Dr. Vikas Menon, Department of Psychiatry, Jawaharlal Institute of Postgraduate Medical Education and Research, Puducherry - 605 006, India. E-mail: drvmenon@gmail.com

This is an open access article distributed under the terms of the Creative Commons Attribution-NonCommercial-ShareAlike 3.0 License, which allows others to remix, tweak, and build upon the work non-commercially, as long as the author is credited and the new creations are licensed under the identical terms.

For reprints contact: reprints@medknow.com

**How to cite this article:** Menon V, Subramanian K, Thamizh JS. Psychiatric presentations heralding Hashimoto's encephalopathy: A systematic review and analysis of cases reported in literature. J Neurosci Rural Pract 2017;8:261-7.

synthesis of cases reported in literature to delineate common presentations of this condition. Psychiatric presentations constitute a significant proportion of HE.[11] Although many cases of HE with initial psychiatric presentation have been reported in literature, they vary in their demographic, clinical, and treatment characteristics. We could not identify any systematic review that summarizes the evidence in this regard. To bridge this knowledge gap, we undertook the present review with the objective of examining the demographic, clinical, and treatment-related factors of HE cases reported in literature, focusing on those reports where psychiatric manifestations have heralded the eventual diagnosis of HE.

# MATERIALS AND METHODS Search strategy and study selection

Electronic searches of PubMed, ScienceDirect, and Google Scholar databases were carried out with the aim of identifying published case reports describing preliminary psychiatric presentations of HE. The search was done using the following subject headings or free text terms: HE, Hashimoto's thyroiditis, Hashimoto's disease, steroid responsive encephalopathy, hypothyroidism, and autoimmune thyroiditis. The searches were carried out in July 2016 and were independently performed by the two authors who were both qualified psychiatrists (Vikas Menon and Jaiganesh Selvapandian Thamizh). The search filter of "case report" was not used as many case reports are increasingly being published as letters to the editor. The search results of the two authors were compared and after weeding out duplicate articles, a consolidated list of abstracts was drawn up. Next, a supplemental Google search using random combinations of the above terms was done to further screen the available literature. Cross-references of selected papers were also screened to identify relevant articles. The search was restricted to articles in the English language without any restriction on the date of publication. We included reports that described pure psychiatric or mixed presentations (e.g., psychiatric and neurologic) of HE as the latter presentations may often come first to a psychiatrist. Any disagreement was sorted out through mutual discussion and consensus. We did not include unpublished material or those not available in peer-reviewed journals (e.g., conference presentations) as they were not readily accessible. We did not contact authors for further information and relied solely on electronic material available. Comprehensive hand-searches of the physical library were not carried out as part of the present review.

#### **Data extraction**

The full texts of the relevant articles were used to extract information about relevant demographic variables such as age, gender, and country of residence. Clinical and treatment related information such as typology of psychiatric manifestation (affective illness/psychotic illness etc.), levels of antithyroid antibodies, duration of hypothyroidism (if diagnosed earlier), adequacy of replacement therapy, name and dosages of psychopharmacologic agents, any special treatments

used such as electroconvulsive therapy, dose of corticosteroid employed, and time course of response was also gathered. Data extraction was done by two of the authors (Vikas Menon and Karthick Subramanian).

#### Data analysis

Descriptive analysis was used to depict the data collected. Demographic and clinical variables were expressed as simple frequencies and percentages. We focused on the summary numbers in each category. Inferential statistics were not required. As the review included only individual case reports, we could not calculate effect sizes. For the same reason, we also did not assess the quality of data collected.

#### RESULTS

The flowchart depicting the results of the literature search is shown in Figure 1. The majority (n=27, 67.5%) of the case reports/series were published after  $2010^{[12\cdot38]}$  perhaps indicating an increased awareness of the protean manifestations of HE. After following the inclusion and exclusion criteria and removing duplicates, a total of forty articles describing 46 cases were identified. These reports varyingly described one,  $^{[12,14,15,17\cdot31,33\cdot36,38-49]}$  two,  $^{[32,37,50]}$  or a maximum of three cases.  $^{[13,16]}$  Table 1 summarizes the age and gender distribution of the cases included for review. The age range of the sample was 14-84 years. The mean age was 50.3 ( $\pm19.1$ ) years. More than a third of the sample (n=16, 34.8%) was above 60 years of age at index presentation. Only nine of the reported cases (19.15%) described male patients with psychiatric presentations of HE.  $^{[13,16,21,25,27,31,34,39,48]}$ 

The diagnostic typology of the index presentation is depicted in Table 2. The most common psychiatric presentation heralding HE was acute psychosis (26.1%),[16,17,21,22,25,26,28,38,39,44,45,48] followed by depressive disorder (23.9%),[12,13,15,16,19,31,34,35,37,47,50] bipolar disorder (15.2%),[13,14,29,30,40,43,50] dementia (10.9%),[18,27,37,41,46] and acute encephalopathy (10.9%). [13,16,32,49] A diagnosis of schizophrenia was made in one case. [42] Five reports described patients with paroxysmal nocturnal amnesia, [33] mixed anxiety-depression, [36] vitamin B12-related neuroanemic syndrome, [24] generalized anxiety disorder, [20] and conversion disorder, [23] respectively.

The relevant clinical and treatment variables are summarized in Table 3. The majority of the sample (n = 28,60.9%) had not been  $diagnosed \ with \ hypothyroidism. ^{[12-14,16,17,19,20,25-28,32,34,36,39,41-43,46-50]}$ In four cases, the antithyroglobulin (TG) titer was within normal limits.[32,40,49,50] but wherever the antithyroperoxidase (TPO) titer was available, it was noted to be elevated. Overall, the mean anti-TPO titers were also much higher than anti-TG titers. The steroid dose (intravenous methylprednisolone) initiated were above 500 mg for more than half the cases (n = 24.52.1%). [12-14,16,17,19,21-24,27,28,31-33,42,45,47,49,50] Further, a significant minority of cases required oral maintenance steroid regimens (n = 18.39.1%) followed by gradual tapering. [12,15,18,19,23,24,26,28,31,33,34,38,45-47,49,50] Most patients (n = 32.69.6%) required a few weeks to months for complete response. In one case, the authors have reported that it

Others

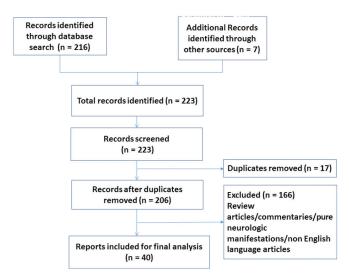

Figure 1: Flowchart for literature search

required 3 years of steroid maintenance therapy to induce clinical response.<sup>[16]</sup>

The electroencephalographic findings showed a normal record in nine patients (19.6%)[17,19,20,23,35,37,46,47] while the most common abnormality noted was an intermittent or diffuse background slowing mostly in the frontal and temporal leads with or without bursts of sharp wave discharge (n = 25.54.3%). [12-14,16,18,20,24,26-28,32-34,36,39,41-45,49,50] Magnetic resonance imaging (MRI) returned normal study in 26 patients (56.5%). [14,15,16,17,20,21,23-28,31,32,36-39,41-44,46,48,50] Of the others whose imaging data were available, the single most common abnormality reported were nonspecific white matter hyperintense lesions (n = 9.19.6%).[12,13,19,32,35,47,49] Functional neuroimaging imaging data (single photon emission computed tomography [SPECT]) were available for seven cases and while one of them was within normal limits, [26] the others demonstrated global cerebral hypoperfusion as well as perfusion asymmetry.[15,40,41,45,47,48] Cerebrospinal fluid analysis (CSF) results were available for 28 out of the 46 cases. The most common anomaly reported in CSF was elevated proteins indicating a disturbance in the blood brain barrier (n = 15, 32.6%).[12,13,16,18,19,27,32,36,41,46,49,50] While five cases tested positive for antithyroid antibodies in CSF,[14,20,23,31,37] one report identified no antithyroid antibodies when specifically tested for it.[32] CSF analysis was normal in eight patients. [22,26,28,38,43-45,47] In four cases, where a detailed analysis of antibody profile, including antinuclear antibodies, anti-double-stranded DNA, anti-Sjogren syndrome-related antigen A and B and anticardiolipin antibodies was done, all the tested antibodies were found to be within normal limits.[23,31,32,46] High serum levels of IgG were found in one patient[31] while two patients tested positive for antimicrosomal antibodies, respectively.[18,44]

#### **DISCUSSION**

The majority of the reported cases in the present systematic review involved females and aged above 50 years. This evidence converges with extant literature that shows a female

Table 1: Demographic characteristics of included cases (n=46)

Variable	n (%)
Age (years)	
<20	5 (10.9)
21-30	3 (6.5)
31-40	3 (6.5)
41-50	10 (21.7)
51-60	9 (19.6)
>60	16 (34.8)
Gender	
Male	9 (19.6)
Female	37 (80.4)

Table 2: Diagnostic typology of index presentation (n=46)Psychiatric diagnosisn (%)Acute psychosis12 (26.1)Depressive disorder11 (23.9)Bipolar disorder7 (15.2)Dementia5 (10.9)Acute encephalopathy5 (10.9)Schizophrenia1 (2.2)

Table 3: Clinical and treatment variables (n=46)	
Variable	Mean (SD) or <i>n</i> (%)
Already diagnosed with hypothyroidism <sup>†</sup>	
Yes	17 (37.0)
No	28 (60.9)
Anti-TPO titer#	2988.6±50.2
Anti-TG titer*	789.67±22.2
Steroid dose initiated (mg)	
≥1000	18 (39.1)
500	6 (13.0)
≤200	8 (17.4)
Not mentioned	15 (32.6)
Steroid dose maintained§ (mg)	
40-60	18 (39.1)
No maintenance given	21 (45.7)
Time taken to respond to steroids <sup>‡</sup>	
Less than a week	5 (10.9)
Few weeks to months	32 (69.6)
Electroencephalography findings	
Normal study	9 (19.6)
Diffuse cortical dysfunction	3 (6.5)
Intermittent/diffuse slowing	25 (54.3)
Missing/not done	7 (15.2)
Non-specific changes	1 (2.2)
Increased fast wave activity	1 (2.2)

Data not available for †1, #7, \*19, \$8 and ‡10 cases. TPO: Thyroperoxidase, TG: Thyroglobulin, SD: Standard deviation

preponderance in HE with a male to female ratio of around 1:5. This gender difference has been explained based on sex

5 (10.9)

differences in immune response, reproductive ability, sex hormones, and epigenetic factors. [51,52] Although the mean age of onset of HE has been noted to be approximately 45–55 years, [53] the advanced age of HE presentation noted here may indicate a missed diagnosis earlier. Hence, it is advisable to keep a high index of suspicion for HE for any patient having atypical age of onset of psychiatric symptoms.

Index psychiatric presentations of HE varied widely in the reviewed cases. Acute psychotic presentations dominated the forerunning psychiatric presentations of HE followed closely by depressive disorders and together they constituted half of the psychiatric diagnoses made at index presentation. Although prior reviews exclusively focusing on psychiatric presentations are not available, hallucinations and psychotic symptoms have been noted to be among the most common neuropsychiatric manifestations of HE. [6] Broadly, two subtypes of HE has been proposed based on presenting signs: an acute onset subtype characterized mainly by repeated episodes of stroke, seizures, and psychosis or a more indolent variety characterized by depressive features, cognitive impairment, deficits in sensorium and neurological manifestations such as tremors and myoclonus among others.[53,54] Psychiatric symptoms are common for both these subtypes, and therefore, clinicians should be aware of the variety of initial psychiatric presentations of HE so as to facilitate early diagnosis.

The pathogenesis of HE is still unclear, and little is known about the role played by antithyroid antibodies toward causation. We noticed that antithyroid peroxidase antibodies were elevated in all cases where data was available. Mixed results were obtained for anti-TG antibodies with normal levels in a handful of HE patients. Raised antithyroid antibodies, particularly antithyroid peroxidase antibodies, have been found to be near ubiquitous in HE patients<sup>[55,56]</sup> and therefore included in early diagnostic criteria such as those by Peschen-Rosin et al. for HE.[57] However, they are also seen in many euthyroid patients.<sup>[58]</sup> The antibody titers have not been found to correlate with clinical severity of encephalopathy in HE.[59] Hence, a direct causal relationship seems unlikely. On the other hand, based on work in monozygotic twins discordant for HE, researchers have shown that the heritability of these thyroid antibodies may render them valuable screening tools to predict evolution of HE.[60] Several mechanisms such as autoimmune vasculitis, autoantibodies against brain-thyroid antigens and encephalomyelitis associated demyelination have been proposed for HE.[61,62] This raises questions about whether HE is just a part of a generalized multisystem autoimmune dysfunction than a single disorder. Based on current evidence, it appears that diffuse cerebral vasculitis and autoimmunity directed against common brain-thyroid antigens may represent the most likely etiologic pathway leading to impairments in cerebral perfusion, metabolism and/or disseminated encephalomyelitis.

Most of our sample did not have co-existent hypothyroidism. The thyroid function in HE can span the entire spectrum of overt hypothyroidism (20%), subclinical hypothyroidism (35%), euthyroid (30%) or rarely even hyperthyroidism (7%).<sup>[63]</sup> Euthyroid HE is known to progress to hypothyroid HE, and

hence, it is possible that many of our patients were in the early stages of the disorder though the factors influencing progression to an eventual hypothyroid state remain unclear.<sup>[64]</sup>

Electroencephalography (EEG) showed a normal record in about one-fifths of the cases reviewed. The most common abnormality was background slowing in frontotemporal leads with intermittent sharp wave discharges. The electroencephalographic findings in HE can be as heterogeneous as the clinical presentation itself. Our findings concur with available literature in this area that mentions diffuse or rhythmic slowing as most frequently documented anomaly in the EEG.[65] Other abnormalities documented include frontal intermittent rhythmic delta activity, [66] periodic sharp waves or epileptiform discharges, photomyogenic response, and photoparoxysmal response. [67,68] The background slowing on EEG may often be a reflection of the severity of underlying encephalopathy. In a prior review of adult patients with steroid-responsive encephalopathy associated with autoimmune thyroiditis, all cases reviewed showed some degree of generalized slowing, and these changes often reversed with successful treatment.[68] Henchey et al. mention that nonspecific EEG abnormalities are seen in 90%-98% of HE patients but our review suggests a slightly lower percentage (80% with abnormal EEG).[69]

MRI either returned a normal study (56.5%) or most commonly showed nonspecific focal or diffuse white matter hyperintensities. This resonates with figures quoted earlier, and the overall consensus is that MRI findings may not have diagnostic specificity for HE and other causes need to be ruled out.[53,66] Apart from subcortical hyperintensities, other findings in literature include cerebral atrophy or rarely focal cortical abnormalities that often reverse with treatment.[70,71] Functional imaging data were available for only a few cases and mostly showed widespread hypometabolism. Nonspecific patterns of diffuse or patchy hypoperfusion have been consistently shown in HE and appear not to correlate with clinical presentation. [40,41,72] Brain hypoperfusion detected in SPECT supports the vasculitic model of pathogenesis in HE. CSF analysis was normal in 28.5% of patients with available data. Elevated proteins were noted in about a third of patients while a few patients also demonstrated the presence of antithyroid antibodies in CSF. Mild or nonspecific inflammation characterized by mononuclear pleocytosis or elevated proteins are common in HE and rarely oligoclonal bands have also been reported.[6,73]

A few limitations of the present review should be kept in mind. We included only published case reports in English language journals. Hence, it is possible that some reports may not have been included. Another shortcoming was that we relied only on data available in the published manuscripts and did not contact authors for more information. As the review focused only on case reports and case series, we did not attempt a quantitative synthesis of data.

#### **CONCLUSION**

Psychiatric presentations heralding HE can be quite heterogeneous but mostly comprise of acute psychotic episodes

followed by depression. Schizophrenic presentations and frank dementia may occur less commonly. Antithyroid peroxidase may be a more useful and sensitive marker than anti-TG levels. EEG, MRI, and CSF findings are nonspecific and seem to be reversible with treatment. Clinicians should maintain a high index of suspicion when dealing with psychiatric presentations in individuals above 40 years of age. Subtle clinical clues such as atypical age of onset, poor response to isolated antipsychotic or antidepressant therapy coupled with raised antithyroid antibody titers should point the finger toward HE. Prevalent thyroid status does not seem to be a clinically useful metric. Evidence suggests that steroid dose needs to be initiated at 500-1000 mg/day for first 3-5 days and it may be prudent to continue oral prednisolone (1-2 mg/kg/day) for few weeks to months followed by gradual tapering. Keeping the above considerations in mind can facilitate an early diagnosis and hasten resolution of HE.

## Financial support and sponsorship Nil.

#### **Conflicts of interest**

There are no conflicts of interest.

#### REFERENCES

- Castillo P, Woodruff B, Caselli R, Vernino S, Lucchinetti C, Swanson J, et al. Steroid-responsive encephalopathy associated with autoimmune thyroiditis. Arch Neurol 2006;63:197-202.
- Shaw PJ, Walls TJ, Newman PK, Cleland PG, Cartlidge NE. Hashimoto's encephalopathy: A steroid-responsive disorder associated with high anti-thyroid antibody titers – Report of 5 cases. Neurology 1991;41(Pt 1):228-33.
- 3. Brain L, Jellinek EH, Ball K. Hashimoto's disease and encephalopathy. Lancet 1966;2:512-4.
- Payer J, Petrovic T, Lisy L, Langer P. Hashimoto encephalopathy: A rare intricate syndrome. Int J Endocrinol Metab 2012;10:506-14.
- Tamagno G, Celik Y, Simó R, Dihné M, Kimura K, Gelosa G, et al. Encephalopathy associated with autoimmune thyroid disease in patients with Graves' disease: Clinical manifestations, follow-up, and outcomes. BMC Neurol 2010;10:27.
- Tamagno G, Federspil G, Murialdo G. Clinical and diagnostic aspects of encephalopathy associated with autoimmune thyroid disease (or Hashimoto's encephalopathy). Intern Emerg Med 2006;1:15-23.
- Chardès T, Chapal N, Bresson D, Bès C, Giudicelli V, Lefranc MP, et al. The human anti-thyroid peroxidase autoantibody repertoire in Graves' and Hashimoto's autoimmune thyroid diseases. Immunogenetics 2002;54:141-57.
- Chistiakov DA. Immunogenetics of Hashimoto's thyroiditis. J Autoimmune Dis 2005;2:1.
- Watemberg N, Greenstein D, Levine A. Encephalopathy associated with Hashimoto thyroiditis: Pediatric perspective. J Child Neurol 2006;21:1-5.
- Shein M, Apter A, Dickerman Z, Tyano S, Gadoth N. Encephalopathy in compensated Hashimoto thyroiditis: A clinical expression of autoimmune cerebral vasculitis. Brain Dev 1986;8:60-4.
- 11. Tang Y, Xing Y, Lin MT, Zhang J, Jia J. Hashimoto's encephalopathy cases: Chinese experience. BMC Neurol 2012;12:60.

- Babtain FA. Steroid responsive encephalopathy associated with autoimmune thyroiditis presenting with late onset depression. Neurosciences (Riyadh) 2010;15:196-9.
- Beckmann YY, Top D, Yigit T. Unusual presentations of Hashimoto's encephalopathy: Trigeminal neuralgiaform headache, skew deviation, hypomania. Endocrine 2011;40:495-6.
- Carlone C, Todini L, Marini I, Majorana M, Casciato S, Giallonardo AT, et al. Acute psychiatric presentation of steroid-responsive encephalopathy: The under recognized side of autoimmune thyroiditis. Riv Psichiatr 2013;48:169-73.
- Chang Y, Kuo YH, Wu PC, Yeh YC, Chen HC. The misdiagnosis of steroid-responsive encephalopathy associated with autoimmune thyroiditis as masked depression in an elderly euthyroid woman. Psychosomatics 2013;54:599-603.
- Chang JS, Chang TC. Hashimoto's encephalopathy: Report of three cases. J Formos Med Assoc 2014;113:862-6.
- Chen YW, Hung PL, Wu CK, Tseng PT. Severe complication of catatonia in a young patient with Hashimoto's encephalopathy comorbid with Cornelia de Lange syndrome. Kaohsiung J Med Sci 2015;31:60-1.
- Chong CS, Leung JL, Wong IH, Ng PW, Miao MY. Presenile dementia: A case of Hashimoto's encephalopathy. East Asian Arch Psychiatry 2011;21:32-6.
- Endres D, Perlov E, Stich O, Tebartz van Elst L. Steroid responsive encephalopathy associated with autoimmune thyroiditis (SREAT) presenting as major depression. BMC Psychiatry 2016;16:184.
- Goh KK, Chiu YH, Shen WW. Hashimoto's encephalopathy mimicking presentile dementia. Gen Hosp Psychiatry 2014;36:360.e9-11.
- Guirgis H, Amar C. A case of Hashimoto's encephalopathy presenting with acute psychosis. J Neuropsychiatry Clin Neurosci 2014:26:E1-2.
- Haider AS, Alam M, Adetutu E, Thakur R, Gottlich C, DeBacker DL, et al. Autoimmune schizophrenia? Psychiatric manifestations of Hashimoto's encephalitis. Cureus 2016;8:e672.
- de Holanda NC, de Lima DD, Cavalcanti TB, Lucena CS, Bandeira F. Hashimoto's encephalopathy: Systematic review of the literature and an additional case. J Neuropsychiatry Clin Neurosci 2011;23:384-90.
- Kisabay A, Balikci K, Sari S, Selcuki D. Manifestation of Hashimoto's encephalopathy with psychotic signs: A case presentation. Dusunen Adam J Psychiatry Neurol Sci 2016;29:85-90.
- Kontoangelos K, Economou M, Kandaraki A, Mylona V, Makrygiannis I, Papadimitriou GN. Psychotic symptoms in a patient with Hashimoto's thyroditis. Br J Med Med Res 2013;3:262-6.
- Lalanne L, Meriot ME, Ruppert E, Zimmermann MA, Danion JM, Vidailhet P. Attempted infanticide and suicide inaugurating catatonia associated with Hashimoto's encephalopathy: A case report. BMC Psychiatry 2016;16:13.
- Lee SW, Donlon S, Caplan JP. Steroid responsive encephalopathy associated with autoimmune thyroiditis (SREAT) or Hashimoto's encephalopathy: A case and review. Psychosomatics 2011;52:99-108.
- Lee MJ, Lee HS, Hwang JS, Jung DE. A case of Hashimoto's encephalopathy presenting with seizures and psychosis. Korean J Pediatr 2012;55:111-3.
- Lin CL, Yang SN, Shiah IS. Acute mania in a patient with hypothyroidism resulting from Hashimoto's thyroiditis. Gen Hosp Psychiatry 2013;35:683.e1-2.
- 30. Lin ST, Chen CS, Yang P, Chen CC. Manic symptoms associated

- with Hashimoto's encephalopathy: Response to corticosteroid treatment. J Neuropsychiatry Clin Neurosci 2011;23:E20-1.
- Liu CY, Tseng MC, Lin PH. Encephalopathy associated with autoimmune thyroid disease (Hashimoto's thyroiditis) presenting as depression: A case report. Gen Hosp Psychiatry 2011;33:641.
- Mijajlovic M, Mirkovic M, Dackovic J, Zidverc-Trajkovic J, Sternic N. Clinical manifestations, diagnostic criteria and therapy of Hashimoto's encephalopathy: Report of two cases. J Neurol Sci 2010;288:194-6.
- Nar Senol P, Bican Demir A, Bora I, Bakar M. Paroxysmal amnesia attacks due to Hashimoto's encephalopathy. Case Rep Med 2016;2016:1267192.
- Normann C, Frase L, Berger M, Nissen C. Steroid-responsive depression. BMJ Case Rep 2013;2013. pii: Bcr2013009101.
- Ransing RS, Mishra KK, Sarkar D. Neuropsychiatric manifestation of Hashimoto's encephalopathy in an adolescent and treatment. Indian J Psychol Med 2016;38:357-60.
- Robles-Cedeño R, Gich J, Genís Batlle D, Ramió-Torrentà L. Rapidly progressive dementia with false-positive PCR *Tropheryma whipplei* in CSF. A case of Hashimoto's encephalopathy. J Neurol Sci 2015;355:213-5.
- 37. Segers K, Braconnier P, Corazza F, Divano L, Mabrouk A, Robberecht J, *et al.* Subacute cognitive deterioration with high serum anti-thyroid peroxidase antibodies: Two cases and a plea for pragmatism. Psychogeriatrics 2013;13:175-9.
- Vivek AK, Arun AB, Menon V, Kandasamy P. Acute polymorphic psychosis as a presenting feature of Hashimoto's encephalopathy. Asian J Psychiatr 2016;19:19-20.
- Gómez-Bernal GJ, Reboreda A, Romero F, Bernal MM, Gómez F. A case of Hashimoto's encephalopathy manifesting as psychosis. Prim Care Companion J Clin Psychiatry 2007;9:318-9.
- Bocchetta A, Tamburini G, Cavolina P, Serra A, Loviselli A, Piga M. Affective psychosis, Hashimoto's thyroiditis, and brain perfusion abnormalities: Case report. Clin Pract Epidemiol Ment Health 2007;3:31.
- Forchetti CM, Katsamakis G, Garron DC. Autoimmune thyroiditis and a rapidly progressive dementia: Global hypoperfusion on SPECT scanning suggests a possible mechanism. Neurology 1997;49:623-6.
- Lin YT, Liao SC. Hashimoto encephalopathy presenting as schizophrenia-like disorder. Cogn Behav Neurol 2009;22:197-201.
- Müssig K, Bartels M, Gallwitz B, Leube D, Häring HU, Kircher T. Hashimoto's encephalopathy presenting with bipolar affective disorder. Bipolar Disord 2005;7:292-7.
- McKeon A, McNamara B, Sweeney B. Hashimoto's encephalopathy presenting with psychosis and generalized absence status. J Neurol 2004;251:1025-7.
- Arrojo M, Perez-Rodriguez MM, Mota M, Moreira R, Azevedo A, Oliveira A, et al. Psychiatric presentation of Hashimoto's encephalopathy. Psychosom Med 2007;69:200-1.
- Mocellin R, Lubman DI, Lloyd J, Tomlinson EB, Velakoulis D. Reversible dementia with psychosis: Hashimoto's encephalopathy. Psychiatry Clin Neurosci 2006;60:761-3.
- 47. Mahmud FH, Lteif AN, Renaud DL, Reed AM, Brands CK. Steroid-responsive encephalopathy associated with Hashimoto's thyroiditis in an adolescent with chronic hallucinations and depression: Case report and review. Pediatrics 2003;112(3 Pt 1):686-90.
- 48. Garrard P, Hodges JR, De Vries PJ, Hunt N, Crawford A, Hodges JR, *et al.* Hashimoto's encephalopathy presenting as "myxodematous madness". J Neurol Neurosurg Psychiatry 2000;68:102-3.

- Wilcox RA, To T, Koukourou A, Frasca J. Hashimoto's encephalopathy masquerading as acute psychosis. J Clin Neurosci 2008;15:1301-4.
- Hommet C, Mondon K, Huc M, Jeffredo S, Constans T, de Toffol B, et al. Atypical neuropsychiatric symptoms revealing Hashimoto's encephalopathy. J Am Geriatr Soc 2007;55:1144-6.
- 51. Ngo ST, Steyn FJ, McCombe PA. Gender differences in autoimmune disease. Front Neuroendocrinol 2014;35:347-69.
- Simmonds MJ, Kavvoura FK, Brand OJ, Newby PR, Jackson LE, Hargreaves CE, et al. Skewed X chromosome inactivation and female preponderance in autoimmune thyroid disease: An association study and meta-analysis. J Clin Endocrinol Metab 2014:99:E127-31.
- 53. Chong JY, Rowland LP, Utiger RD. Hashimoto encephalopathy: Syndrome or myth? Arch Neurol 2003;60:164-71.
- 54. Sánchez Contreras A, Rojas SA, Manosalva A, Méndez Patarroyo PA, Lorenzana P, Restrepo JF, et al. Hashimoto encephalopathy (autoimmune encephalitis). J Clin Rheumatol 2004;10:339-43.
- Mocellin R, Walterfang M, Velakoulis D. Hashimoto's encephalopathy: Epidemiology, pathogenesis and management. CNS Drugs 2007;21:799-811.
- Zöphel K, Saller B, Wunderlich G, Grüning T, Koch R, Wilde J, et al. Autoantibodies to thyroperoxidase (TPOAb) in a large population of euthyroid subjects: Implications for the definition of TPOAb reference intervals. Clin Lab 2003;49:591-600.
- Peschen-Rosin R, Schabet M, Dichgans J. Manifestation of Hashimoto's encephalopathy years before onset of thyroid disease. Eur Neurol 1999;41:79-84.
- Prummel MF, Wiersinga WM. Thyroid peroxidase autoantibodies in euthyroid subjects. Best Pract Res Clin Endocrinol Metab 2005;19:1-15.
- Correia I, Marques IB, Ferreira R, Sousa L. Encephalopathy associated with autoimmune thyroid disease: A potentially reversible condition. Case Rep Med 2016;2016:9183979.
- Ajjan RA, Weetman AP. The pathogenesis of Hashimoto's thyroiditis: Further developments in our understanding. Horm Metab Res 2015;47:702-10.
- Schiess N, Pardo CA. Hashimoto's encephalopathy. Ann N Y Acad Sci 2008;1142:254-65.
- Nolte KW, Unbehaun A, Sieker H, Kloss TM, Paulus W. Hashimoto encephalopathy: A brainstem vasculitis? Neurology 2000;54:769-70.
- Marshall GA, Doyle JJ. Long-term treatment of Hashimoto's encephalopathy. J Neuropsychiatry Clin Neurosci 2006;18:14-20.
- Sanyal D. Spectrum of Hashimoto's thyroiditis: Clinical, biochemical and cytomorphologic profile. Indian J Med Res 2014;140:710-2.
- Sporis D, Habek M, Mubrin Z, Poljakovic Z, Hajnsek S, Bence-Zigman Z. Psychosis and EEG abnormalities as manifestations of Hashimoto encephalopathy. Cogn Behav Neurol 2007;20:138-40.
- Kothbauer-Margreiter I, Sturzenegger M, Komor J, Baumgartner R, Hess CW. Encephalopathy associated with Hashimoto thyroiditis: Diagnosis and treatment. J Neurol 1996;243:585-93.
- 67. Rodriguez AJ, Jicha GA, Steeves TD, Benarroch EE, Westmoreland BF. EEG changes in a patient with steroid-responsive encephalopathy associated with antibodies to thyroperoxidase (SREAT, Hashimoto's encephalopathy). J Clin Neurophysiol 2006;23:371-3.
- 68. Schäuble B, Castillo PR, Boeve BF, Westmoreland BF. EEG

- findings in steroid-responsive encephalopathy associated with autoimmune thyroiditis. Clin Neurophysiol 2003;114:32-7.
- 69. Henchey R, Cibula J, Helveston W, Malone J, Gilmore RL. Electroencephalographic findings in Hashimoto's encephalopathy. Neurology 1995;45:977-81.
- Bohnen NI, Parnell KJ, Harper CM. Reversible MRI findings in a patient with Hashimoto's encephalopathy. Neurology 1997;49:246-7.
- Song YM, Seo DW, Chang GY. MR findings in Hashimoto encephalopathy. AJNR Am J Neuroradiol 2004;25:807-8.
- 72. Pari E, Rinaldi F, Premi E, Codella M, Rao R, Paghera B, *et al.* A follow-up <sup>18</sup>F-FDG brain PET study in a case of Hashimoto's encephalopathy causing drug-resistant status epilepticus treated with plasmapheresis. J Neurol 2014;261:663-7.
- 73. Ferracci F, Carnevale A. The neurological disorder associated with thyroid autoimmunity. J Neurol 2006;253:975-84.