Multifocal Balo's Concentric Sclerosis in Children: Report of a Case and Review of Literature

Sanjeev Kumar Bhoi, Suprava Naik¹, Jayantee Kalita², U. K. Misra²

ABSTRACT

Departments of Neurology and ¹Radio diagnosis, All India Institute of Medical Sciences, Bhubaneswar, Odisha, ²Department of Neurology, Sanjay Gandhi Postgraduate Institute of Medical Sciences, Lucknow, Uttar Pradesh, India

Balo's concentric sclerosis (BCS) is a rare demyelinating lesion considered to be a variant of multiple sclerosis (MS). On magnetic resonance imaging (MRI) Balo's concentric sclerosis shows the typical concentric pattern. We report a case of 10 year old child with BCS who presented as post infectious acute disseminated encephalomyelitis (ADEM). He is asymptomatic and had no relapse after 6 years of follow-up.

KEYWORDS: Acute disseminated encephalomyelitis, demyelinating, magnetic resonance imaging, multiple sclerosis

INTRODUCTION

Ralo's concentric sclerosis (BCS) is a rare **D** demyelinating disease of the central nervous system (CNS) and considered to be a variant of multiple sclerosis (MS). The CNS lesion consists of characteristic concentric rings of demyelination alternating with myelinated rings in the white matter, sparing the gray matter.^[1] Earlier BCS was a fulminant fatal disease diagnosed on autopsy, but now BCS is diagnosed antemortem with the help of magnetic resonance imaging (MRI), and long-term survival with disease regression has been reported.^[2] The characteristic cranial MRI features may help in the diagnosis of BCS and avert invasive brain biopsy.^[3] In the medical literature, only 8 patients of BCS have been reported in pediatric age group [Table 1].^[2,4-8] We report a child with multifocal BCS and review the literature in pediatric patients.

CASE REPORT

A 10-year-old boy presented with weakness of the left side and painless diminution of vision of both eyes (left > right) for 12 days. He had low-grade intermittent fever 20 days prior for 3 days. The patient was treated in the local hospital. Cranial MRI revealed multiple well-defined T2 and fluid-attenuated inversion recovery (FLAIR) hyperintense lesions in the bilateral cerebral hemisphere. Nodular enhancement was noted in postcontrast scan [Figure 1a1-a3]. He received intravenous methylprednisolone 10 mg/kg for 3 days and discharged in a stable condition. On day 10^{th} of

| Access this article online | | | | | |
|----------------------------|---|--|--|--|--|
| Quick Response Code: | Website: www.ruralneuropractice.com | | | | |
| | DOI: 10.4103/jnrp.jnrp_504_16 | | | | |

illness, he developed acute onset spastic dysarthria that progressed to total mutism in 6 h. He also had dysphagia and drooling of saliva. There was no numbness, paresthesia, alteration in sensorium, or recent worsening of motor power. There was no recent history of immunization. His perinatal history and developmental milestones were normal. There was no history of seizure or any significant family history. His pulse rate was 70/min, blood pressure 110/80 mmHg, afebrile and general physical examination was unremarkable. He was conscious, oriented, and aphasic due to the immobile and spastic tongue. He had left supranuclear facial palsy, and his gag reflex was exaggerated. Vision, pupils, and fundus examination was normal. Motor examination revealed left spastic hemiparesis of Grade 3 on Medical Research Council (MRC) scale with hyperreflexia. Sensations and coordination were normal. Blood counts, hemoglobin, serum chemistry, and cerebrospinal fluid analysis was normal (nil cell, protein 40 mg/dL, and sugar 55 mg/dL). His vasculitic profiles (rheumatoid factor, antinuclear antibody, anti-double stranded DNA, extractable nuclear antigen screen) were either negative or normal. HIV serology and venereal disease research laboratory were negative. Cranial MRI done

Address for correspondence: Prof. Jayantee Kalita, Department of Neurology, Sanjay Gandhi Postgraduate Institute of Medical Sciences, Raebareily Road, Lucknow - 226 014, Uttar Pradesh, India. E-mail: jayanteek@yahoo.com

This is an open access article distributed under the terms of the Creative Commons Attribution-NonCommercial-ShareAlike 3.0 License, which allows others to remix, tweak, and build upon the work non-commercially, as long as the author is credited and the new creations are licensed under the identical terms.

For reprints contact: reprints@medknow.com

How to cite this article: Bhoi SK, Naik S, Kalita J, Misra UK. Multifocal Balo's concentric sclerosis in children: Report of a case and review of literature. J Neurosci Rural Pract 2017;8:S136-8.

| Serial number | Author/year of | Age (years)/ | Duration of | Neurological deficit | MRI/CT findings | Outcome |
|---------------|--|--------------|-----------------------------------|--|--|---|
| of patients | publication | sex | symptoms | | | |
| 1 | Linnoila and Chitnis, 2014 ^[5] | 17/female | 2 months | Quadriparesis right followed by left side | Multiple concentric lesions | 2 relapses in 3-year follow-up |
| 2 | | 6/female | Acute onset | Acute vision loss on right eye | Multiple concentric lesions | No relapse after 1-year follow-up |
| 3 | | 10/female | Subacute | Right-sided hemiparesis | Multiple concentric lesions | 4 relapses within 4 months |
| 4 | Gavra et al., 2011 ^[6] | 20/female | Acute onset | Left side sensory motor weakness | Single concentric lesion in right parietal lobe | No relapse after 12 months |
| 5 | Karaarslan <i>et al.</i> , 2001 ^[7] | 15/female | 20 days | Acute left hemiparesis and hypesthesia | Multiple lesions, one showing concentric pattern | No relapse after 6 months |
| 6 | Losch <i>et al.</i> , 2012 ^[4] | 10/male | Acute onset and progressive | Seizure followed by dysarthria, dysphagia, sensory motor facial weakness | Multiple concentric lesions | No relapse after 1-year follow-up |
| 7 | Dreha-Kulaczewski et al., 2009 ^[8] | 13.8/female | 1 month | Right homonymous hemianopia and progressive altered sensorium | Enhancing lesions in bilateral frontal white matter. Subsequent MR shows concentric lesions | Two relapses after 3.4-year follow-up |
| 8 | Murakami et al., 1998 ^[2] | 4.9/male | 10 days | Headache, altered sensorium, right focal seizure, and hemiparesis | Multiple concentric lesions with enhancement in bilateral cerebral hemisphere | No relapse after 6-month follow-up |
| 9 | Our patient | 10/male | 12 days | Left hemiparesis with bilateral diminution of vision and bulbar involvement | Lamellated pattern of T2 hyperintensity and enhancement in bilateral cerebral hemisphere | No relapse after 6-year follow-up |

MR: Magnetic resonance, MRI: MR imaging, CT: Computed tomography

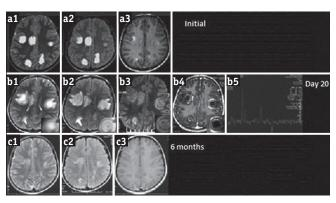

Figure 1: Cranial magnetic resonance imaging shows multiple well-defined T2 (a1) and fluid-attenuated inversion recovery (a2) hyperintense lesions in bilateral cerebral hemisphere showing nodular enhancement in the postcontrast T1-weighted image (a3). Repeat magnetic resonance imaging on day 20: Axial T2-weighted (b1) and fluid-attenuated inversion recovery (b2, b3) shows multifocal alternate hyperintense and hypointense concentric rings with mild perilesional edema in bilateral cerebral hemisphere showing concentric enhancement on the postcontrast T1-weighted image (b4). Magnetic resonance spectroscopy (b5) shows increased lactate and choline and reduced n-acetylaspartate. Magnetic resonance imaging after 6 months shows significant reduction in size of the lesions (c1, c2) without any contrast enhancement (c3)

on day 20th of illness [Figure 1b1-b5]. T2-weighted and FLAIR sequence revealed multifocal alternating rings of hyperintensity and hypointensity in supratentorial white matter bilaterally sparing the gray matter. Perilesional edema was seen around all the lesions without significant mass effect. The concentric lesion showed enhancement on the postcontrast T1-weighted image (T1WI) suggesting synchronous nature of demyelination. Diffusion-weighted active imaging shows circular rings of hyperintensity and restricted diffusion. Magnetic resonance spectroscopy revealed reduced n-acetylaspartate and elevated lactate and choline. Apart from these concentric lesions, no other lesions were noted. As compared to previous MRI, the lesion size was increased and had concentric rings enhancement with surrounding white matter edema. No new lesion was noted. From the characteristic MRI findings, a diagnosis of BCS was made. The patient was managed conservatively with a repeat course of injection methylprednisolone for 5 days and discharged after 10 days with 1-grade improvement in motor power on MRC scale. He improved completely in the next 2 months, and his follow-up MRI after 6 months revealed significant decrease in the size of bilateral frontoparietal lesions that was only evident in T2 and FLAIR images, and there was no postcontrast enhancement. The posterior parietal lesions resolved completely. No evidence of any black hole on T1WI. There was no new T2-hyperintense lesions [Figure 1c1-c3].

DISCUSSION

This child had BCS because of clinical and characteristic MRI findings who responded well to methylprednisolone. BCS is a rare demyelinating disease of CNS classically considered to have a rapid progression and poor outcome. However, recently many cases of benign and nonfatal BCS have been reported.^[5,7] This may be due to the fact that many mild cases of BCS were not recognized before the advent of MRI. Whether this is a variant of MS or a discrete disorder is still a matter of debate. Some consider it to be a rare and acute variant of MS, whereas others consider it to be a separate entity. Brain biopsy is the gold standard for diagnosis of BCS; however, with the advent of MRI, early diagnosis is possible noninvasively by the characteristic lamellated pattern of the lesion.^[7] It is more common in young male. Oligodendrocytes are the main target in BCS resulting in necrosis and infiltration of T-lymphocyte, CD20B cells, and macrophages. Recently, the involvement of astroglia and microglia has also been reported with expression of aquaporin-4 and breakdown of gap junction simulating neuromyelitis optica. The association of BCS and ischemic vasculopathy has also been postulated due to report of Notch 3 in BCS.^[9] The surrounding white matter with intact myelin has been attributed to preconditioning effect of surrounding oligodendroglia with expression of heat shock protein 70, hypoxia inducible factor, and other protective protein.[10]

BCS has been classified into three subtypes - (1) single self-limited event, (2) relapsing remitting, and (3) primary progressive.^[11] Our case had monophasic illness and responded to methylprednisolone therapy, and significant reduction in size and number of lesions was noted in follow-up MRI after 6 months. The patient had no recurrence of illness till 6 years of follow-up. There is no consensus about the treatment of BCS; corticosteroid has been used as a mainstay of treatment. The role of treatment options of MS has not been evaluated in BCS because of the rarity of the disease and different pathophysiological basis. However, beneficial effect of plasmapheresis, interferon beta-1a, mitoxantrone,

intravenous immunoglobulin, and azathioprine has been reported in the isolated case report.^[3-5,7]

This case report highlights that BCS may be diagnosed on the basis of characteristic MRI findings, and early corticosteroid therapy may be helpful.

Acknowledgment

We would like to thank Mr. Rakesh Kumar Nigam and Mr. Shakti Kumar for secretarial help.

Financial support and sponsorship

Nil.

Conflicts of interest

There are no conflicts of interest.

References

- 1. Balo J. Encephalitis periaxialis concentrica. Arch Neurol Psychiatry 1928;19:242-6.
- Murakami Y, Matsuishi T, Shimizu T, Yamashita Y, Nagamitsu S, Kojima K, *et al.* Balo's concentric sclerosis in a 4-year-old Japanese infant. Brain Dev 1998;20:250-2.
- Garbern J, Spence AM, Alvord EC Jr. Balo's concentric demyelination diagnosed premortem. Neurology 1986;36:1610-4.
- Losch H, Renneberg A, Pfleiderer S. Multifocal Balo's concentric sclerosis in a 10-year-old German boy. Neuropediatrics 2012;43:PS17-09.
- Linnoila J, Chitnis T. Balo concentric sclerosis in children: A case series. J Child Neurol 2014;29:603-7.
- Gavra M, Boviatsis E, Stavrinou LC, Sakas D. Pitfalls in the diagnosis of a tumefactive demyelinating lesion: A case report. J Med Case Rep 2011;5:217.
- Karaarslan E, Altintas A, Senol U, Yeni N, Dincer A, Bayindir C, et al. Baló's concentric sclerosis: Clinical and radiologic features of five cases. AJNR Am J Neuroradiol 2001;22:1362-7.
- Dreha-Kulaczewski SF, Helms G, Dechent P, Hofer S, Gärtner J, Frahm J. Serial proton MR spectroscopy and diffusion tensor imaging in infantile Balo's concentric sclerosis. Neuroradiology 2009;51:113-21.
- Chitnis T, Hollmann TJ. CADASIL mutation and Balo concentric sclerosis: A link between demyelination and ischemia? Neurology 2012;78:221-3.
- Stadelmann C, Ludwin S, Tabira T, Guseo A, Lucchinetti CF, Leel-Ossy L, *et al.* Tissue preconditioning may explain concentric lesions in Baló's type of multiple sclerosis. Brain 2005;128(Pt 5):979-87.
- Mowry EM, Woo JH, Ances BM. Baló's concentric sclerosis presenting as a stroke-like syndrome. Nat Clin Pract Neurol 2007;3:349-54.