





# Spontaneous Downbeat Nystagmus in Anti-**GAD-Antibody-Associated Paraneoplastic Syndrome**

Sumanth Shivaram<sup>1</sup> Manisha Gupta<sup>1</sup> Ashok V. Reddy Tallapalli<sup>1</sup> Saraswati Nashi<sup>1</sup> Girish B. Kulkarni<sup>1</sup> Suvarna Alladi<sup>1</sup>

| Neurosci Rural Pract 2022;13:546-549.

Address for correspondence Saraswati Nashi, DM, National Institute of Mental Health and Neurosciences, Hosur Road, Bengaluru -560029, Karnataka, India (e-mail: nandanashi@gmail.com).

## **Abstract**

# **Keywords**

- anti-GAD antibodies
- downbeat nystagmus

Spontaneous downbeat nystagmus and ocular flutter are rare clinical signs. Such findings are commonly related to cerebellar pathology, predominantly ischemia. In a significant percentage of patients, the cause may not be found. If these signs are associated with ataxia, cognitive decline, and seizure, anti-glutamic acid decarboxylase-associated neurological syndrome must be suspected. Background history of tumor has to be enquired. Treatment with immune modulation helps in partial recovery of such cases.

#### Introduction

Anti-glutamic acid decarboxylase (anti-GAD)-antibody-associated neurological syndromes include stiff-person syndrome, limbic encephalitis, epilepsy, cerebellar ataxia, and, rarely, myasthenia gravis. Downbeat nystagmus (DBN) is spontaneous nystagmus occurring with fixation in primary position or lateral gaze. Ocular flutter is a horizontal saccadic intrusion without intersaccadic interval. We describe a rare case of a middle-aged lady who presented with cerebellar ataxia, cognitive impairment, ocular flutter, and DBN with a background history of breast carcinoma on treatment.

# **Case Report**

A 50-year-old female, teacher, right-handed, presented with complaints of imbalance while walking and slowness of activities of daily living for 11 months, blurred vision for 11 months, decreased interest in daily activities and forgetfulness for 10 months, and fearfulness and seizures for 6 months.

She was asymptomatic till 1 year back when she started complaining that she gets easily fatigued while teaching in the class and had to take rest more often. While walking she developed a sense of imbalance and fear of falling, and she needed the support of a table or wall. For the last 4 months, she started using a stick while walking. She also developed difficulty in getting up from sitting position along with slowness of all other activities like bathing and brushing. For the last 9 months, she developed visual symptoms in that she was not able to see the students on the last bench; gradually she developed difficulty in reading the newspaper, or letters on the blackboard, and she completely stopped reading for the last 7 months. For the last 7 months, she remained confined to a room and stopped interacting with family members. Around 10 months back she developed forgetfulness in the form that she forgot her daughter's and grandson's birthday. She started forgetting the dates of the various bills to be paid, forgetting conversations and forgetting what she had for meals. For the last 5 to 6 months she started having episodes of fearfulness,

DOI https://doi.org/ 10.1055/s-0042-1749404. ISSN 0976-3147.

© 2022. Association for Helping Neurosurgical Sick People. All rights reserved.

This is an open access article published by Thieme under the terms of the Creative Commons Attribution-NonDerivative-NonCommercial-License, permitting copying and reproduction so long as the original work is given appropriate credit. Contents may not be used for commercial purposes, or adapted, remixed, transformed or built upon. (https://creativecommons.org/ licenses/by-nc-nd/4.0/)

Thieme Medical and Scientific Publishers Pvt. Ltd., A-12, 2nd Floor, Sector 2, Noida-201301 UP, India

<sup>&</sup>lt;sup>1</sup>Department of Neurology, National Institute of Mental Health and Neurosciences (NIMHANS), Bengaluru, Karnataka, India

tonic posturing of both upper and lower limbs, clenching of teeth, and tongue bite followed by loss of consciousness for 3 to 5 minutes, suggestive of complex partial seizures with secondary generalization. The electroencephalogram was normal. Frequency of such episodes was once in a week. There was no history of myoclonus, autonomic symptoms, movements during sleep, or weight loss. Four months earlier, she was diagnosed to have type II diabetes mellitus. The patient is a known case of carcinoma of left breast and underwent total excision of the lesion 6 years earlier followed by radiotherapy. She was started on trastuzumab. General physical and systemic examination was normal. Assessment of higher mental functions revealed impaired attention, memory, and language. Cranial nerve examination showed DBN and ocular flutter (**>Video 1**), while rest of the cranial nerves were normal. Power and sensations were normal. Deep tendon reflexes were sluggish (grade 1). She had normal upper limb coordination but ataxic gait. Her fasting and postprandial blood glucose was 324 mg/dL and 498 mg/dL, respectively. The HbA1c level was 12%. Erythrocyte sedimentation rate was 10 mm in first hour. Serum folate levels (20.0 ng/mL), B12 (960 pg/mL), and thyroid stimulating hormone levels (2.6 mU/L) were normal. Insulin levels were not assessed. Serum anti-GAD-65 titer was high: >280 (0-17 IU/mL). Magnetic resonance imaging (MRI) of the brain (Fig. 1) revealed T2 fluid-attenuated inversion recovery hyper-intensity in bilateral medial temporal lobes (►Fig. 1).

#### Video 1

Video shows downbeat nystagmus prominent lateral, downward gaze, and ocular flutter. Online content including video sequences viewable at: https://www. thieme-connect.com/products/ejournals/html/ 10.1055/s-0042-1749404.

The patient was treated with intravenous steroids (5 g in a month) and plasma exchange (PE; five cycles of large volume of PE every month) for 4 months. Ataxia improved significantly. Cognition, ocular flutter, and DBN remained the same.

#### Discussion

We report a middle-aged lady who presented with complaints of progressive imbalance while walking, slowness of activities of daily living, blurred vision, decreased interest in daily activities, forgetfulness, fearfulness, and seizures. Symptoms evolved over 11 months. Examination showed cognitive impairment, DBN, ocular flutter, and ataxia. She tested positive for anti-GAD antibodies and had past history of breast carcinoma. We describe the clinical course, clues for the diagnosis, treatment, and outcome in our patient with a brief review of literature.

A combination of ataxia, cognitive decline, and DBN is a clue for anti-GAD-associated syndrome.<sup>2,3</sup> In a series of 62 patients<sup>4</sup> with anti-GAD paraneoplastic autoantibody evaluation, neurological manifestations were multifocal in 41 (66%) patients and included cerebellar ataxia (63%), brainstem involvement (29%), seizures (27%), stiff-man phenomenon (26%), extrapyramidal signs (16%), and myelopathy (8%). One-third of the patients had type 1 diabetes.<sup>4</sup> This condition is associated with other autoimmune polyendocrinopathies like thyroid dysfunction and type 1 diabetes mellitus. In our patient, ataxia was the first symptom, which is the most common presentation. Later she developed cognitive decline and eye movement abnormalities.

DBN is defined as spontaneous nystagmus present with fixation in the primary position or on lateral gaze, characterized by downward fast phase. A proportion of patients with DBN have an identifiable anatomical lesion of the vestibulocerebellum and underlying medulla. The cerebellar flocculus inhibits anterior canal pathways. Consequently, experimental lesions to the vestibulocerebellum (flocculectomy in the monkey) remove inhibition from the anterior, though not posterior, canal projections and produce DBN. The GABAergic transmission from Purkinje cells to floccular neurons has been suggested to be involved. It is possible that a primary action of GAD-Ab against GABAergic neurons induces chemical denervation of the floccular neurons, thereby causing DBN.

In a study done on 117 patients with DBN, in 62% of patients the etiology was identified ("secondary DBN"), the most frequent causes being cerebellar degeneration and cerebellar ischemia.<sup>5</sup> In 38%, no cause was found ("idiopathic DBN"). A major finding was the high co-morbidity of both idiopathic and secondary DBNs with bilateral vestibulopathy (36%) and the association with polyneuropathy and cerebellar ataxia even without cerebellar pathology on MRI. Our patient had DBN and ocular flutter, which were persistent even after treatment.

DBN and ocular flutter are associated with an anti-GADassociated syndrome but rarely reported. Few case reports are published in the literature. To our knowledge, this is the first report from India. Isolated presence of DBN and ocular flutter localizes to brain stem pathology. Association with ataxia, cognitive decline, and seizures should hint us a possibility of paraneoplastic syndrome.

The treatment of paraneoplastic syndrome has to be aimed at localizing the primary and treating it first. There are no randomized studies on treatment of GAD-antibodyassociated syndrome. Neurologic syndrome is primarily due to immunologic mechanism. Hence, steroids, intravenous immune globulins, PE, and other immune suppressants like rituximab are tried. Few studies reported better improvement with PE than intravenous steroids. Our patient was treated with PE and intravenous steroids and motor symptoms were controlled, but cognition and abnormal eye movements remained the same.<sup>6</sup>

## Conclusion

Ocular flutter and spontaneous DBN are rare features in anti-GAD-associated paraneoplastic syndrome. Any patient with

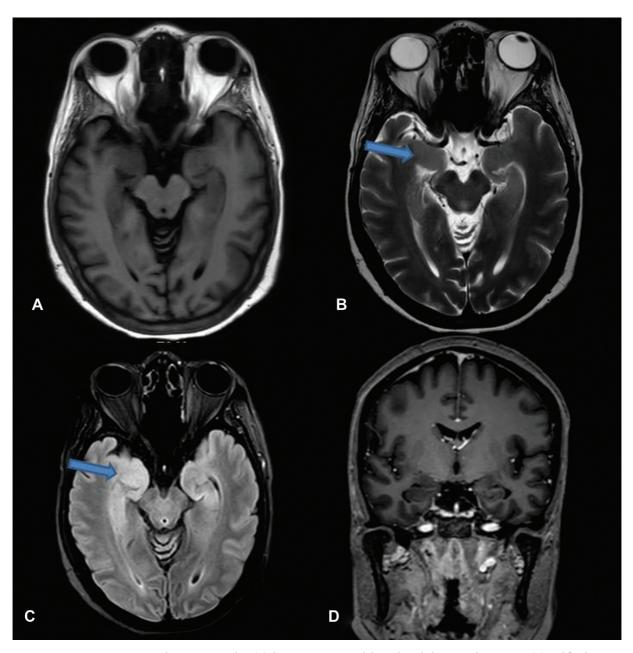

Fig. 1 Magnetic resonance imaging showing: normal T1 (A); hyper-intensities in bilateral medial temporal areas in T2 (B) and fluid-attenuated inversion recovery (C); and no enhancement in T1 contrast image (D).

such abnormal eye movements, cognitive decline, and ataxia should be further investigated for paraneoplastic antibodies and treated accordingly.

## **Authors' Contributions**

S.S. contributed in study concept and design, first draft, and literature review; A.V.R.T in study concept and design, first draft and literature review; M.G. in study concept and design, first draft, and literature review; S.N. in study concept and design, first draft and literature review, and critical review of manuscript for intellectual content; G.B. K. in study concept and design, interpreted the data, and critical review of manuscript for intellectual content; and S.A. in interpretation of the data and revision of the manuscript for intellectual content.

**Funding** None.

Conflict of Interest None declared.

#### References

- 1 Saiz A, Blanco Y, Sabater L, et al. Spectrum of neurological syndromes associated with glutamic acid decarboxylase antibodies: diagnostic clues for this association. Brain 2008;131(Pt 10):2553-2563
- 2 Vale TC, Pedroso JL, Alquéres RA, Dutra LA, Barsottini OGP. Spontaneous downbeat nystagmus as a clue for the diagnosis of ataxia associated with anti-GAD antibodies. J Neurol Sci 2015;359 (1-2):21-23

- 3 Antonini G, Nemni R, Giubilei F, et al. Autoantibodies to glutamic acid decarboxylase in downbeat nystagmus. J Neurol Neurosurg Psychiatry 2003;74(07):998-999
- 4 Pittock SJ, Yoshikawa H, Ahlskog JE, et al. Glutamic acid decarboxylase autoimmunity with brainstem, extrapyramidal, and spinal cord dysfunction. Mayo Clin Proc 2006;81(09): 1207-1214
- 5 Wagner JN, Glaser M, Brandt T, Strupp M. Downbeat nystagmus: aetiology and comorbidity in 117 patients. J Neurol Neurosurg Psychiatry 2008;79(06):672-677
- 6 Incecik F, Hergüner OM, Yıldızdaş D, Horoz O, Besen S. Limbic encephalitis with antibodies to glutamic acid decarboxylase presenting with brainstem symptoms. Ann Indian Acad Neurol 2015;18(02):243-245