A case of a massive mandibular schwannoma

Shishir Ram Shetty, Prasanna Kumar Rao¹, Laxmikanth Chatra¹, Prashanth Shenai¹

Department of Oral Medicine and Radiology, AB Shetty Memorial Institute of Dental Sciences, ¹Department of Oral Medicine and Radiology, Yenepoya Dental College, Mangalore, India

ABSTRACT

Schwannoma, a benign nerve sheath tumor is relatively rare in occurrence and even rarer in sites, such as jaw bones. There are only 45 reported cases of intraosseous schwannoma of the jaws reported in the literature. We report a rare case of mandibular schwannoma in a 50-year-old Indian male. The clinical features resembled that of a residual cyst, fibroosseous lesion or an odontogenic tumor/cyst. Radiological differential diagnoses of ameloblastoma or odontogenic keratocyst was made based on the findings of the orthopantomogram. The lesion was examined histopathologically and a final diagnosis of schwannoma arising from the inferior alveolar nerve was made. The aim of this report is to add information to the existing sparse literature on intraosseous schwannomas of the jaw.

Key words: Intraosseous, mandible, schwannoma

Introduction

Schwannoma also called as Neurilemmoma is a benign neoplasm of the Schwann cells surrounding the nerves. [1] The first reported literature of schwannoma was in the year 1910 by Verocay. [2] This benign lesion is frequently located in the soft tissues of head and neck region. [3,4] However, intraosseous schwannoma are extremely rare in jaw bones and represent less than 1% of benign primary tumors of the jaws. [5]

Case Report

A 42-year-old man hailing from Dakshina Kannada district in Karnataka, India, reported to us with a slowly growing swelling on the left side of lower jaw since the previous 4 years. Three years ago teeth in the same region became loose and were extracted at a primary health center. The patient had visited the same health center a number of times because of the swelling. Medications

Access this article online	
Quick Response Code:	Website: www.ruralneuropractice.com
	DOI: 10.4103/0976-3147.80108

were prescribed each time but there was no decrease in the size of the swelling. The patient was then referred to our institution for further treatment.

On examination, a diffuse swelling was observed on the left lower third of the face extending to the left submandibular region with normal overlying skin. The swelling was firm in consistency with no localized rise in temperature. Intraoral examination revealed bicortical expansion of the edentulous ridge in the same region with reduced buccal sulcus depth. Residual cyst, fibro-osseous lesion, ameloblastoma, dentigerous cyst, and odontogenic keratocyst were listed as the possible differential diagnoses. A mandibular lateral occlusal radiograph was made, which showed buccolingual expansion in the same region and orthopantomogram revealed the presence of large radiolucent area $(5 \times 7 \text{ cm})$ on the left side of the mandible involving the body and ramus [Figure 1]. The superior border was very poorly demarcated. A sclerotic rim extending 1 cm below the lower border of the mandible was observed. Anteriorly the lesion extended to the distal aspect of premolar and posteriorly to the ramus. The path of the inferior alveolar nerve could not be traced through the lesion. A biopsy was performed from the intraoral site, middle of the mandibular residual alveolar ridge and evaluated histopathologically. It revealed the presence of spindleshaped cells with elongated nuclei arranged in typical circular (Antoni A) and linear pattern (Antoni B) along with small cyst-like spaces and eosinophilic Verocay

Address for correspondence:

Dr. Shishir Ram Shetty, Department of Oral Medicine and Radiology, AB Shetty Memorial Institute of Dental Sciences, Mangalore, India. E-mail: drshishirshettyomr@yahoo.com

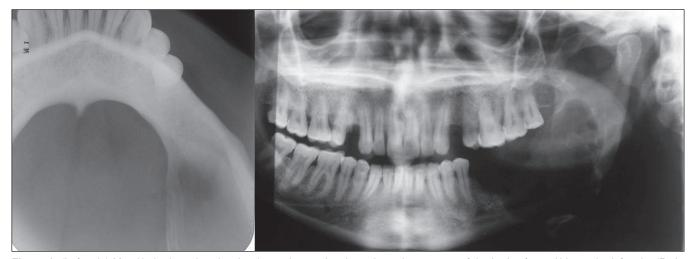

Figure 1: (Left side) Mandibular lateral occlusal radiograph revealing buccolingual expansion of the body of mandible on the left side. (Right side) Orthopantomogram showing large radiolucent area in the left body and ramus region of mandible

bodies [Figure 2]. Based on these histopathologies, it was diagnosed as schwannoma. Since the lesion was massive and only a thin margin of the base was intact, which could lead to pathological fracture, the entire left segment of the mandible was resected barring the condyle. The left side was then reconstructed with bone plate and stabilized with interdental wiring for 3 weeks before being discharged from the hospital. The excised specimen was histopathologically reviewed and the previous diagnosis of schwannoma was confirmed. The patient was followed-up for 6 months during which the patient had of localized numbness on the left side of the lower lip. The patient was also advised prosthetic rehabilitation but failed to keep up with further appointments.

Discussion

Schwannoma also known as neurinoma or neurilemmoma is a benign nerve sheath tumor. [6] Intraoral schwannomas are rare and intrabony occurrence is even rarer. [5] A recent review of literature revealed that only 44 cases of intrabony schwannomas have been reported. Three possible mechanisms of bone involvement by schwannoma have been explained: (1) a tumor may arise within the bone; (2) a tumor may arise within the nutrient canal and produce canal enlargement; or (3) a peripheral tumor causing bone enlargement. [7] In our case a combination of the first 2 mechanisms could be the cause of bone involvement. In most of the reported cases mandible is affected, probably due to the long intrabony course of mandibular nerve.[8] The same nerve was involved in our case on the left side of the mandible. Most common clinical presentation of schwannoma is swelling followed by pain and paresthesia.^[9] Swelling was the only feature observed

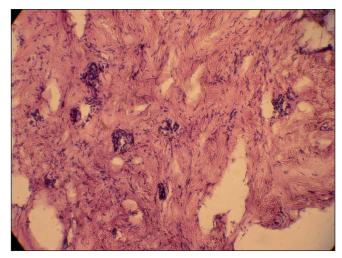

Figure 2: Photomicrograph (hematoxylin and eosin stain; original magnification ×100) showing cells with elongated spindle-shaped nuclei (Antoni A type) and also homogenous acellular areas (Verocay bodies)

in our patient. Radiographically schwannomas present as well-defined unilocular radiolucency with sclerotic borders but sometimes features, such as cortical expansion, root resorption, spotty calcification, and peripheral scalloping can be evident. Unilocular radiolucency with cortical expansion was observed in our case. Microscopically spindle-shaped cells in Antoni A and Antoni B arrangement interspersed with hyalinized Verocay bodies are characteristic features. Similar histopathological features were noticed in our case. Surgical treatment was carried out in our patient, which is the most widely used method to prevent recurrence. [6,10]

Conclusion

Intraosseous schwannoma although extremely

rare, knowledge of the clinical radiological and histopathological features is extremely important for prompt diagnosis and appropriate management.

References

- Baranovic M, Macan D, Begovic EA, Luksic I, Brajdic D, Manojlovic S. Schwannoma with secondary erosion of the mandible: Case report with review of literature. Dentomaxillofac Radiol 2006;35:456-60.
- 2. Verocay J. Zur Kenntnis der Neurofibrome. Beitr Path Anat 1910;48:1-68.
- Murphy J, Giunta JL. Atypical central neurilemmoma of the mandible. Oral Surg Oral Med Oral Pathol 1984;59:275-8.
- Villanueva J, Gigoux C, Sole F. Central neurilemmoma of maxilla. Oral Surg Oral Med Oral Pathol Oral Radiol Endod 1995;79:41-3.
- Unni KK. Neurilemmoma and related tumors. In: Unni KK, editor. Dahlin's bone tumors: General aspects and data on 11,087 cases. 5th ed.

- Philadelphia: Lippincott-Raven, 1996. p. 343-347.
- Patil K, Mahima VG, Srikanth HS, Saikrishna D. Central schwannoma of the mandible. J Oral Max Fac Pathol 2009;13:23-6.
- Park Y, Kim YW, Yang MH, Kim EJ, Ryu DM. Neurilemmoma of the mandible. Skeletal Radiol 1999;28:536-9.
- Gordon EJ. Solitary intraosseous neurilemmoma of the tibia: Review of intraosseous neurilemmoma and neurofibromas. Clin Orthop 1976;117:271-81
- Sadeghi ME, Koening JL, Clarck D. Intrabony neurilemmoma: Diagnosis and management. J Am Dent Assoc 1998;129:729-32.
- Chi CA, Carey J, Muller S. Intraosseous schwannoma of the mandible: A
 case report and review of literature. Oral Surg Oral Med Oral Pathol Oral
 Radiol Endod 2003;96:54-65.
- Lacerda AS, Brentegani LG, Rosa AL, Vespucio MV, Salata LA. Intraoral Schwannoma of mandibular symphysis: Case report. Braz Dent J 2006;17:255-8.

Source of Support: Nil, Conflict of Interest: None declared.

Dispatch and return notification by E-mail

The journal now sends email notification to its members on dispatch of a print issue. The notification is sent to those members who have provided their email address to the association/journal office. The email alerts you about an outdated address and return of issue due to incomplete/incorrect address.

If you wish to receive such email notification, please send your email along with the membership number and full mailing address to the editorial office by email.