Role of Decompressive Laminectomy without Instrumentation in the Management of Nurick Grade 4 and 5 Cervical Compressive Myelopathy

Sunil Malagi, Subhas Konar, Dhaval P. Shukla, Dhananjaya I. Bhat, Nishanth Sadashiva, Bhagavatula I. Indira Devi

Department of Neurosurgery, National Institute of Mental Health and Neurosciences, Bengaluru, Karnataka, India

ABSTRACT **Introduction:** Cervical laminectomy is a very well-known posterior decompressive procedure for cervical compressive myelopathy (CCM). Our objective is to evaluate the functional effect of posterior decompressive laminectomy for poor grade CCM. Methods: This study was an observational retrospective study carried out on patients with poor-grade CCM who underwent decompressive laminectomy from January 2010 to December 2015. Patients with Nurick Grades 4 and 5 (walking with support or bedbound) were included in the study. Clinical data and radiological information were collected from medical records, and objective scales were applied to compare the surgical outcome between preoperative score and postoperative score. Results: A total of 69 patients who underwent decompressive laminectomy for poor grade CCM were included. The mean age was 54.9 years, and the male-to-female ratio was 5.3:1. Ossified posterior longitudinal ligament comprised 52.6% cases. The follow-up data of at least 6 months' duration after surgery was available for 57 (82.6%) cases. On comparing with preoperative Nurick grade at follow-up, 40 of the 57 patients (70.2%) were found to have improvement following surgery by at least one grade. The remaining 17 (29.8%) had either remained the same or had deteriorated further. The mean preoperative modified Japanese Orthopedic Association score was 8.4 ± 2.8 , and the mean follow-up score was 11.8 \pm 0.3 (P = 0.0001). On multivariate analysis, the number of levels of laminectomy, postoperative deterioration, and anesthesia grade were predictors of outcome. Conclusion: Decompressive laminectomy for poor grade myelopathy is effective in improving functional outcome.

Keywords: Cervical canal stenosis, cervical myelopathy, decompressive laminectomy, nurick grade, ossified posterior longitudinal ligament

INTRODUCTION

A multilevel laminectomy is an effective and safe decompressive procedure when treating cervical myelopathy. Laminectomy as a single procedure is comparable to anterior procedures and laminoplasty regarding immediate postoperative results.^[11] The result of decompression in the low-grade cervical myelopathy is well established.^[2] However, there are very few studies in the literature comparing the results of decompression in high-grade cervical compressive myelopathy (CCM).^[3] This study was undertaken to assess the outcome of cervical laminectomy without

Access this article online				
Quick Response Code:	Website: www.ruralneuropractice.com			
	DOI: 10.4103/jnrp.jnrp_254_18			

instrumentation in poor grade, i.e., Nurick Grades 4 and 5 (walking with support or bedbound) CCM.

METHODS Study design

This study was an observational, retrospective study carried out on admitted patients with Nurick Grades 4

Address for correspondence: Dr. Dhaval P. Shukla, Department of Neurosurgery, National Institute of Mental Health and Neurosciences, Bengaluru - 560 029, Karnataka, India. E-mail: neurodhaval@rediffmail.com

This is an open access journal, and articles are distributed under the terms of the Creative Commons Attribution-NonCommercial-ShareAlike 4.0 License, which allows others to remix, tweak, and build upon the work non-commercially, as long as appropriate credit is given and the new creations are licensed under the identical terms.

For reprints contact: reprints@medknow.com

How to cite this article: Malagi S, Konar S, Shukla DP, Bhat DI, Sadashiva N, Devi BI. Role of decompressive laminectomy without instrumentation in the management of Nurick Grade 4 and 5 cervical compressive myelopathy. Neurosci Rural Pract 2019;10:21-7.

and 5 (poor-grade) CCM who underwent decompressive laminectomy in a single neurosurgical center from January 2010 to December 2015.

Inclusion and exclusion criteria

All patients who had undergone decompressive laminectomy for CCM due to degenerative spine disease with Nurick Grades 4 and 5 were included in the study. Patients with myelopathy due to spinal or intraspinal tumors, or arteriovenous malformation, congenital anomalies, and any other causes were excluded from the study. Patients with a follow-up of duration ≤ 6 months were excluded from the analysis.

Data collection

The data were collected from the medical records section and picture archival communication system of the institute. Clinical data reviewed included demographic parameters, duration of the disease, type of pathology, clinical findings, computed tomography (CT), and magnetic resonance imaging (MRI) findings, diagnosis, preoperative and postoperative Ashworth scoring of spasticity, preoperative and postoperative Nurick Grade, preoperative and postoperative American Spine Injury Association (ASIA) scores and modified Japanese Orthopedic Association (mJOA) grading of the severity of the disease. The bladder/sphincter dysfunction was assessed from history and bedside examination. A formal urodynamic examination was not done. Associated comorbidities and preoperative American Society of Anesthesiologist (ASA) grade were also noted. The radiological assessment of CT and MRI variables of the cervical spine was done to determine the number of levels involved with the highest level, the hyperintense signal on the T2 sagittal sequence, and diameter of the spinal canal. The sagittal alignment was also determined. The instability was determined using flexion/extension lateral radiographs. The intraoperative complications such as a dural tear, hypotension, etc., and postoperative neurological deterioration were noted. On follow-up, time since surgery, Nurick grade and mJOA score of myelopathy and sphincter status were collected. The patients were divided into two groups: one that improved by at least one Nurick grade, and other that did not improve, worsened, or died.

Outcome assessment

The following parameters were assessed:

- Preoperative, postoperative, and follow-up Nurick grade of myelopathy
- · Preoperative and postoperative ASIA score
- Preoperative and follow-up mJOA score
- Preoperative and postoperative Ashworth grading of spasticity

- Radiological findings of both computed tomography and magnetic resonance imaging and the postoperative outcome
- Number of levels and the highest level involved and the postoperative outcome
- Comorbidities and the postoperative outcome
- Intraoperative complications and the postoperative outcome
- Postoperative deterioration.

Statistical analysis

The statistical analysis of collected data was done under expert guidance using SPSS (IBM SPSS Statistics for Windows, Version 20.0, IBM Corp., Armonk, NY, USA). The continuous variables were expressed as mean \pm standard deviation, ordinal variables as median and 1st interquartile (IQR), and categorical variables as percentages. The variables between the patients who improved, and the patients who did not improve were compared, and the significant difference was determined using appropriate test (*t*-test for continuous variables, Wilcoxon test for ordinal variables, and Chi-square test for proportions). The individual patient variables were compared using univariate and multivariate analyses for each group.

RESULTS

A total of 134 cases underwent decompressive laminectomy for CCM in a single neurosurgical unit between the period from January 2010 to December 2015. Of these, 69 (51.5%) patients were of poor grade CCM. Only 57 patients out of 69 patients (82.6%) had a follow-up of more than 6 months which met our inclusion criteria and were included in the study.

Demographics and clinical data

The mean age was 54.9 ± 11.8 years (range 26–75), with a male-to-female ratio was 5.3:1. The most common pathology was ossified posterior longitudinal ligament (OPLL) in 30 (52.6%) followed by cervical spondylotic myelopathy (CSM) in 20 (35%). Other pathologies were prolapsed intervertebral disc in 5 (8.8%) and mixed OPLL and spondylosis in two (3.5%). Seven (12.3%) patients presented when the symptoms developed following trivial trauma. The mean duration of symptoms was 10.8 months. There were 29 (50.9%) patients with Nurick Grade 4 and 28 (49.1%) with Nurick Grade 5. Twenty-five (43.8%) patients other medical conditions such as hypertension, diabetes mellitus, chronic smoking, alcoholism, blindness due to an unrelated cause, hepatitis B virus carrier, abdominal tuberculosis, previous history of ischemic stroke, and traumatic subarachnoid hemorrhage [Table 1].

Table 1: Demographic detail					
	Range (values in mean±SD),				
	n (%)				
Age	26–75 years (54.9)				
Sex					
Male	48				
female	9				
Etiology					
OPLL	30 (52.6)				
CSM	20 (35)				
PIVD	5 (8.8)				
Mixed OPLL and CSM	2 (3.5)				
Comorbidities	25 (43.8)				
Duration (months)	10.8				
Preoperative Nurick grade	4.5±0.5				
Preoperative ASIA score	65.91±21				
Preoperative mJOA score	8.4±2.9				
ASA grade	1.70				
Preoperative ashworth score	2.8				
Spinal diameter (CT)	0.6±0.2				
Spinal diameter (MRI)	0.5±0.2				

SD: Standard deviation, OPLL: Ossified posterior longitudinal ligament, CSM: Cervical spondylotic myelopathy,

PIVD: Prolapsed intervertebral disc, ASIA: American Spinal Injury Association, MJOA: Modified Japanese Orthopedic Association, ASA: American Society of Anesthesiologists, CT: Computed tomography, MRI: Magnetic resonance imaging

Imaging

The complete imaging data of four patients were not available. All patients had T2 hyperintense signal changes on MRI. Most of the patients (56.6%) showed two level hyperintense signal changes on MRI. The C3 level was the most common highest level of T2 hyperintense cord signal change. All patients had either maintained cervical lordosis or straightening of cervical spine. None of the patients had cervical kyphosis. There was no cervical spine instability in any case. Imaging studies were available for 50% of the patients at follow-up. There was neither change in curvature nor stability as compared to preoperative.

Surgical details and complications

The patients underwent three to seven levels of laminectomy (median of 5) with the highest level at C1 and lowest level T1. However, the highest level of laminectomy was C3 in 52.6% and C2 in 40.3%. No spinal instrumentation was used. Laminoplasty was not done for any patient.

Complications

Five (8.7%) patients had intraoperative or immediate postoperative complications, which were a dural tear in two; and hypotension, bradycardia, and laryngospasm in one each. The complications were managed competently, and none of the patients had any adverse outcome due to these complications. Seventeen (29.8%) out of 57 patients had immediate postoperative neurological deterioration defined as new onset weakness of limbs or progression of weakness or new onset urinary retention. Nine out of the 17 patients with neurological deterioration improved in Nurick grade on follow-up. One patient improved by three grades; two patients improved by 2 grades and rest improved by 1 grade.

Mortality

The overall mortality at follow-up was 5/27 (8.8%), 1/29 (3.4%) in Nurick Grade 4, and 4/28 (14.3%) in Nurick Grade 5. One patient who had immediate postoperative deterioration died on postoperative day 2. This patient deteriorated from a preoperative Nurick grades 4-5. Postoperative MRI showed increased T2 hyperintense cord signal changes as compared to preoperative scan suggestive of intraoperative injury. Two patients died about 20 days following surgery. Two patients died more than 1 month after surgery. The exact cause could not be ascertained as the patients had been discharged from the hospital at request. These patients had not improved following surgery and remained bed bound and most probably died due to comorbidities associated with being bed bound such as hypostatic pulmonary infection or pulmonary embolism. All these patients had a higher grade of ASA before surgery with significant comorbidities. Four patients had C2 as the highest level of laminectomy, and each of them underwent at least four levels of laminectomy. All patients with delayed mortality had Nurick grade 5. These five patients who died were included under those not improved or further deteriorated.

Functional outcome

The mean follow-up duration was 19.5 ± 15.4 months (6-66 months). The outcome at follow-up of 57 patients was an improvement by at least one Nurick grade in 40 (70.2%), no improvement in 10 (17.5%), worsening in Nurick grade in two (3.5%), and death (including postoperative mortality) in 5 (8.8%). Out of a total of 29 patients with preoperative Nurick Grades 4, 5 (17.25%) patients improved by two grades, 14 (48.3%) improved by one grade, 7 (24.1%) remained the same, and 3 (10.3%) deteriorated to Grade 5. One of the three patients who deteriorated, expired in the postoperative period. Out of a total of 28 Nurick Grade 5 patients, one (3.6%) patient improved by three grades, 8 (28.6%) improved by two grades, 12 (42.6%) improved by one grade, and 7 (25%) did not improve [Figure 1]. Among the seven patients who did not improve four patients died within 6 months of surgery. Overall, the preoperative and follow-up mean Nurick Grade was 4.5 ± 0.5 and 3.6 ± 0.9 . The mean preoperative and follow-up mJOA score were 8.4 ± 2.8 and 11.8 ± 0.3 . The differences between preoperative and postoperative Nurick grade, [Figure 2] and preoperative and postoperative mJOA scores were significant (P < 0.001) [Figure 3].

Urinary bladder/sphincter function

Twenty-nine patients had preoperative neurogenic urinary dysfunction, among them, 12 were on an indwelling urinary catheter. At follow-up, 23 patients (79.3%) improved to normal bladder/sphincter function, and only six patients were on the urinary catheter. The improvement in urinary dysfunction was significant (P < 0.001). However, new onset neurogenic urinary dysfunction after surgery was observed in two out of 28 (7.1%) patients who had normal bladder/ sphincter function.

Comparison of patients who improved and who did not improve

The variables which were included in our study were compared between two groups of patients: improved and did not improve or deteriorated to find the variable which had the strength to preoperatively determine the outcome. The univariate analysis showed that none of the preoperative variables had a significant effect on the outcome of the patients following surgery. Only ASA (P = 0.1), the number of levels laminectomy (P = 0.06), postoperative deterioration (P = 0.055) even though not statistically significant, had some influence on the follow-up status of the patient [Table 2].

Multivariate analysis was done for the above mentioned four variables even though none of the variables were statistically significant. The result showed that even though individual variable had no significant effect on the outcome, when all of these were considered together using logistic regression analysis, more number of levels of laminectomy (P = 0.022), postoperative deterioration (P = 0.018) and higher ASA grade (P = 0.02) were found to significantly influence the outcome. Data fitted the model well as per Hosmer– Lemeshow test ($\chi^2 = 5.856$, P = 0.557), and correctly classified 77.2% of patients who did not improve or worsened after surgery [Table 3].

DISCUSSION

24

The functional surgical outcome data of cervical myelopathy with Nurick Grades 4 and 5 is sparse in literature. Two decompressive surgical approaches are performed for Nurick Grades 4 and 5 patients either anterior^[4,5] (corpectomy with or without instrumentation) or posterior approach (laminectomy^[6] or laminoplasty^[7] with or without instrumentation). Hence, there is a mixed

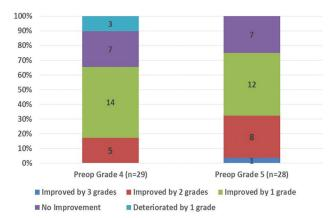

Figure 1: Improvement in Nurick grade

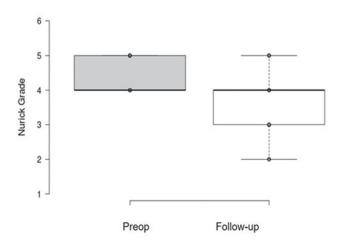

Figure 2: Preoperative and follow-up Nurick grade

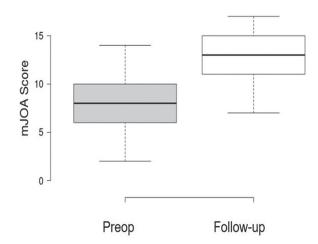

Figure 3: Preoperative and follow-up modified Japanese Orthopedic Association score

data available about the outcome after surgery.^[8] Each decompressive approach has its own advantages and disadvantages.^[9,10] In the anterior approach group, the disadvantages are longer surgical time, more blood loss, and 26% incidence of pseudoarthrosis. Radiographic

Table 2: Predictive factors for functional outcome							
Parameters	Nurick grade improved at	Nurick grade not improved or	Р				
	follow-up (<i>n</i> =40), <i>n</i> (%)	worsened at follow-up (<i>n</i> =17), <i>n</i> (%)					
Age (years, mean±SD)	54.4±12.6	56.1±10	0.611				
Sex (male: female)	32:8=4:1	16:01	0.181				
Diagnosis							
OPLL	19 (61.3)	12 (38.7)	0.109				
CSM (including PIVD)	21 (80.7)	5 (19.2)					
Nurickgrade							
4	19 (65.5)	10 (34.5)	0.434				
5	21 (75)	7 (25)					
Duration (months)	≤12=32>12=8	≤12=14>12=3	1				
Preoperative ASIA total, median, and IQR	70 (51–78)	70 (61–81)	0.662				
Preoperative mJOA total, median, and IQR	8 (7–10)	9 (6–10)	0.958				
Preoperative Ashworth, median, and IQR	3 (2–3)	3 (2–3)	0.402				
Minimum diameter CT (cm), mean±SD	0.6±0.2	0.6±0.2	0.286				
Minimum diameter MRI (cm), mean±SD	0.5±0.2	0.4±0.1	0.351				
Number of segments with T2 signal, median, and IQR	2.00 (2.00-3.00)	2.00 (2.00-3.00)	0.914				
Comorbidities present	15 (60)	10 (40)	0.137				
ASA, median, IQR	2 (1–2)	2 (1–2)	0.1				
Number of levels, median, IQR	5 (4–5)	6.00 (4–6)	0.06				
Highest level							
C1+C2	14 (56)	11 (44)	0.0746				
C3	24 (80)	6 (20)	0.0701				
Postoperative deterioration	9 (52.9)	8 (47.1)	0.0637				
Follow-up months, mean±SD	18.8±15.2	15.2±16.6	0.433				

SD: Standard deviation, OPLL: Ossified posterior longitudinal ligament, CSM: Cervical Spondylotic Myelopathy, PIVD: Prolapsed intervertebral disc, ASIA: American Spinal Injury Association, mJOA: Modified Japanese Orthopaedic Association, ASA: American Society of Anesthesiologists, CT: Computed tomography, MRI: Magnetic resonance imaging, IQR: Interquartile

Table 3: Multivariate analysis of predictive factors for functional outcome						
SE	Wald	Exp(B)	Р			
0.336	5.254	0.462	0.022			
0.735	5.611	5.697	0.018			
0.573	5.456	0.263	0.020			
	outcor SE 0.336 0.735	SE Wald 0.336 5.254	SE Wald Exp (B) 0.336 5.254 0.462 0.735 5.611 5.697			

SE: Standard error, ASA: American Society of Anesthesiologists

degeneration of adjacent motion segments occurred with a greater frequency after corpectomy (38%) than after posterior procedures. We performed the simplest approach (decompressive laminectomy without instrument) among all the approaches in view of patients with older age group, medical comorbidity, and poor preoperative functional grade. Our aim was to do a short surgery and minimize anesthesia time and improve functional outcome after the surgery. We usually do not perform instrumentation for decompressive laminectomy in the absence of instability. This study is one of the large cohorts of selective Nurick Grades 4 and 5 patients who underwent only posterior decompressive approach (laminectomy without instrumentation). Irrespective of approach the outcome of surgery for poor grade myelopathy is generally perceived as not good. However, the improvement after surgery is reported in 50%-100%

cases [Table 4].^[3-5,11-15] In our series, an improvement by at least one Nurick grade was seen in 70.2%, non-improvement in 17.5%, worsening in 3.5%, and death (including postoperative and delayed mortality) in 8.8%. Besides mobility, there was an improvement in bladder/sphincter function in 79.3% of cases. A number of preoperative predictive factors associated with the functional outcome, and morbidity and mortality after surgery for poor grade CCM have been reported and are discussed below.

Age

Emery *et al.*^[16] and Hukuda *et al.*^[2] had found age more than 50 years was associated with poor outcome after surgery. However, a study by Rajshekhar, *et al.*^[3] reported no association with age. Our study also reflects the similar finding.

Etiology of cervical compressive myelopathy

The most common cause of CCM in our group was OPLL (52.6%) which is in contradiction to another study on poor grade CCM published from the same geographical area.^[3] There are contradictory reports about the cause of myelopathy and outcome. Ebersold *et al.*^[11] reported better outcome with OPLL and Rajshekhar *et al.*^[3] found with CSM. Our study did not

Study	Year	Nurick grade		Improved (%)	Follow-up duration
		4	5		
Macdonald, et al. ^[13]	1997	8	8	50	31 months
Fessler, et al. ^[14]	1998	8	0	NA	2-17 years
Emery, et al. ^[16]	1998	17	8	50	31 months
Banerji, et al. ^[5]	1997	8	9	53	25 months
Ebersold, et al.[11]	1995	2	0	100	7.6 years
Saunders, et al. ^[15]	1991	8	4	50	27.5 months
Bernard and Whitecloud ^[4]	1979	4	0	50	32 months
Rajshekhar and Kumar ^[3]	2005	54	17	76	36.3 months
Scardino, et al. ^[12]	2010	0	9	66.6	53.4 months
Current study	2018	29	28	70.17	19.5 months

NA: Not available

find any correlation of outcome with the etiology of CSM or OPLL.

Duration of symptoms

Rajshekhar *et al.* mentioned that the duration of myelopathy is associated with worse outcome after surgery.^[3] Yamazaki *et al.*^[17] concluded that symptom duration was prognostically significant in elderly and the transverse area of the spinal cord at the level of maximal compression was predictive of outcome in all age groups. However, no correlation of age was found in the present study.

Preoperative impairment and functional status

In our study, the number of patients with Nurick Grades 4 and 5 was almost equal. We also used the ASIA score and mJOA to determine the severity of myelopathy. ASIA score is commonly used for nonprogressive conditions such as vascular pathologies and trauma.^[18] This score has not been previously applied in degenerative conditions. We used ASIA score to determine neurological deterioration after surgery. In study by Rajshekhar et al. one of the favorable variables for improvement was preoperative Nurick Grade 5. However, patients with a preoperative Nurick Grade of 4 were more likely to experience a cure in their study.^[3] None of the three scoring/grading system had strong correlation with functional outcome in our study. Although preoperative mJOA correlated significantly (P = 0.03)with postoperative Nurick grade, the correlation was weak (rho = -0.293) in our study. Although preoperative neurological status was not a significant factor in determining outcome, preoperative medical comorbidity and higher anesthesia risk as determined by ASA grade had a bearing on outcome in our study.

Magnetic resonance imaging finding

26 🕽

Studies quoted that the number of levels of hyperintense signals on T2W MRI had no influence on the outcome.^[13,19] However, the presence of T2 hyperintense

cord signal changes shows significant cord involvement and prognosticates poor neurologic recovery as compared to patients without cord signal changes.^[20] Mastronardi, *et al.*^[21] and Chiles, *et al.*^[22] found a positive association between spinal cord changes and final outcome. Our study did not show a correlation between MRI signal changes and final outcome. However, the number of levels of compression and laminectomy had a significant bearing on outcome in our study.

Perioperative complication, deterioration, and mortality Various authors quoted different incidences of delayed deterioration after surgery and the incidence range from 5% to 30.8%.^[3-5,11-15] In our cohort, 29.8% of the patients had immediate deterioration (motor power and bladder function) after decompression. However, 52.9% patients improved at follow-up. Our study had perioperative complication rate of 8.7%. Five patients (8.8%) expired after surgery. All these patients had a higher grade of ASA before surgery with significant comorbidities. The details of complications, deterioration, and mortality are not reported in literature. Postoperative neurological deterioration had a significant impact on functional outcome in our study.

The limitation of our study was similar as with any other retrospective study. In addition, we cannot avoid the selection bias as we performed the only the posterior approach to assess the functional outcome of Nurick Grades 4 and 5 patients. We have not analyzed the imaging results of laminectomy as the radiological changes after laminectomy take place years after surgery. The follow-up period was relatively short in our series; hence, it would not be appropriate to comments on radiological changes after laminectomy.

CONCLUSION

All Nurick Grades 4 and 5 CCM patients should be operated early with simple posterior decompression

laminectomy to achieve the ultimate benefit of decompression. These patients should be counseled that about one-third of the patients may not improve after surgery and may even worsen. At present, it is possible to predict with only fair degree of accuracy which patient may improve after surgery. Patients with a higher risk for anesthesia, who require long segment laminectomy, and who worsen immediately after surgery are less likely to improve. A larger prospective study with a longer duration of follow-up is necessary for patients with Nurick 4 and 5 cervical myelopathy to establish the prognostic factors related to functional outcome.

Financial support and sponsorship

Nil.

Conflicts of interest

The manuscript has been read and approved by all the authors, that the requirements for authorship as stated earlier in this document have been met, and that each author believes that the manuscript represents honest work.

References

- Kato Y, Iwasaki M, Fuji T, Yonenobu K, Ochi T. Long-term follow-up results of laminectomy for cervical myelopathy caused by ossification of the posterior longitudinal ligament. J Neurosurg 1998;89:217-23.
- Hukuda S, Mochizuki T, Ogata M, Shichikawa K, Shimomura Y. Operations for cervical spondylotic myelopathy. A comparison of the results of anterior and posterior procedures. J Bone Joint Surg Br 1985;67:609-15.
- Rajshekhar V, Kumar GS. Functional outcome after central corpectomy in poor-grade patients with cervical spondylotic myelopathy or ossified posterior longitudinal ligament. Neurosurgery 2005;56:1279-84.
- Bernard TN Jr., Whitecloud TS 3rd. Cervical spondylotic myelopathy and myeloradiculopathy. Anterior decompression and stabilization with autogenous fibula strut graft. Clin Orthop Relat Res 1987;221:149-60.
- Banerji D, Acharya R, Behari S, Chhabra DK, Jain VK. Corpectomy for multi-level cervical spondylosis and ossification of the posterior longitudinal ligament. Neurosurg Rev 1997;20:25-31.
- Benzel EC, Lancon J, Kesterson L, Hadden T. Cervical laminectomy and dentate ligament section for cervical spondylotic myelopathy. J Spinal Disord 1991;4:286-95.
- Heller JG, Edwards CC 2nd, Murakami H, Rodts GE. Laminoplasty versus laminectomy and fusion for multilevel cervical myelopathy: An independent matched cohort analysis. Spine (Phila Pa 1976) 2001;26:1330-6.
- 8. Fehlings MG, Wilson JR, Kopjar B, Yoon ST, Arnold PM,

Massicotte EM, *et al.* Efficacy and safety of surgical decompression in patients with cervical spondylotic myelopathy: Results of the AOSpine north america prospective multi-center study. J Bone Joint Surg Am 2013;95:1651-8.

- 9. Mikawa Y, Shikata J, Yamamuro T. Spinal deformity and instability after multilevel cervical laminectomy. Spine (Phila Pa 1976) 1987;12:6-11.
- Deutsch H, Haid RW, Rodts GE, Mummaneni PV. Postlaminectomy cervical deformity. Neurosurg Focus 2003;15:E5.
- 11. Ebersold MJ, Pare MC, Quast LM. Surgical treatment for cervical spondylitic myelopathy. J Neurosurg 1995;82:745-51.
- Scardino FB, Rocha LP, Barcelos AC, Rotta JM, Botelho RV. Is there a benefit to operating on patients (bedridden or in wheelchairs) with advanced stage cervical spondylotic myelopathy? Eur Spine J 2010;19:699-705.
- Macdonald RL, Fehlings MG, Tator CH, Lozano A, Fleming JR, Gentili F, *et al.* Multilevel anterior cervical corpectomy and fibular allograft fusion for cervical myelopathy. J Neurosurg 1997;86:990-7.
- Fessler RG, Steck JC, Giovanini MA. Anterior cervical corpectomy for cervical spondylotic myelopathy. Neurosurgery 1998;43:257-65.
- Saunders RL, Bernini PM, Shirreffs TG Jr., Reeves AG. Central corpectomy for cervical spondylotic myelopathy: A consecutive series with long-term follow-up evaluation. J Neurosurg 1991;74:163-70.
- Emery SE, Bohlman HH, Bolesta MJ, Jones PK. Anterior cervical decompression and arthrodesis for the treatment of cervical spondylotic myelopathy. Two to seventeen-year follow-up. J Bone Joint Surg Am 1998;80:941-51.
- Yamazaki T, Yanaka K, Sato H, Uemura K, Tsukada A, Nose T, *et al.* Cervical spondylotic myelopathy: Surgical results and factors affecting outcome with special reference to age differences. Neurosurgery 2003;52:122-6.
- Castilhos RM, Blank D, Netto CB, Souza CF, Fernandes LN, Schwartz IV, *et al.* Severity score system for progressive myelopathy: Development and validation of a new clinical scale. Braz J Med Biol Res 2012;45:565-72.
- Alafifi T, Kern R, Fehlings M. Clinical and MRI predictors of outcome after surgical intervention for cervical spondylotic myelopathy. J Neuroimaging 2007;17:315-22.
- Zhang P, Shen Y, Zhang YZ, Ding WY, Wang LF. Significance of increased signal intensity on MRI in prognosis after surgical intervention for cervical spondylotic myelopathy. J Clin Neurosci 2011;18:1080-3.
- Mastronardi L, Elsawaf A, Roperto R, Bozzao A, Caroli M, Ferrante M, *et al.* Prognostic relevance of the postoperative evolution of intramedullary spinal cord changes in signal intensity on magnetic resonance imaging after anterior decompression for cervical spondylotic myelopathy. J Neurosurg Spine 2007;7:615-22.
- 22. Chiles BW 3rd, Leonard MA, Choudhri HF, Cooper PR. Cervical spondylotic myelopathy: Patterns of neurological deficit and recovery after anterior cervical decompression. Neurosurgery 1999;44:762-9.