

Journal of Neurosciences in Rural Practice



Letter to Editor Artery of Percheron infarct - classical imaging findings in two cases

Prasad Krishnan¹, Sayan Das²

ScientificScholar®

¹Department of Neurosurgery, National Neurosciences Centre, ²Department of Radiology, Peerless Hospital and B K Roy Research Centre, Kolkata, West Bengal, India.

Dear Editor,

Artery of Percheron (AP) infarction is an infrequent type of ischemic stroke involving bilateral paramedian thalami.^[1,2] It is responsible for 4–18% of all thalamic infarctions^[1] and 0.1–2% of all cerebral strokes^[1,2] and can have a variable clinical presentation as detailed below.

A 66-year-old hypertensive male was referred 30 h following the sudden onset of right-sided weakness, slurring of speech and diplopia, postural imbalance, and ataxia. Initial computed tomography scans done elsewhere were normal. Magnetic resonance imaging (MRI) of the brain revealed hyperintensities in T2 and fluid-attenuated inversion recovery (FLAIR) sequences in bilateral paramedian thalami as well as brightness suggesting diffusion restriction in diffusionweighted images (DWI) and corresponding hypointensities in apparent diffusion coefficient (ADC) sequences suggestive of a recent infarction [Figure 1].

Another 42-year-old male presented 24 h after sudden-onset drowsiness progressing to loss of consciousness and decreased movement of all four limbs. There were no localizing signs. MRI of the brain showed bilateral thalamic hyperintensities in T2 and FLAIR sequences and corresponding diffusion restriction in DWI images [Figure 2].

AP is the name given to the anatomical entity wherein a single vessel arising from one P1 segment feeds bilateral thalami. The thalamoperforating arteries that supply bilateral paramedian thalami arise from the proximal segment (P1 segment) of the posterior cerebral arteries (PCA).^[3] They are classified into 4 types based on their number and on whether they arise unilaterally or bilaterally. In Type 1 (20% cases), several vessels for each thalamus arise from respective individual P1 segments; in Type 2 (33%), a single perforator supplying both thalami arises from one P1 segment while the other has no branch; in Type 3 (40%), single perforators for each thalamus originate from the respective P1 of the same

side; and in Type 4 (7% cases), multiple vessels arise from any one P1 segment supplying each thalamus separately while the other P1 has no branch.

Yet another classification system^[4,5] varies slightly and holds that Type 1 consists of multiple thalamoperforating vessels from both P1 segments (similar to Type 1 described above), Type IIa consists of separate vessels for both thalami arising from a single P1 segment (similar to Type 4 described above), Type IIb consisting of a single thalamoperforator supplying thalami of both sides arising from any P1 segment (similar to Type 2 described above), and Type III multiple vessels arising from an arterial anastomosis connecting the right and left proximal PCAs. Both these classifications have been shown in the schematic diagram [Figure 3].

AP was first described by Percheron in 1973^[6] and while occlusion of this vessel gives rise to nearly symmetric bithalamic infarctions as shown in these cases, occasionally, there is additional infarction of the rostral part of the midbrain^[7] because the superior mesencephalic (rubral) artery that arises from the P1^[7] may be occluded as well. Rarely there may also be involvement of the anterior thalamus particularly if the polar artery of the thalamus (usually a branch of the posterior communicating artery) is absent and the supply is taken over by the AP.

Lazzaro *et al.*^[7] have described 4 patterns of AP infarctions - Type 1 having bilateral paramedian thalamic and midbrain infarction, Type 2 having bilateral paramedian thalami without midbrain infarction, Type 3 consisting of bilateral paramedian, anterior thalamic and midbrain infarctions, and Type 4 bilateral paramedian and anterior thalamic but no midbrain infarction.

Both our cases were Type 2 as there was only bilateral paramedian thalamic involvement with no midbrain or anterior thalamic involvement.

*Corresponding author: Prasad Krishnan, Department of Neurosurgery, National Neurosciences Centre, Kolkata, West Bengal, India. prasad.krishnan@rediffmail.com

Received: 23 March 2023 Accepted: 25 June 2023 EPub Ahead of Print: 11 July 2023 Published: 10 November 2023 DOI: 10.25259/JNRP_164_2023

This is an open-access article distributed under the terms of the Creative Commons Attribution-Non Commercial-Share Alike 4.0 License, which allows others to remix, transform, and build upon the work non-commercially, as long as the author is credited and the new creations are licensed under the identical terms. ©2023 Published by Scientific Scholar on behalf of Journal of Neurosciences in Rural Practice

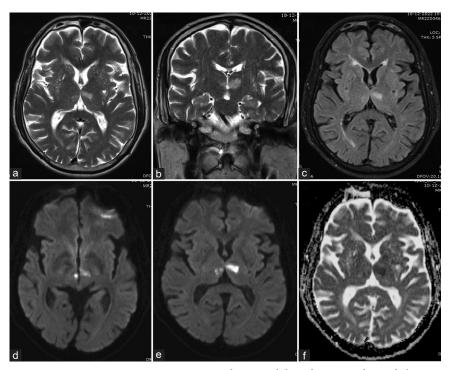

Figure 1: Magnetic resonance imaging showing bilateral paramedian thalamic hyperintensities in (a) T2 axial and (b) coronal (c) images as well as axial fluid-attenuated inversion recovery sequences. (d and e) The lesions show diffusion restriction on diffusion-weighted images sequences and (f) corresponding hypointensities on apparent diffusion coefficient sequences.

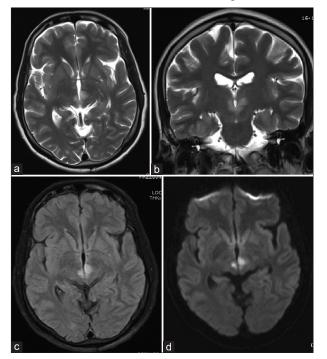

Figure 2: Magnetic resonance imaging showing bilateral paramedian thalamic hyperintensities in (a) T2 axial and (b) coronal images and (c) axial fluid-attenuated i nversion recovery (d) sequences with diffusion restriction on d iffusion-weighted images sequences.

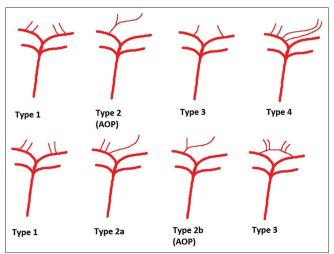

Figure 3: Schematic diagram showing two types of classifications (in two rows) of variations of the thalamoperforating vessels.

Various authors^[1,8,9] have stressed that AP infarctions can have varied clinical presentations though the three main symptoms are upward gaze palsy, memory disturbances, and altered sensorium^[9] and Khanni *et al.*^[8] state that as the classical signs of stroke are absent, these patients are usually diagnosed outside the window for thrombolysis. This happened in both our cases with one presenting with slurred speech, diplopia, and ataxia and the other with coma and quadriparesis. Lamot *et al.*^[9] noted that the AP is usually too small to be visualized by conventional methods and in none of our cases too could we appreciate any vessel occlusion on MR angiography. It was only the classical findings on MRI that led us to this diagnosis.

To conclude, AP infarctions have classical imaging findings (kissing infarctions in bilateral paramedian thalami) on MRI even though they have varied presentations. Knowledge of this will help a physician to clinch the diagnosis even in patients who present with atypical non-localizing symptoms unlike those found in "usual" strokes.

Declaration of patient consent

The authors certify that they have obtained all appropriate patient consent.

Financial support and sponsorship

Nil.

Conflicts of interest

There are no conflicts of interest.

REFERENCES

1. Ramalho C, Almeida M, Gomes F, Silva M, Peixoto J, Rodrigues S. Artery of Percheron occlusion: A diagnostic challenge. Eur J Case Rep Intern Med 2021;8:003020.

- Kichloo A, Jamal SM, Zain EA, Wani F, Vipparala N. Artery of Percheron infarction: A short review. J Investig Med High Impact Case Rep 2019;7:2324709619867355. Doi: 10.1177/2324709619867355.
- 3. Uz A. Variations in the origin of the thalamoperforating arteries. J Clin Neurosci 2007;14:134-7.
- 4. Donohoe C, Nia NK, Carey P, Vemulapalli V. Artery of Percheron infarction: A case report of bilateral thalamic stroke presenting with acute encephalopathy. Case Rep Neurol Med 2022;2022:8385841.
- 5. Musa J, Rahman M, Guy A, Kola E, Guy A, Hyseni F, *et al.* Artery of Percheron infarction: A case report and literature review. Radiol Case Rep 2021;16:1271-5.
- 6. Xie X, Wang X, Yu J, Zhou X, Shi L, Zhou J, *et al.* Case report: Artery of Percheron infarction as a rare complication during atrial fibrillation ablation. Front Cardiovasc Med 2022;9:914123.
- Lazzaro NA, Wright B, Castillo M, Fischbein NJ, Glastonbury CM, Hildenbrand PG, *et al.* Artery of Percheron infarction: Imaging patterns and clinical spectrum. AJNR Am J Neuroradiol 2010;31:1283-9.
- 8. Khanni JL, Casale JA, Koek AY, Del Pozo PH, Espinosa PS. Artery of Percheron infarct: An acute diagnostic challenge with a spectrum of clinical presentations. Cureus 2018;10:e3276.
- Lamot U, Ribaric I, Popovic KS. Artery of Percheron infarction: Review of literature with a case report. Radiol Oncol 2015;49:141-6.

How to cite this article: Krishnan P, Das S. Artery of Percheron infarct - Classical imaging findings in two cases. J Neurosci Rural Pract 2023;14:770-2.